

Semmelweis Egyetem
Konzervatív Fogászati Klinika

Esztétiкус
restaurációk a
fogászatban

Dr. Döbrentey Zsolt

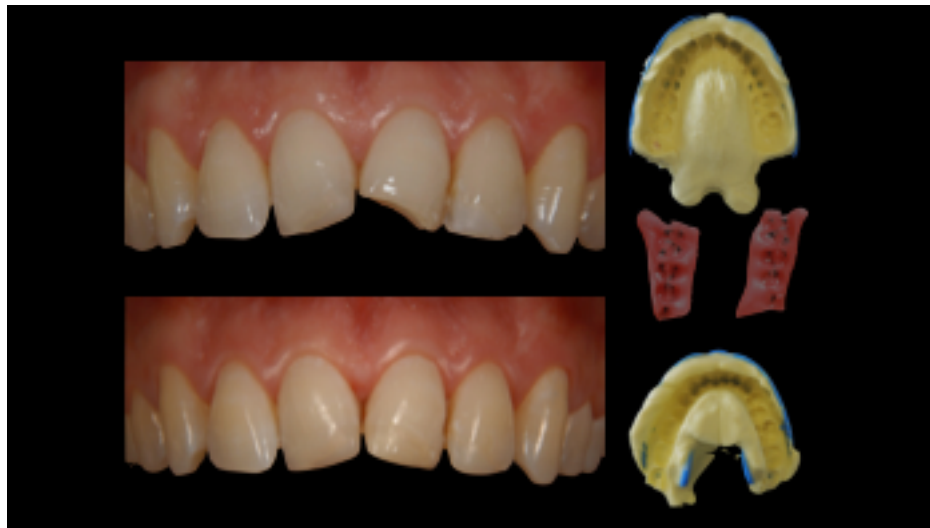

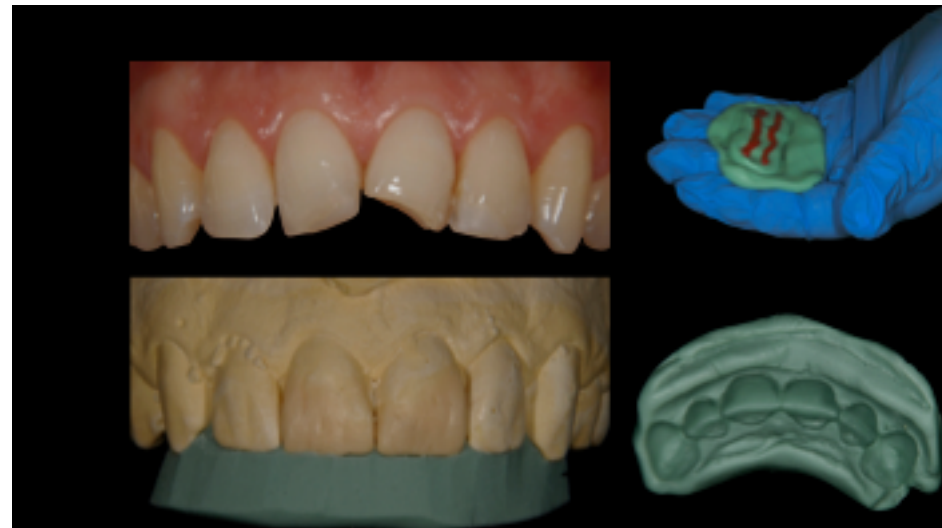

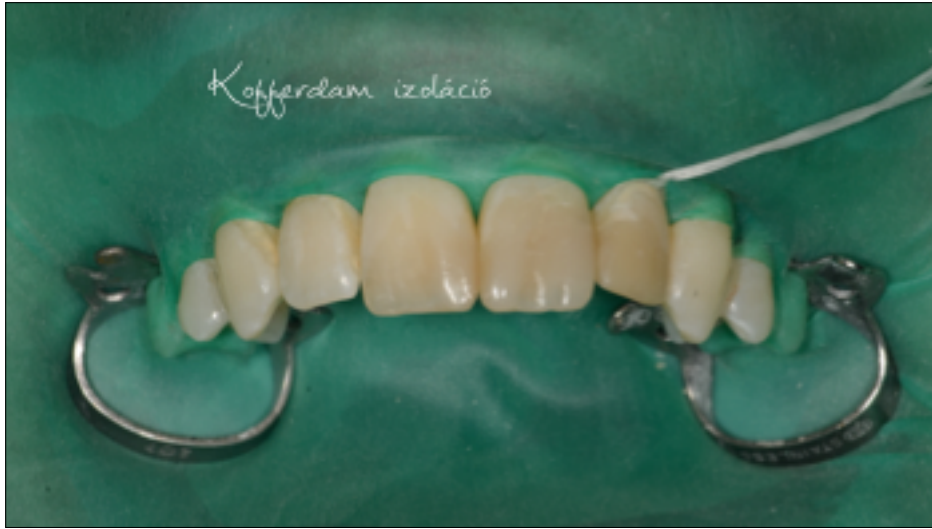

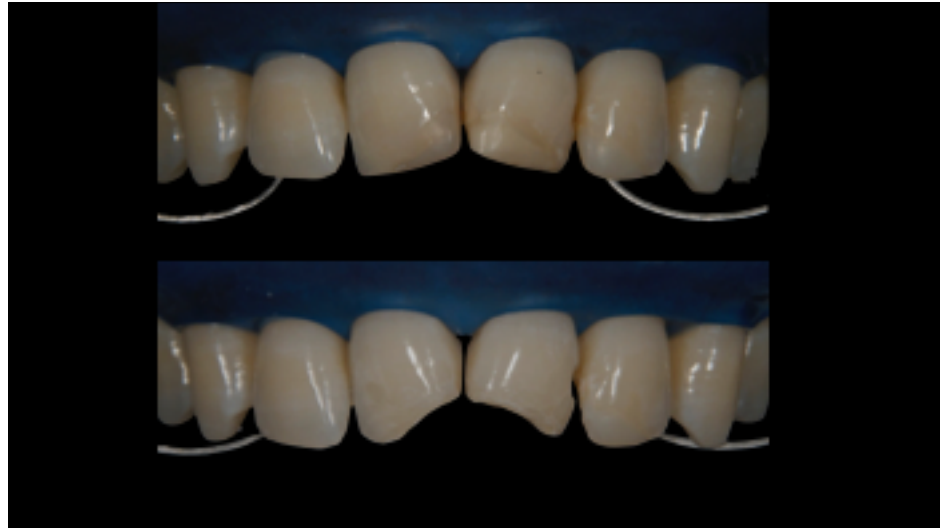

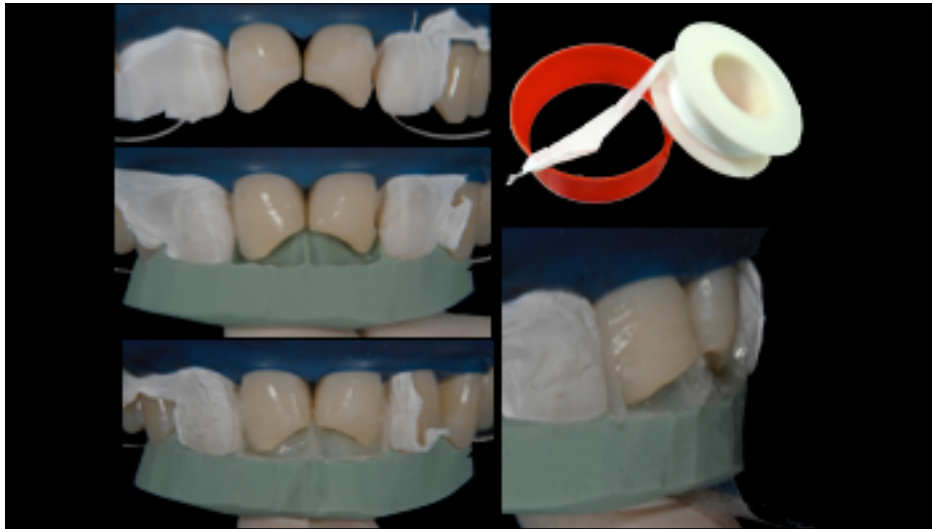

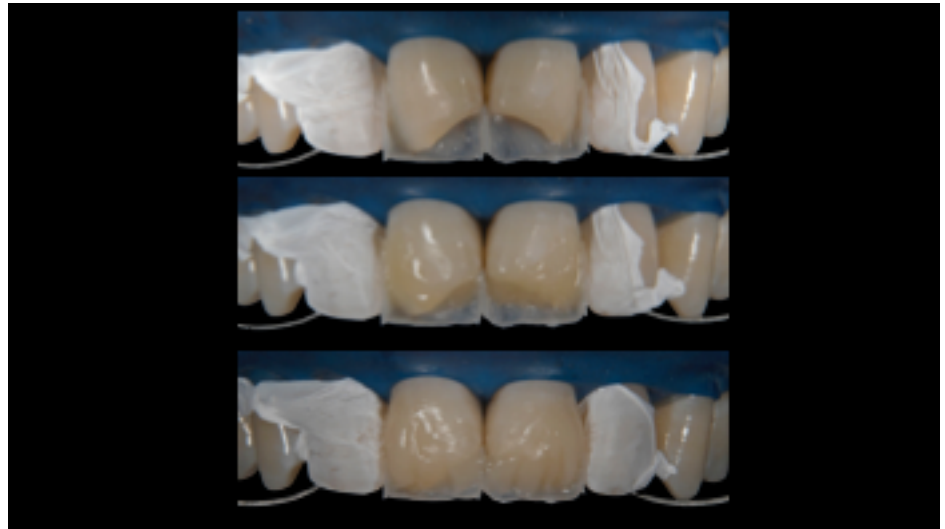

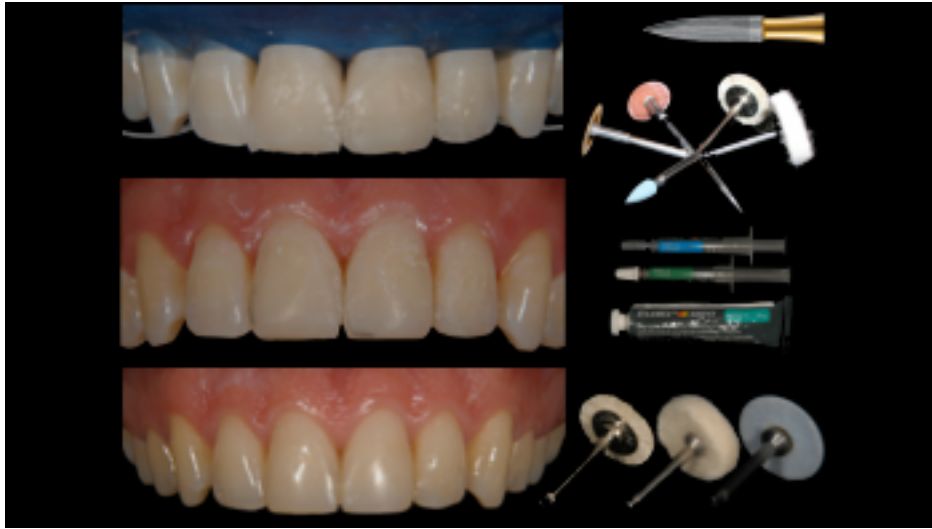

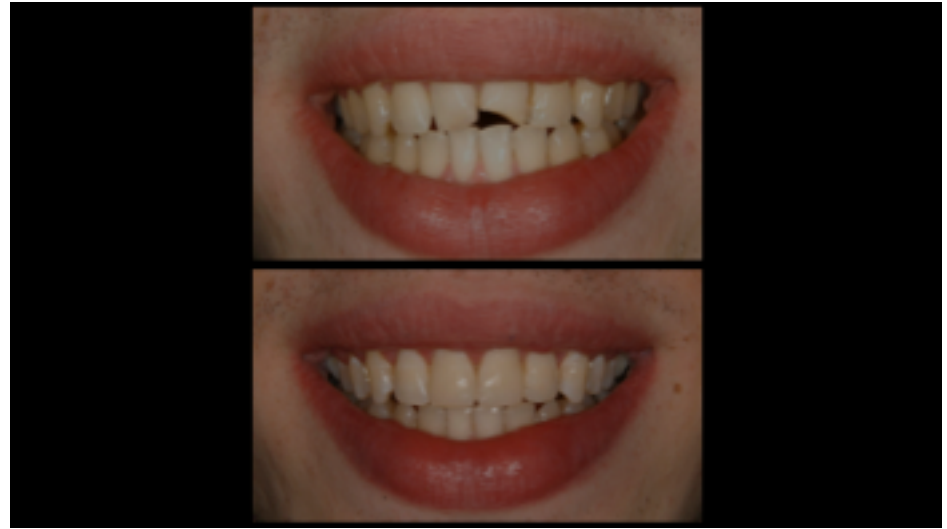

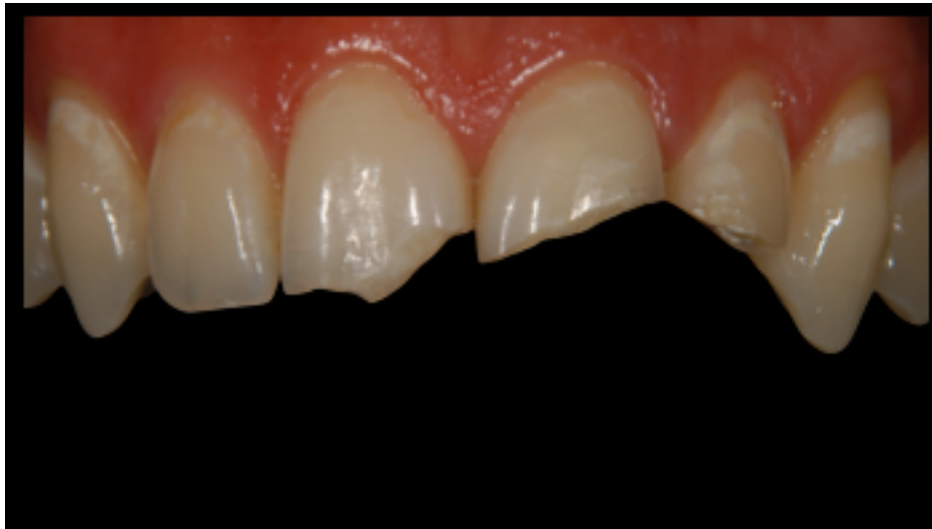

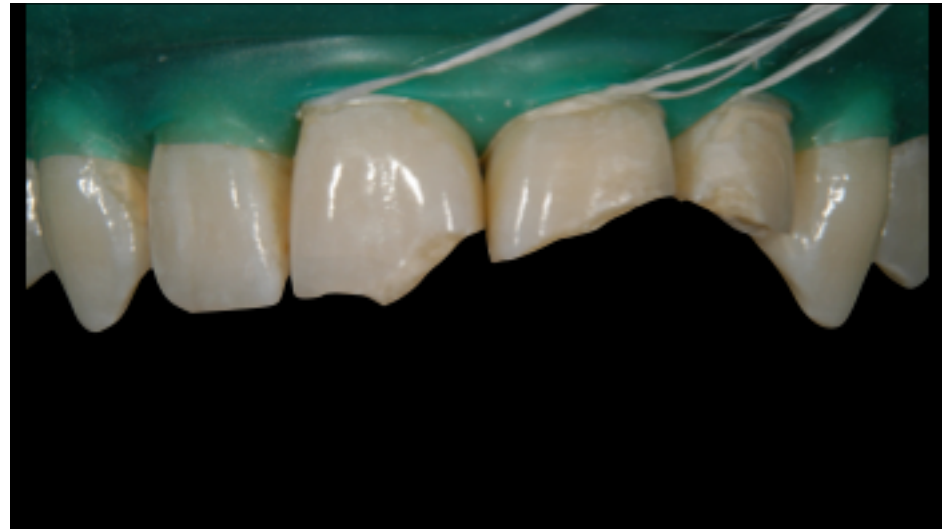

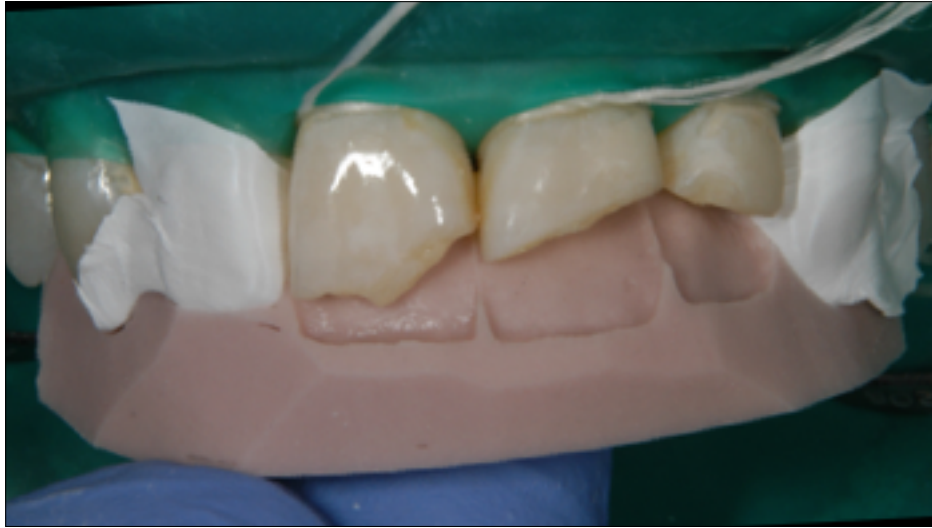

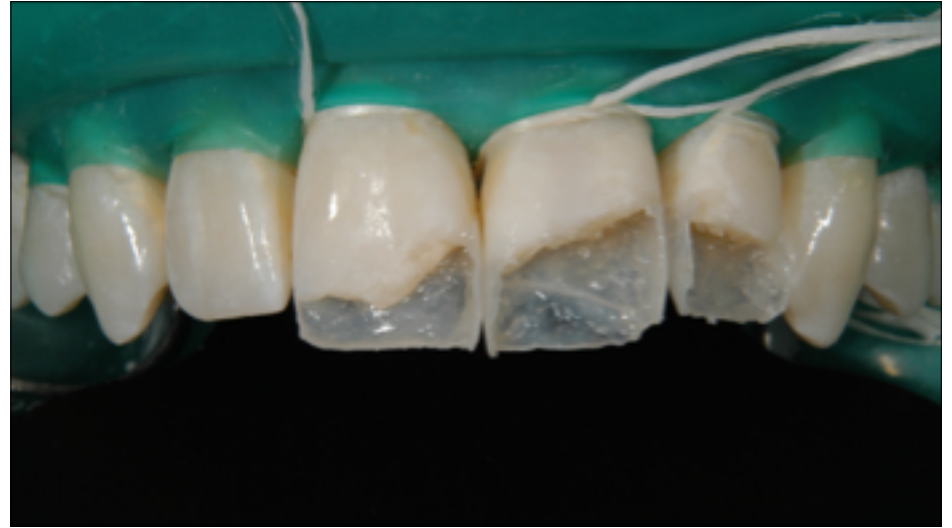

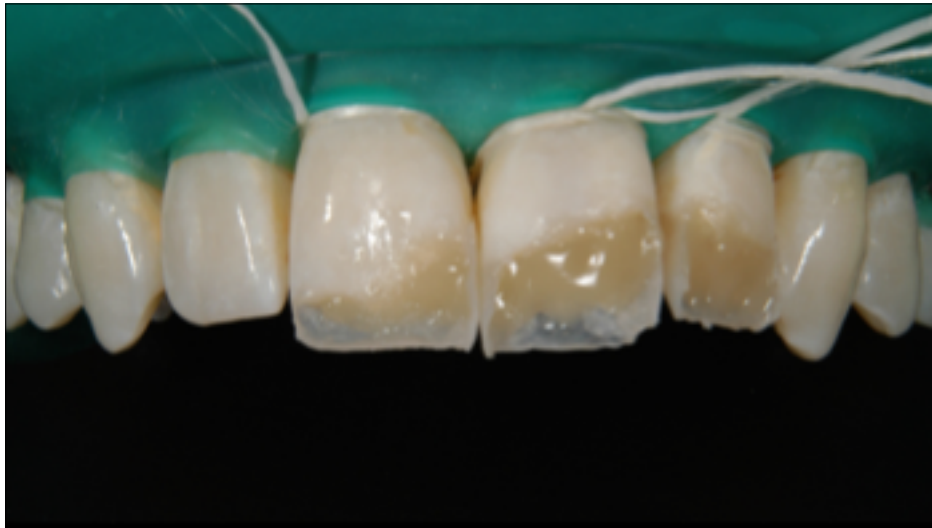

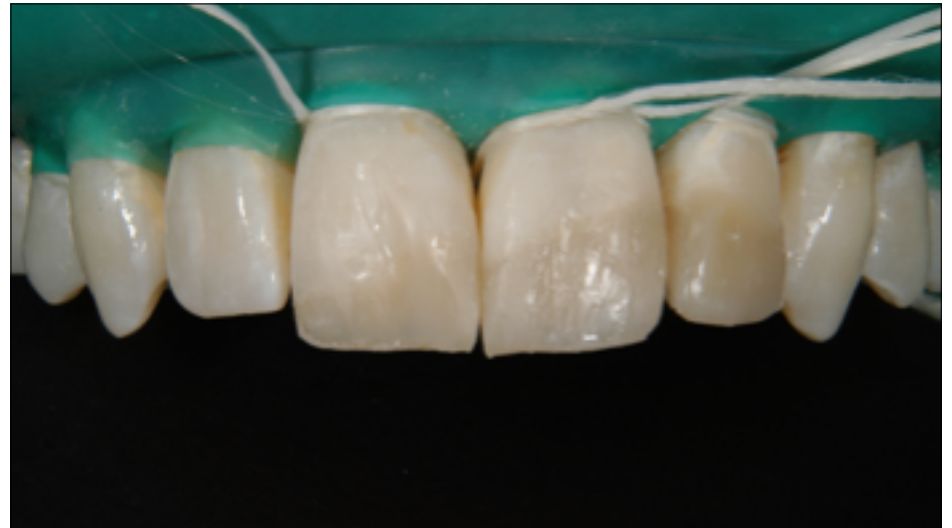

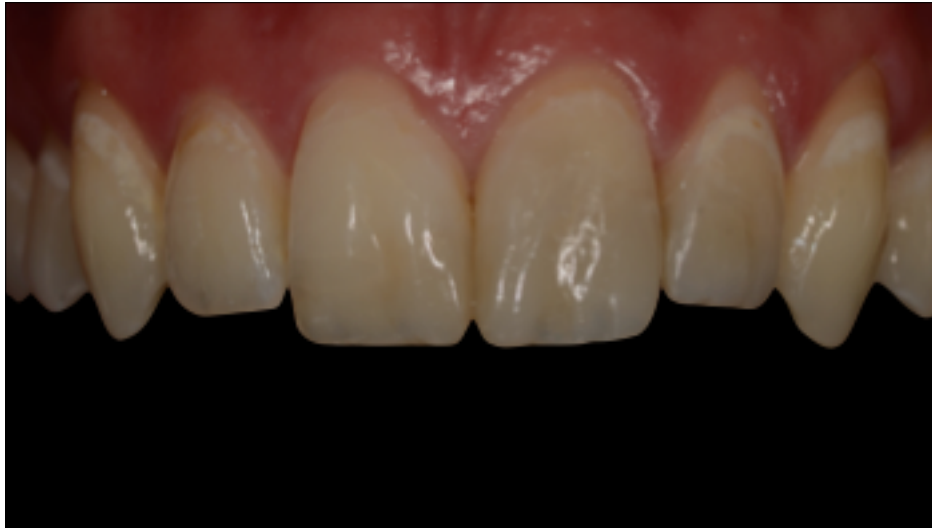

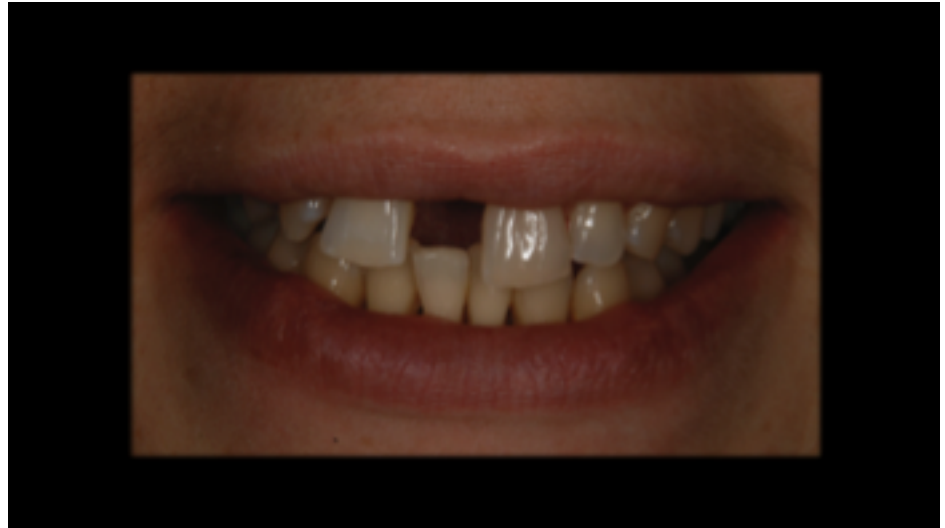

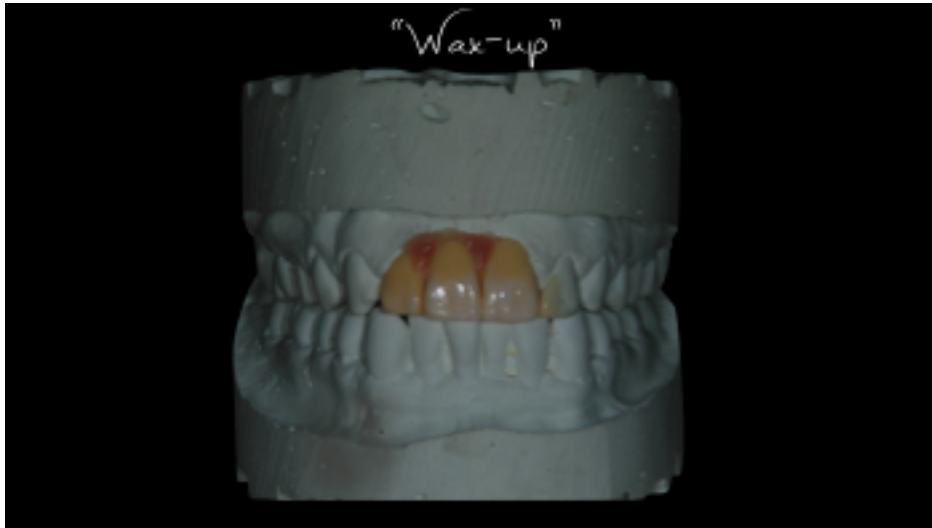

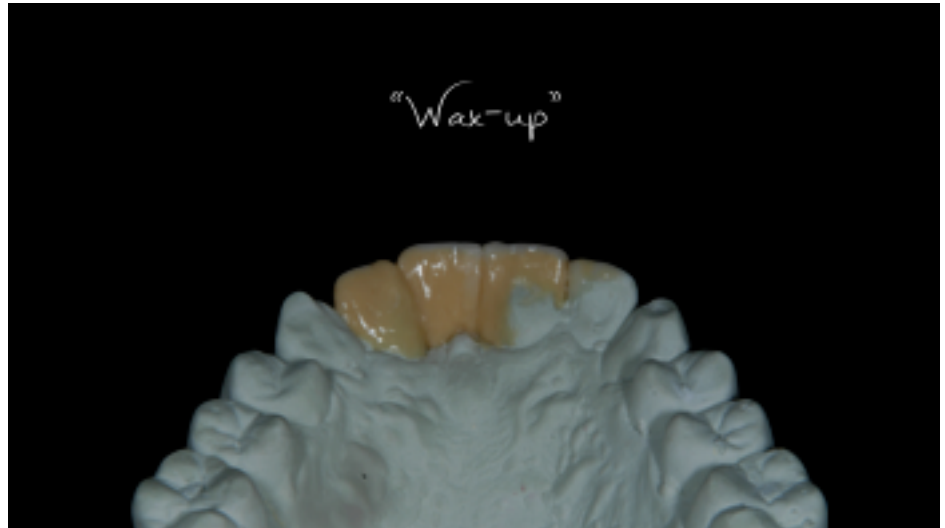

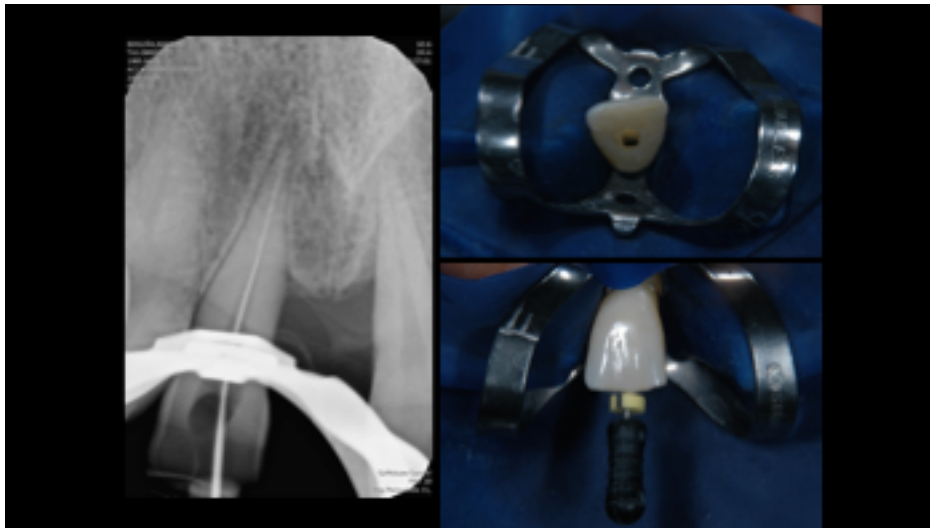

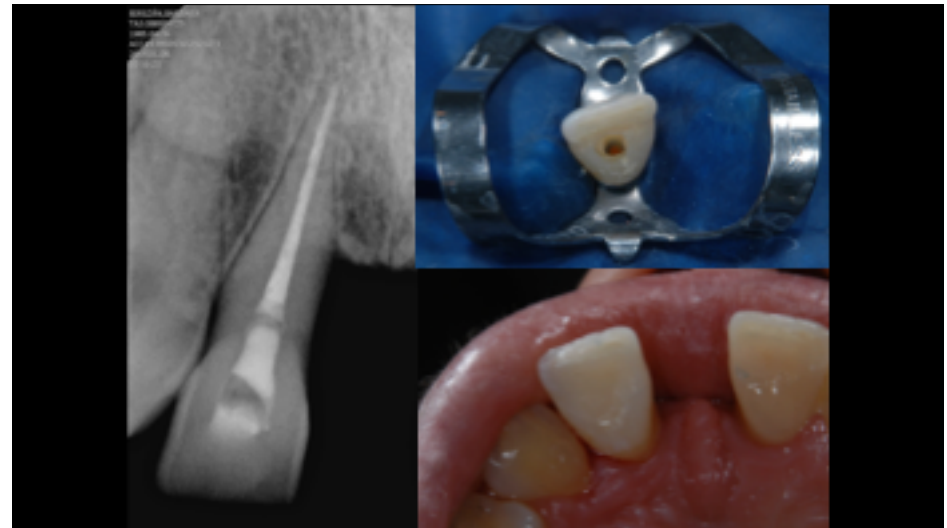

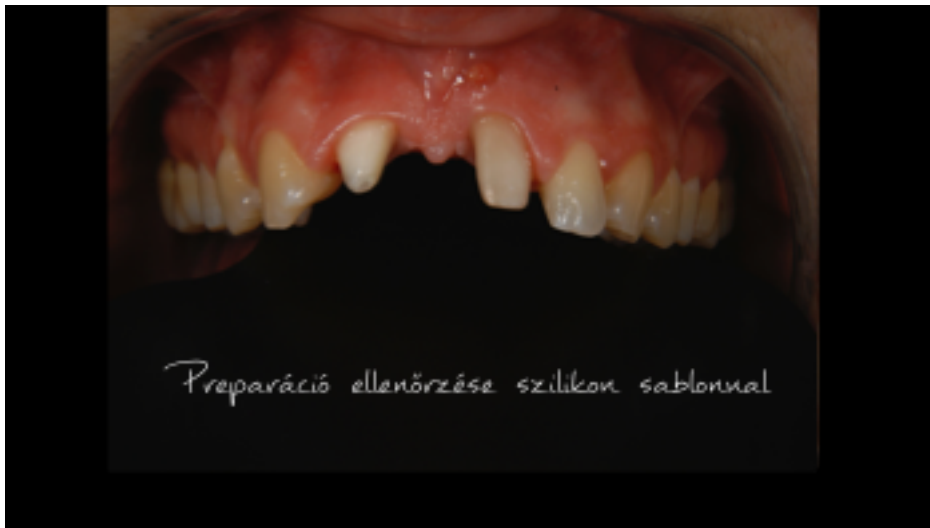

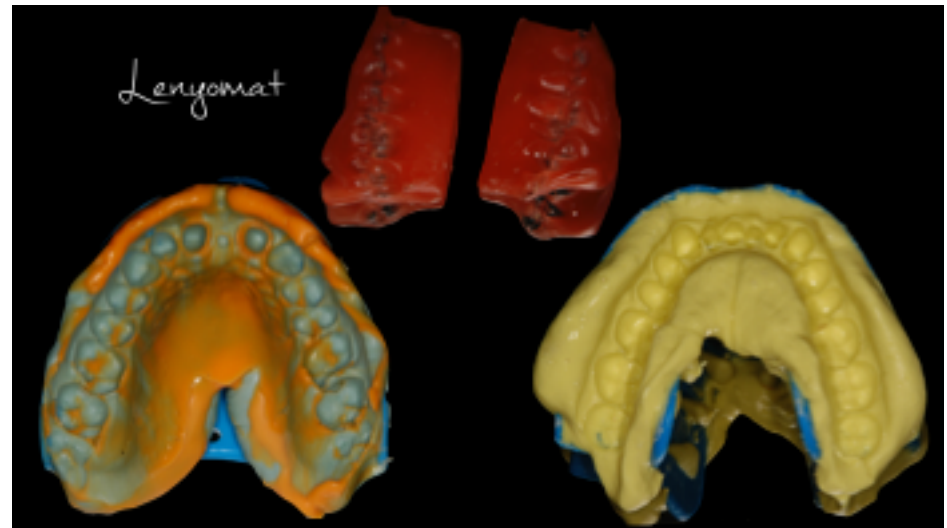

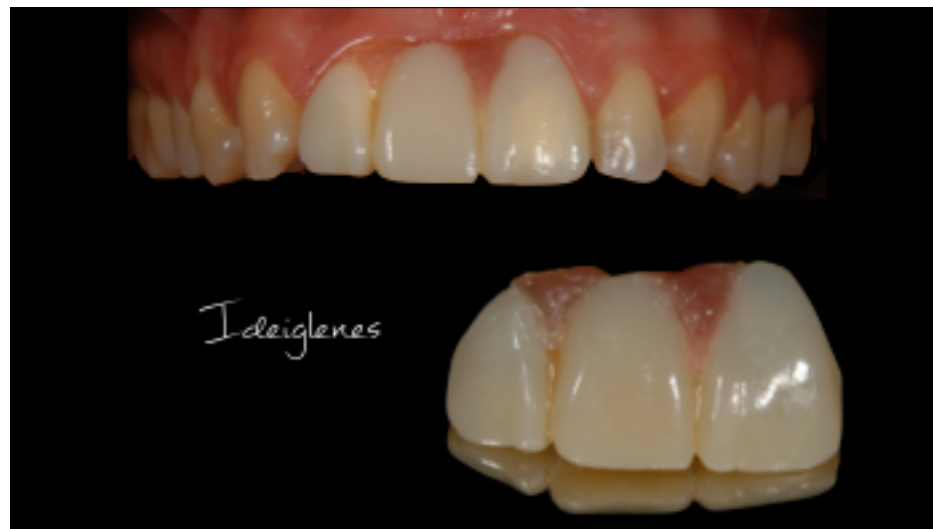

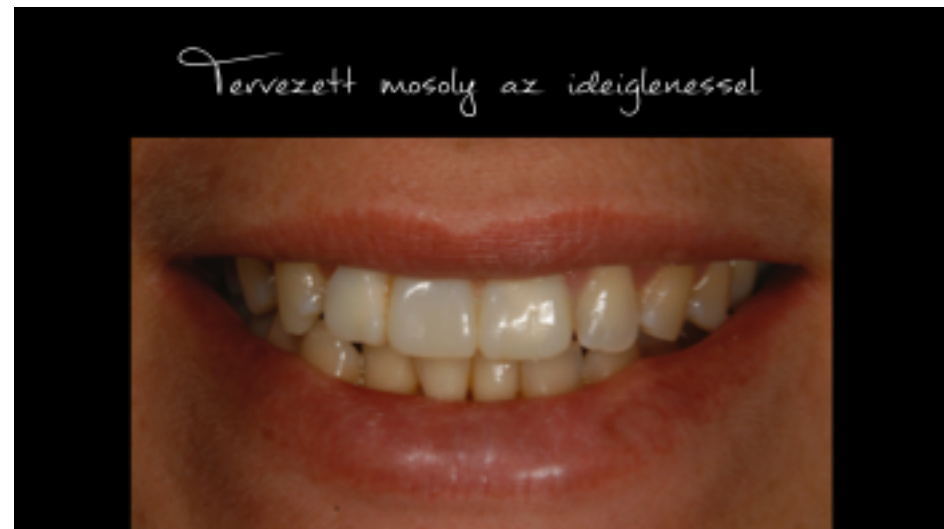

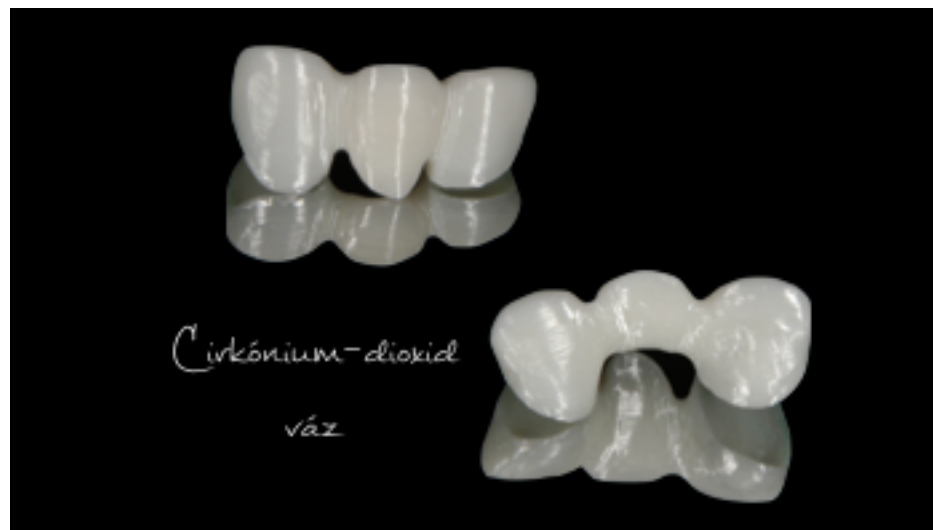

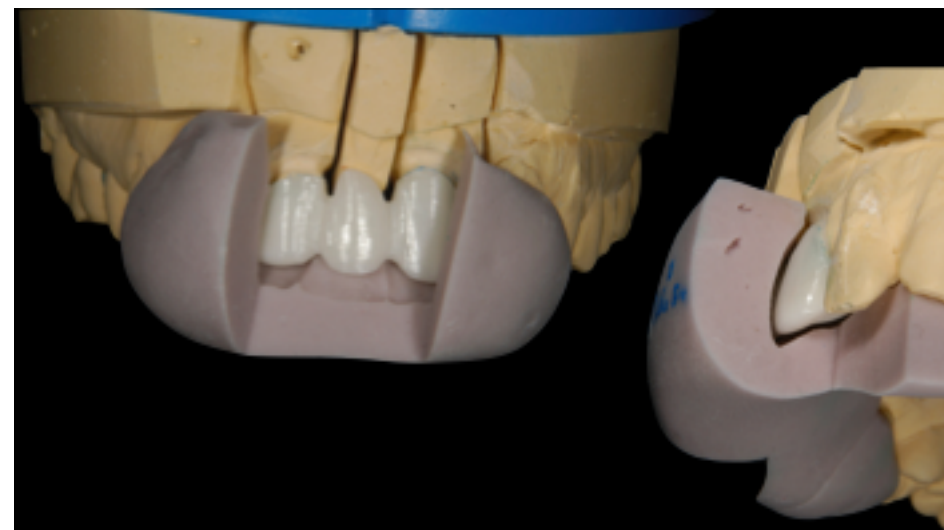

Fogszín meghatározás



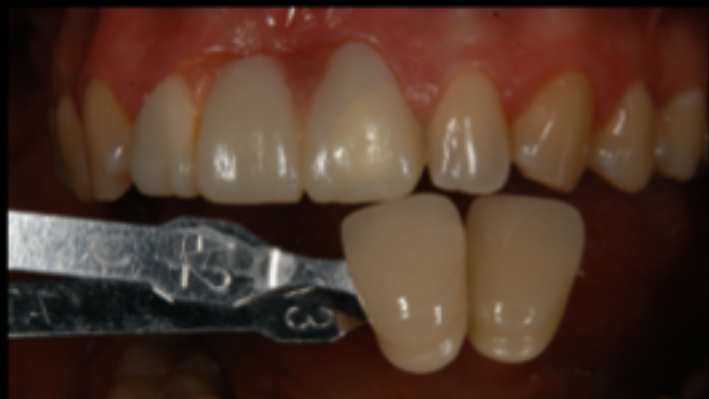

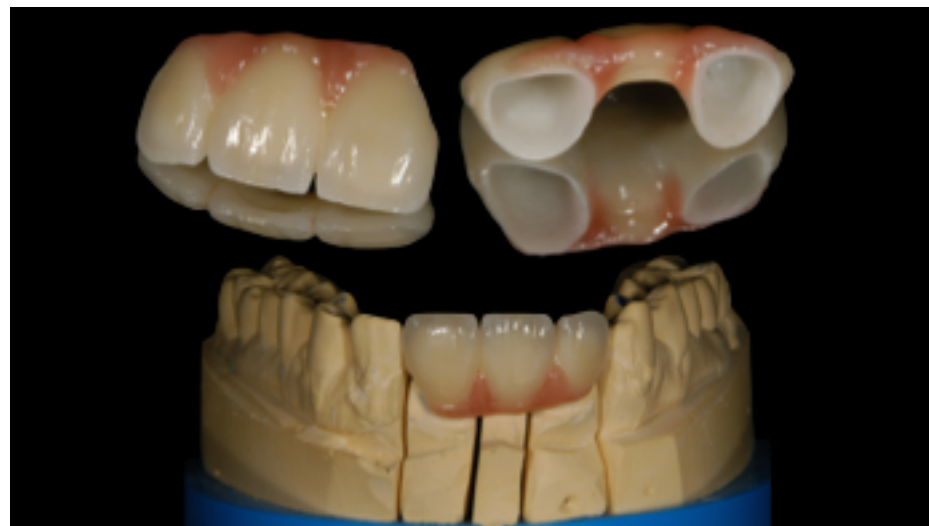

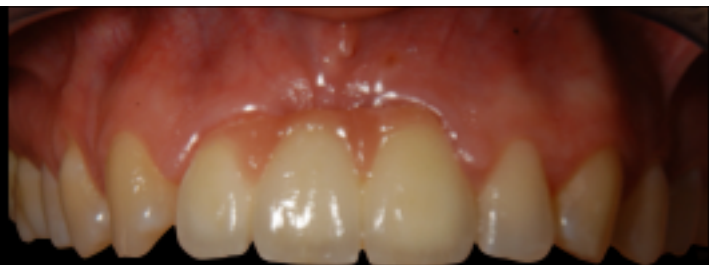

Kész próba

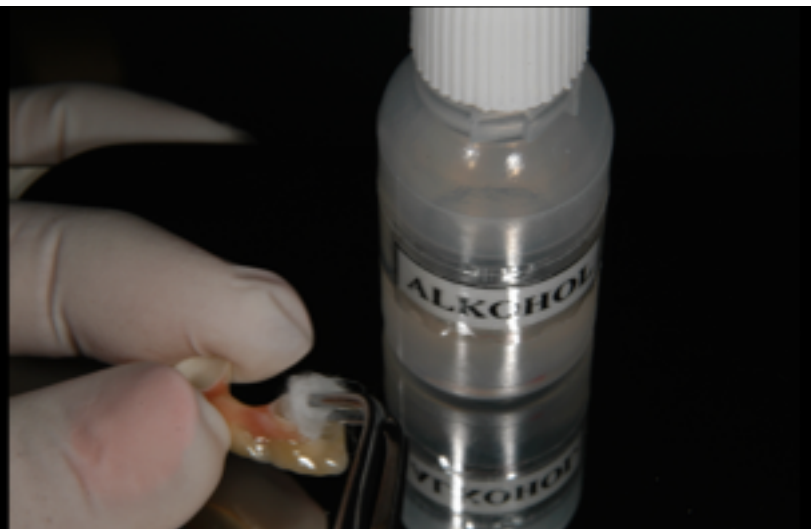

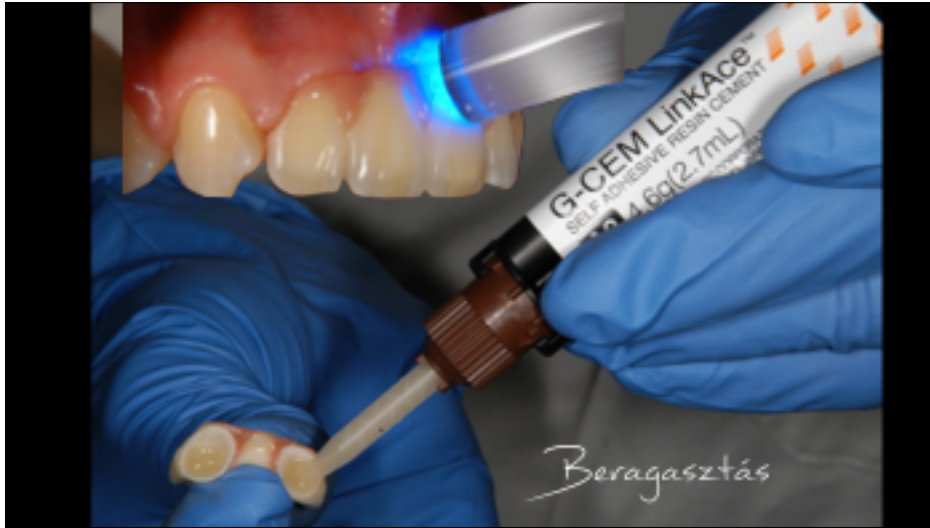

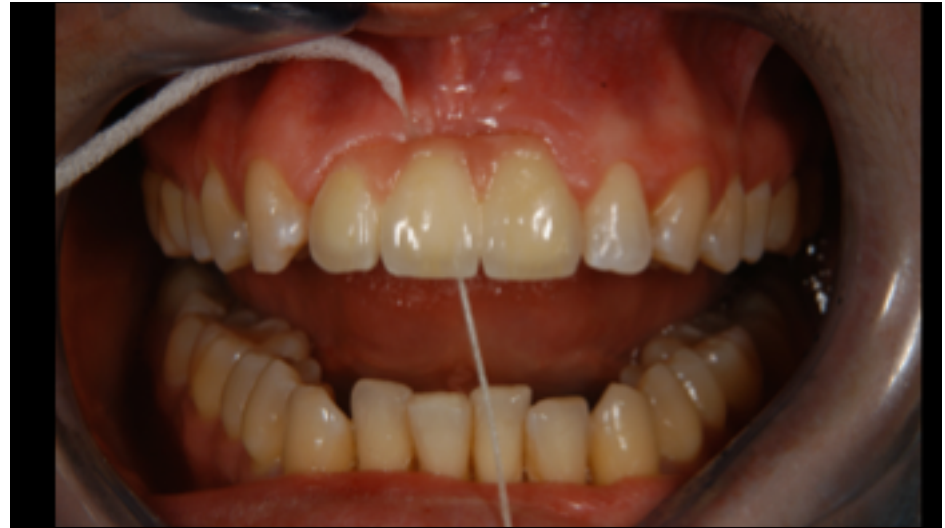

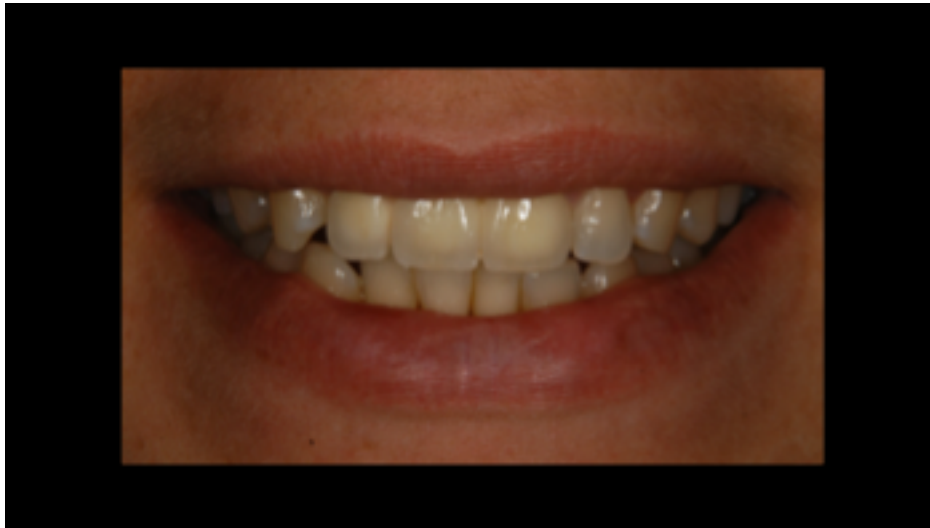

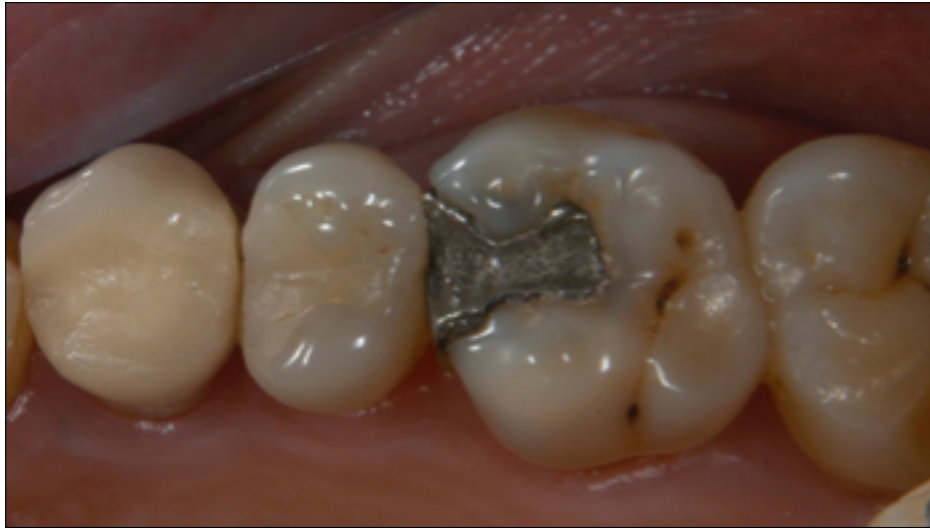

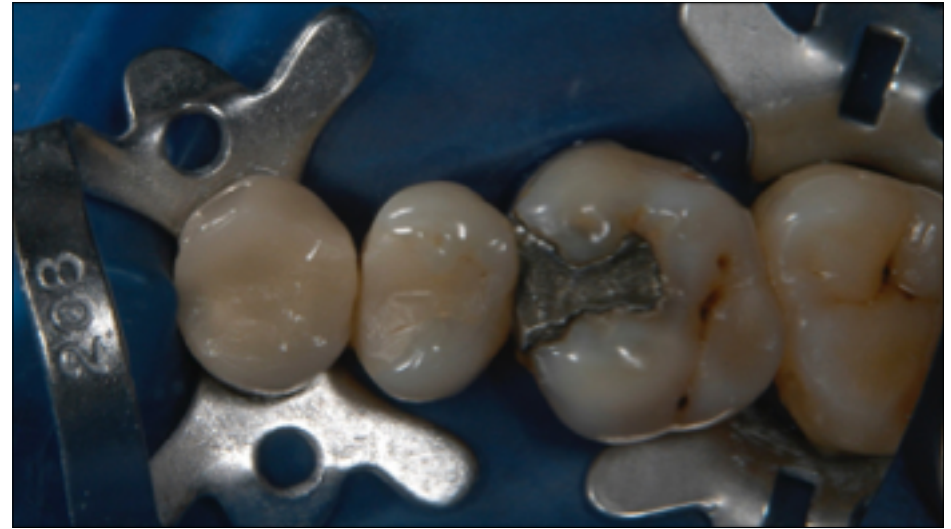

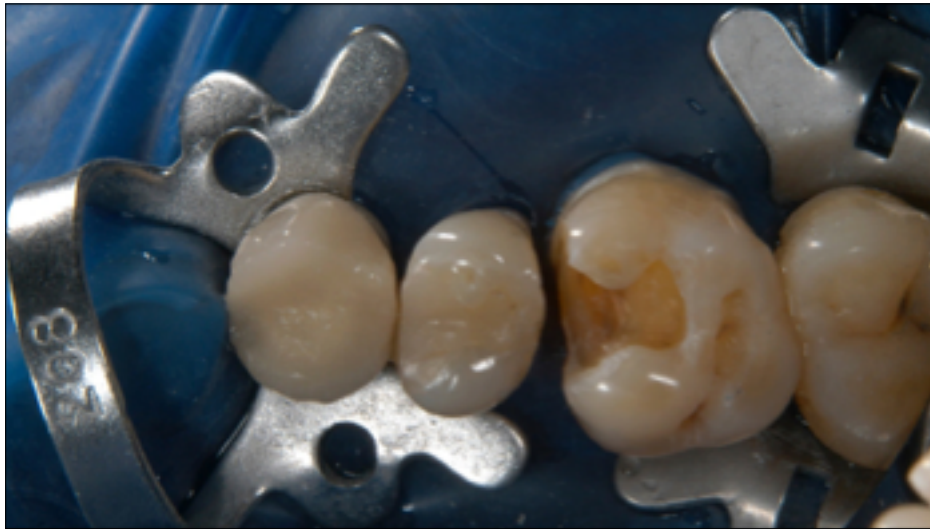

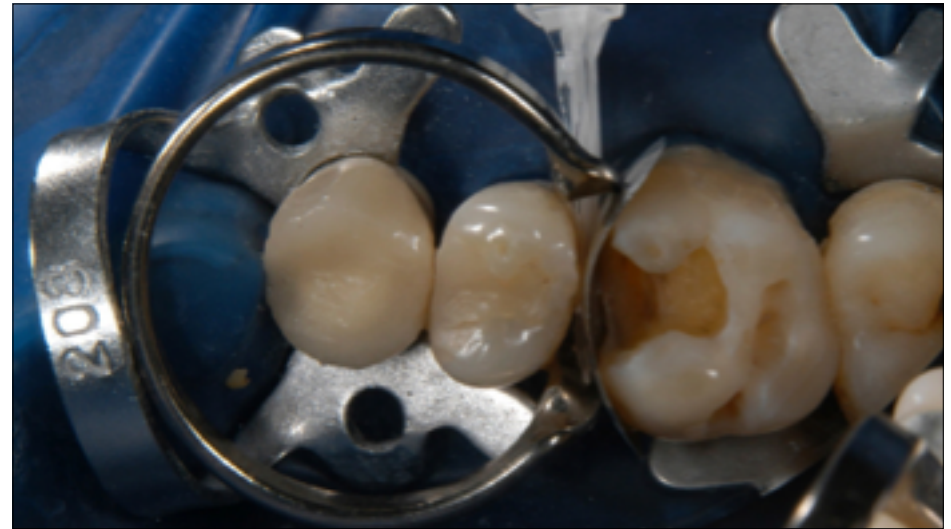

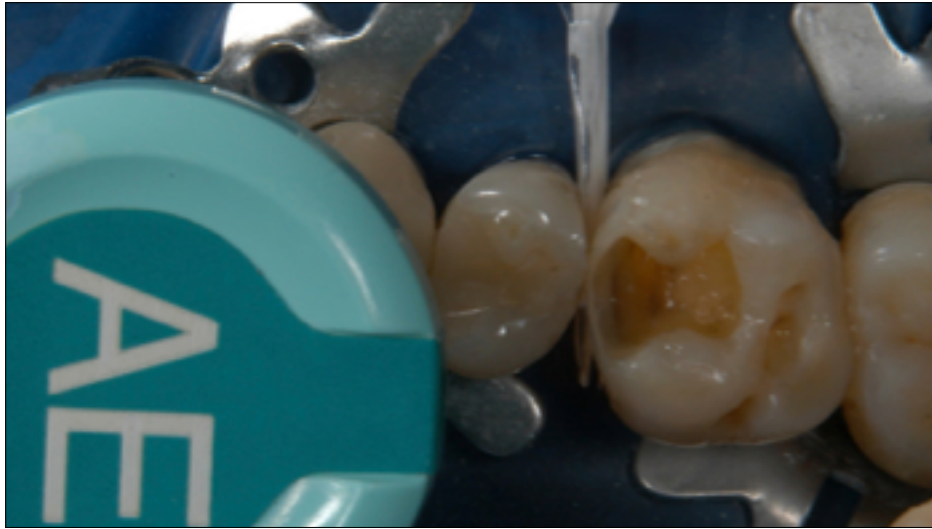

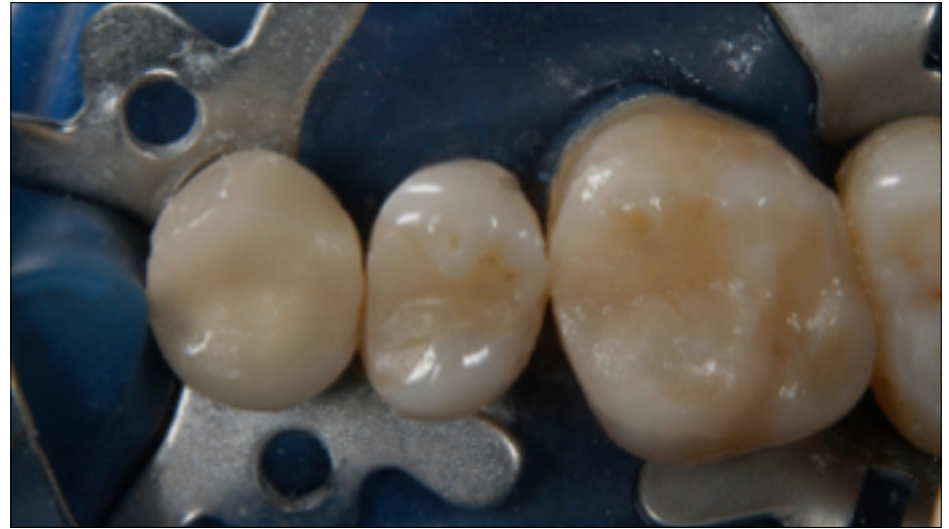

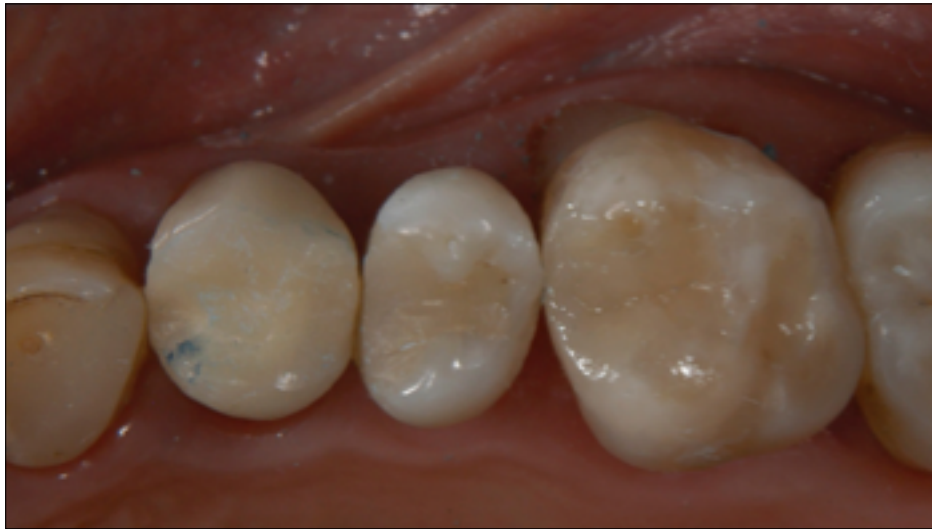

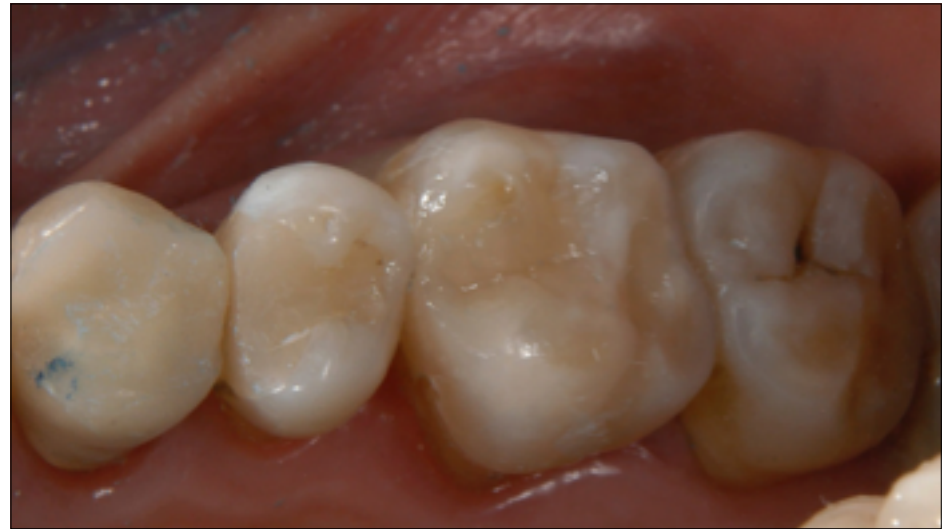

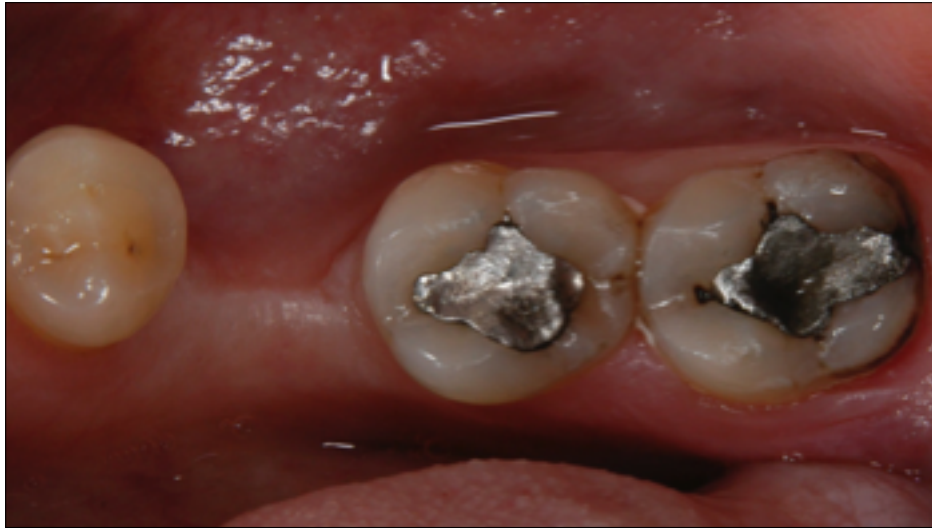

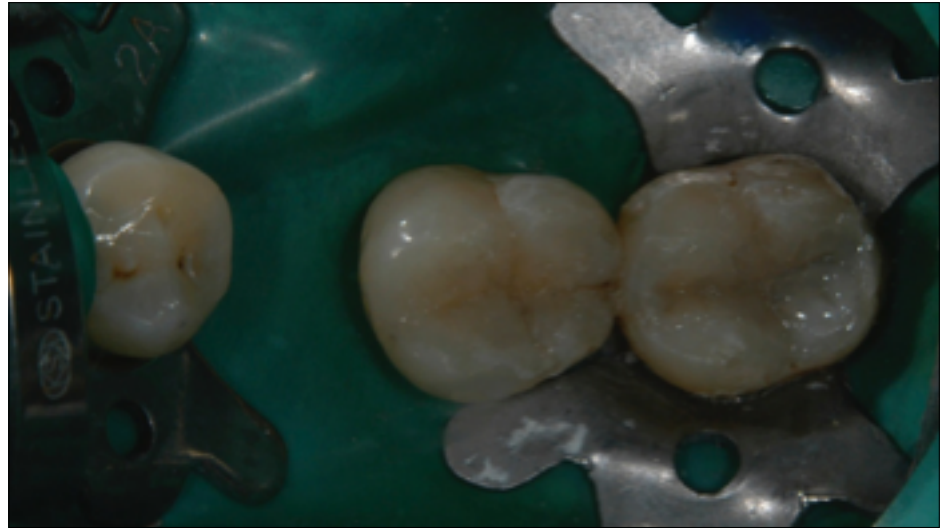

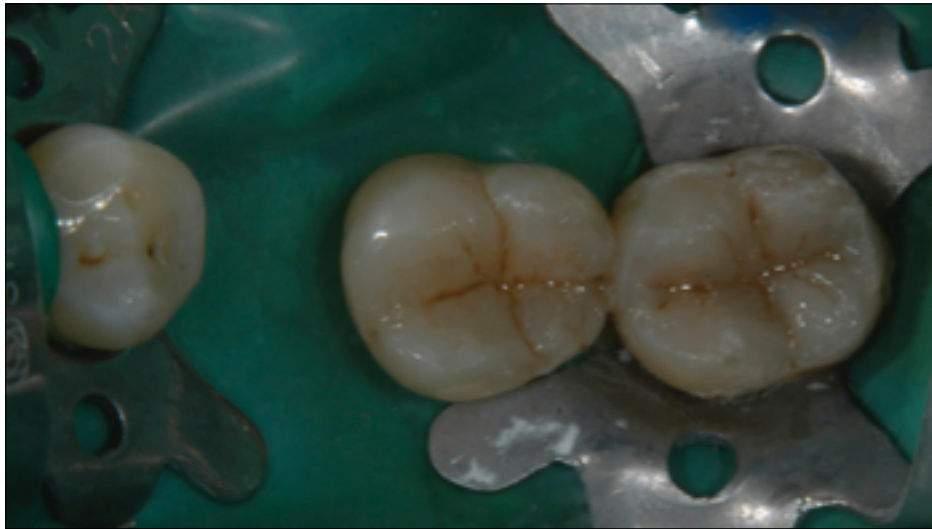

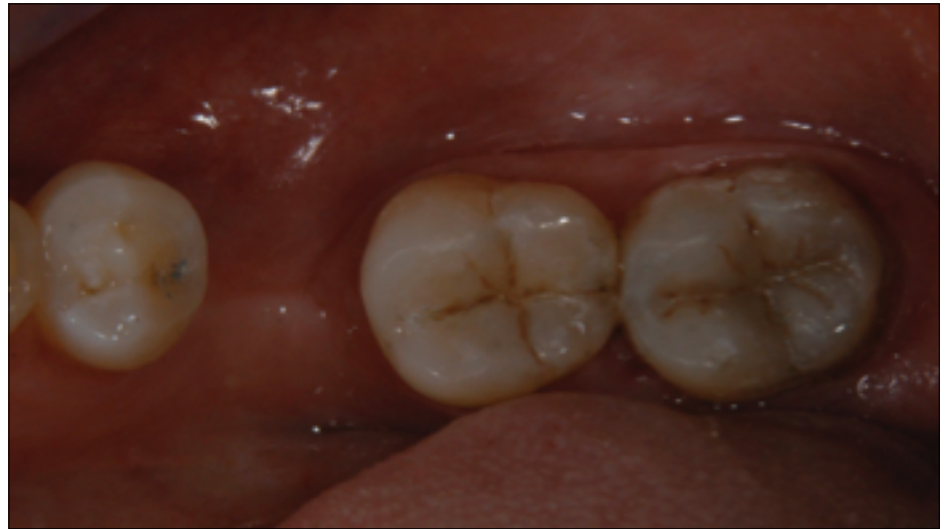

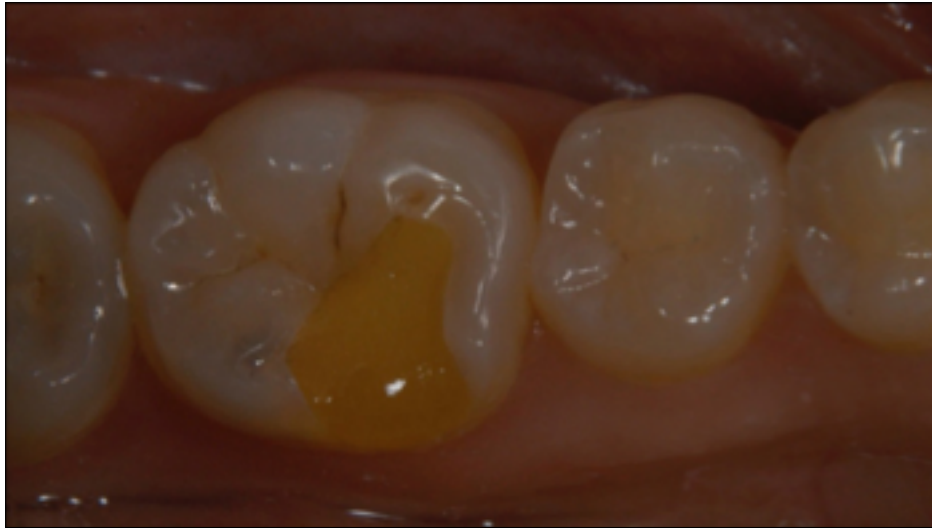

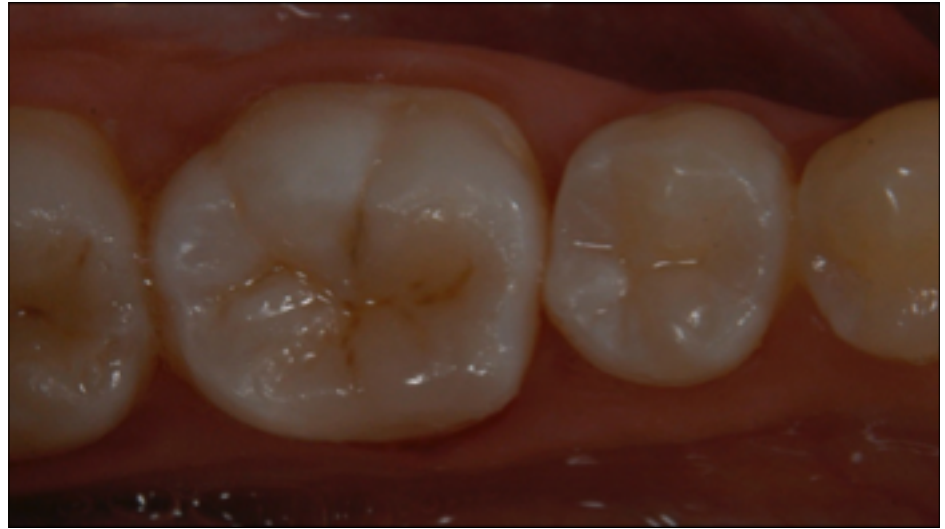

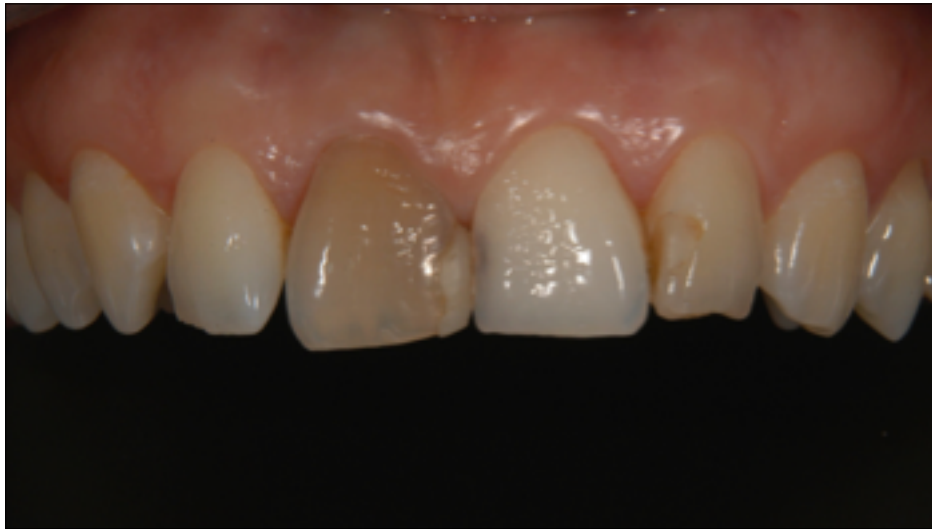

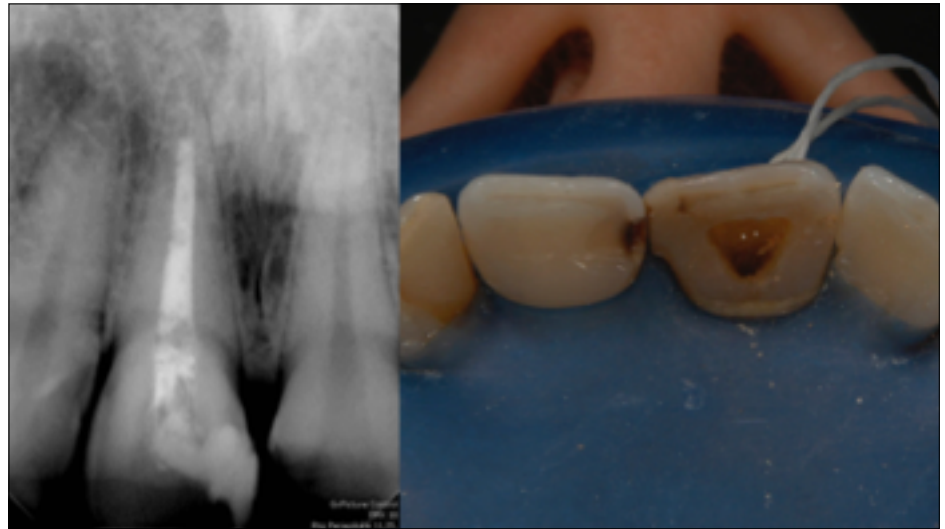

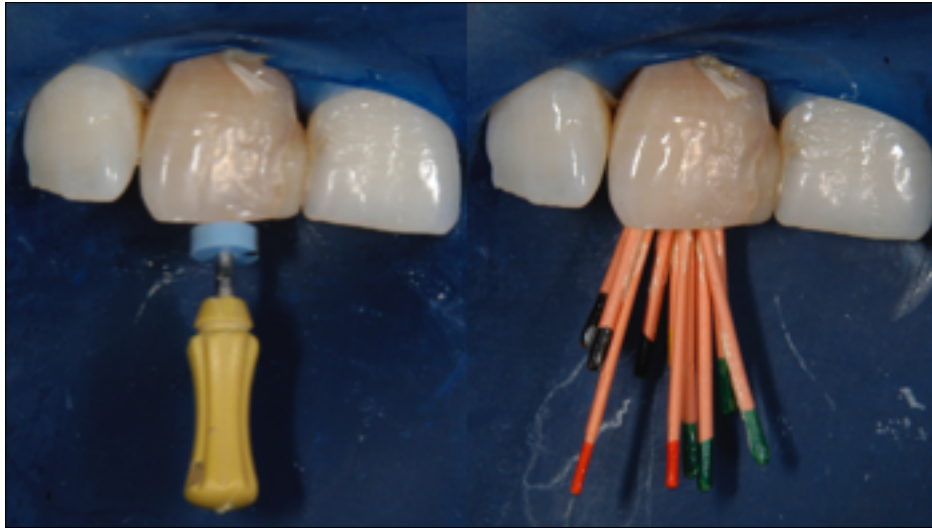

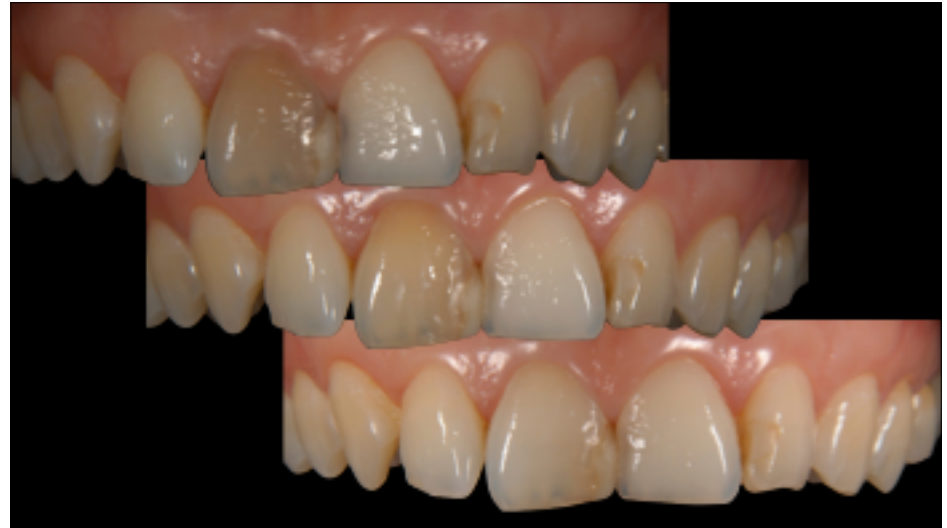

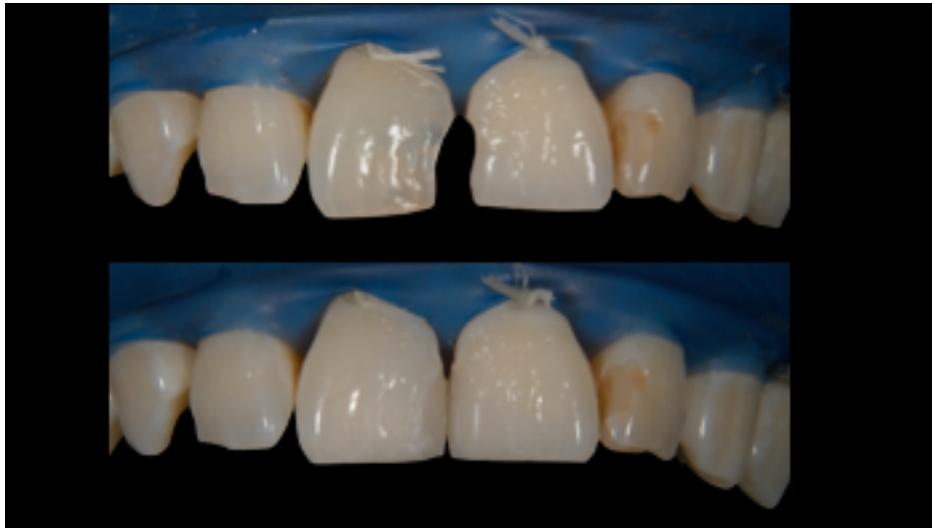

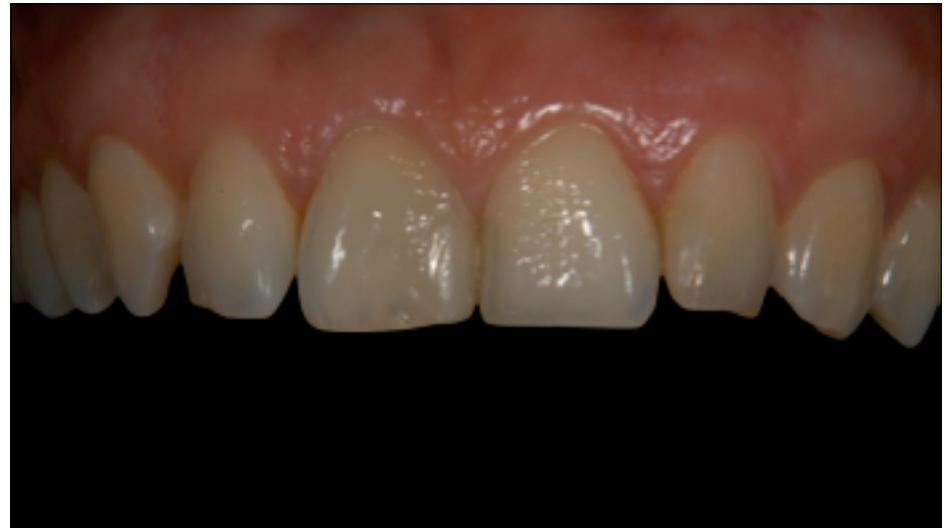

Fogkő



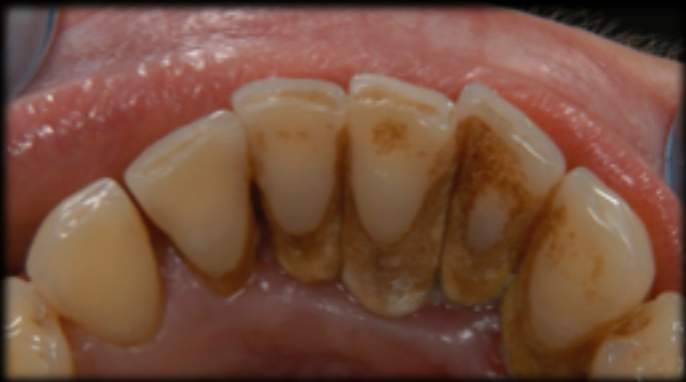

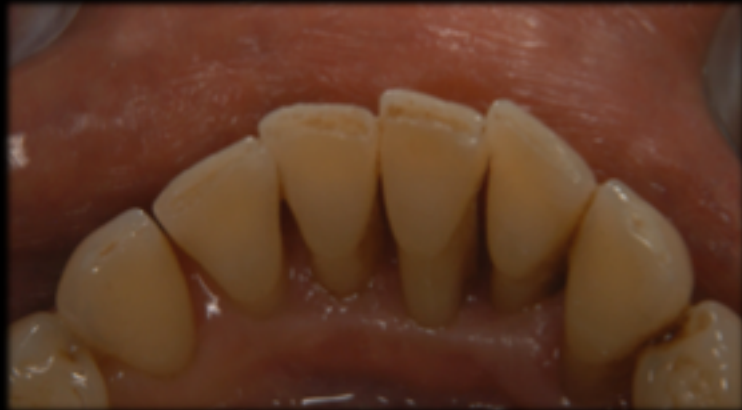

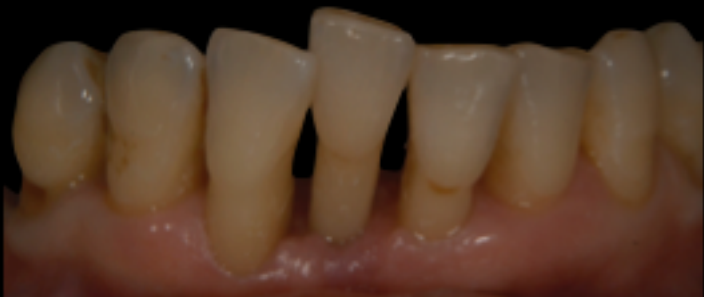

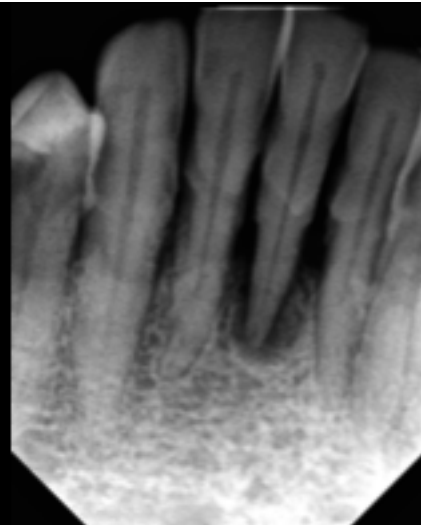

Hetszészvonal berajzolása



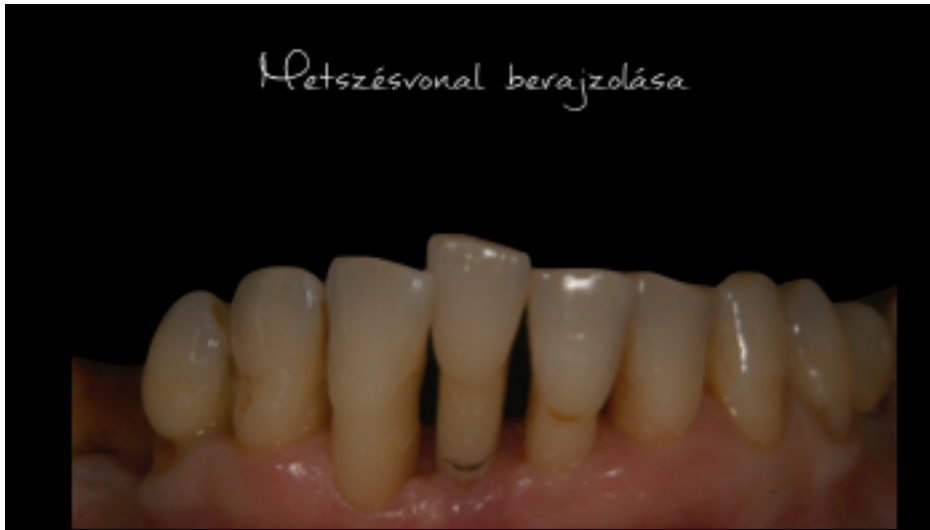

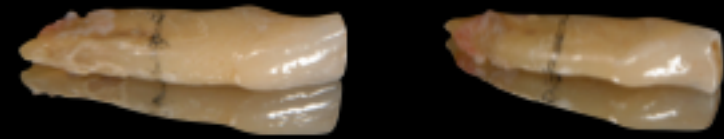

jobb alsó egyes fog eltávolítása



