A szív felszíne és üregei. A szívfal szerkezete, anuli fibrosi, myocardium és a szív billentyűi.

Dr. Ruttkay Tamás

**Anatómiai, Szövet- és Fejlődéstani Intézet
2019.**





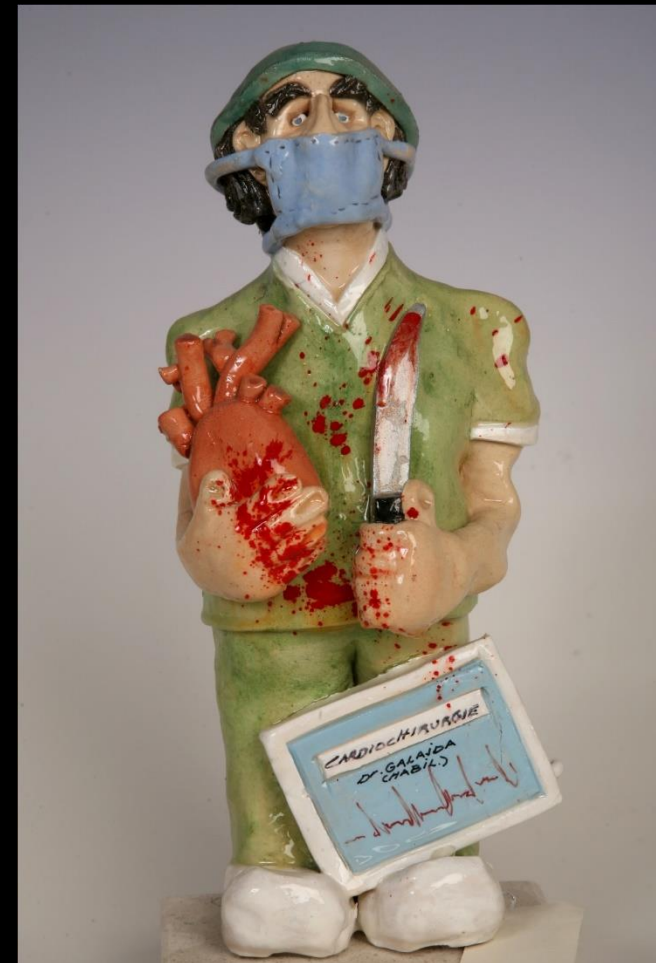

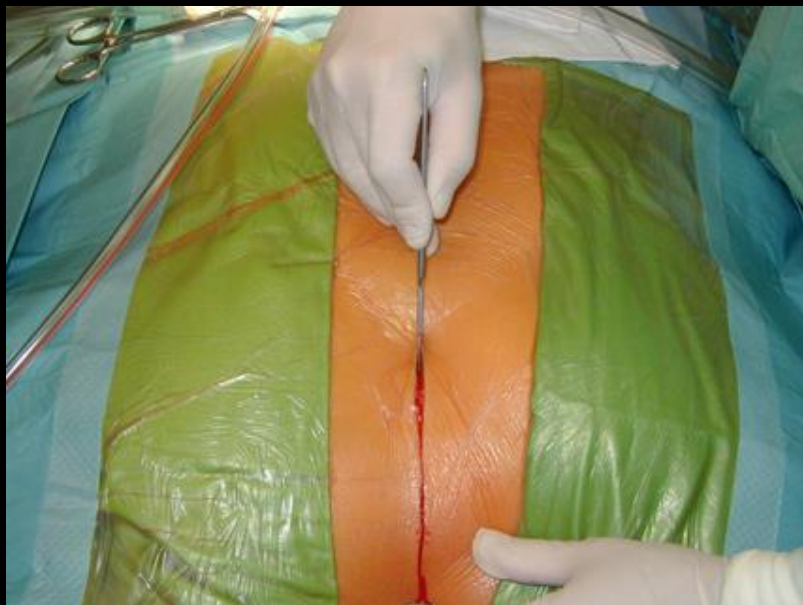

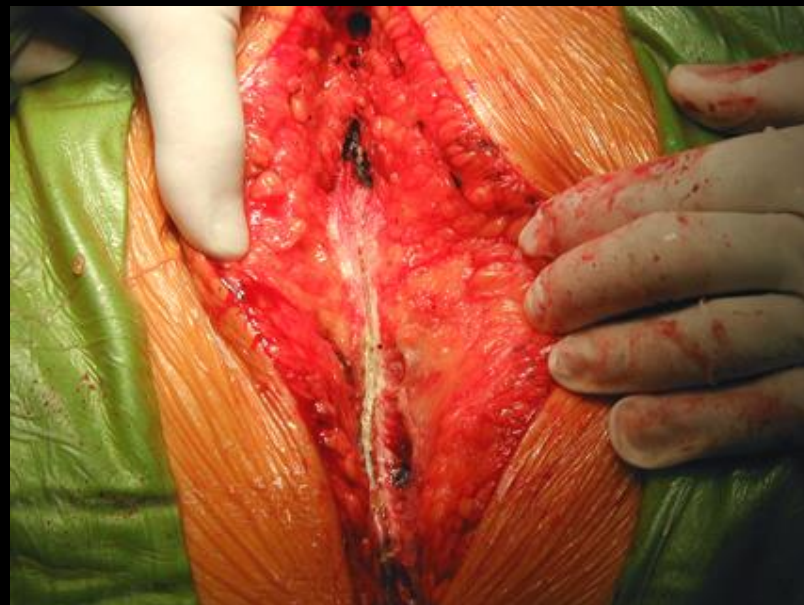

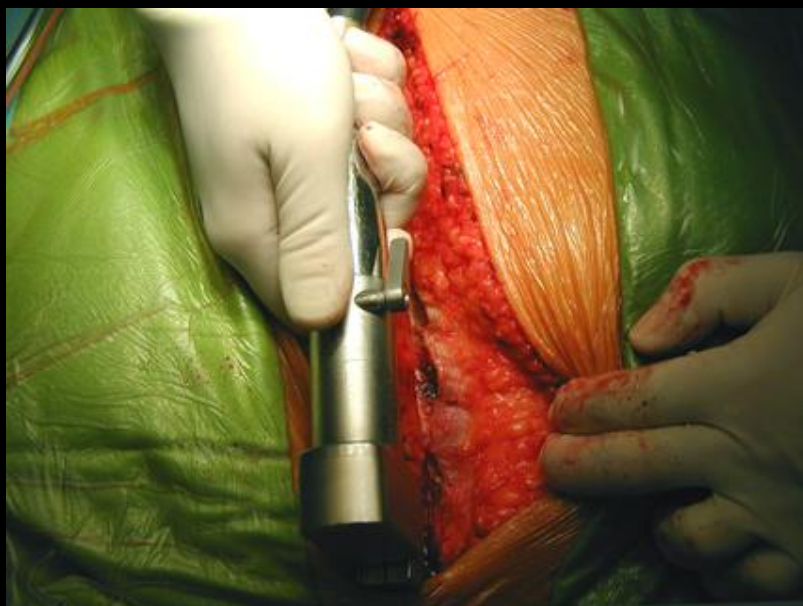

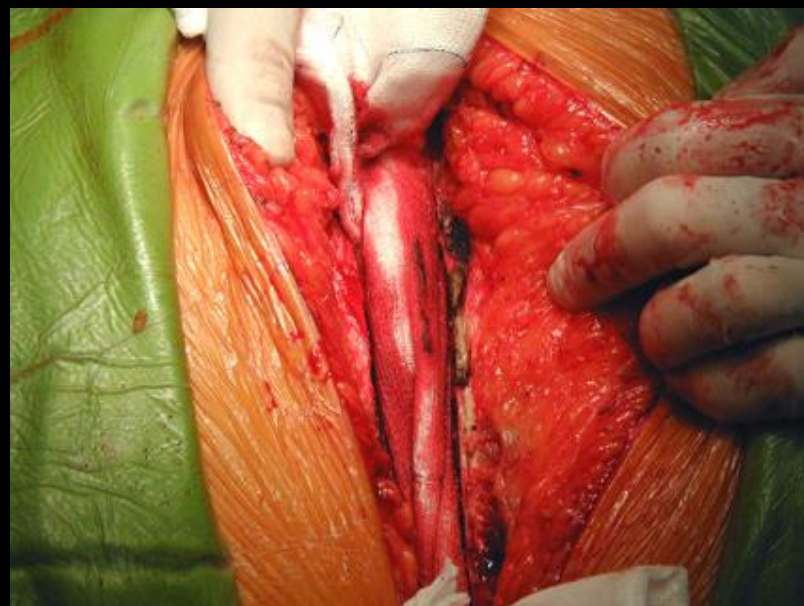

A szív felszíne

Facies sternocostalis:
→ szegycsont és bordák

Facies diaphragmatica:
→ rekesz

**Facies posterior /
mediastinalis:**
→ mediastinum posterius

Facies pulmonalis:
→ tüdő



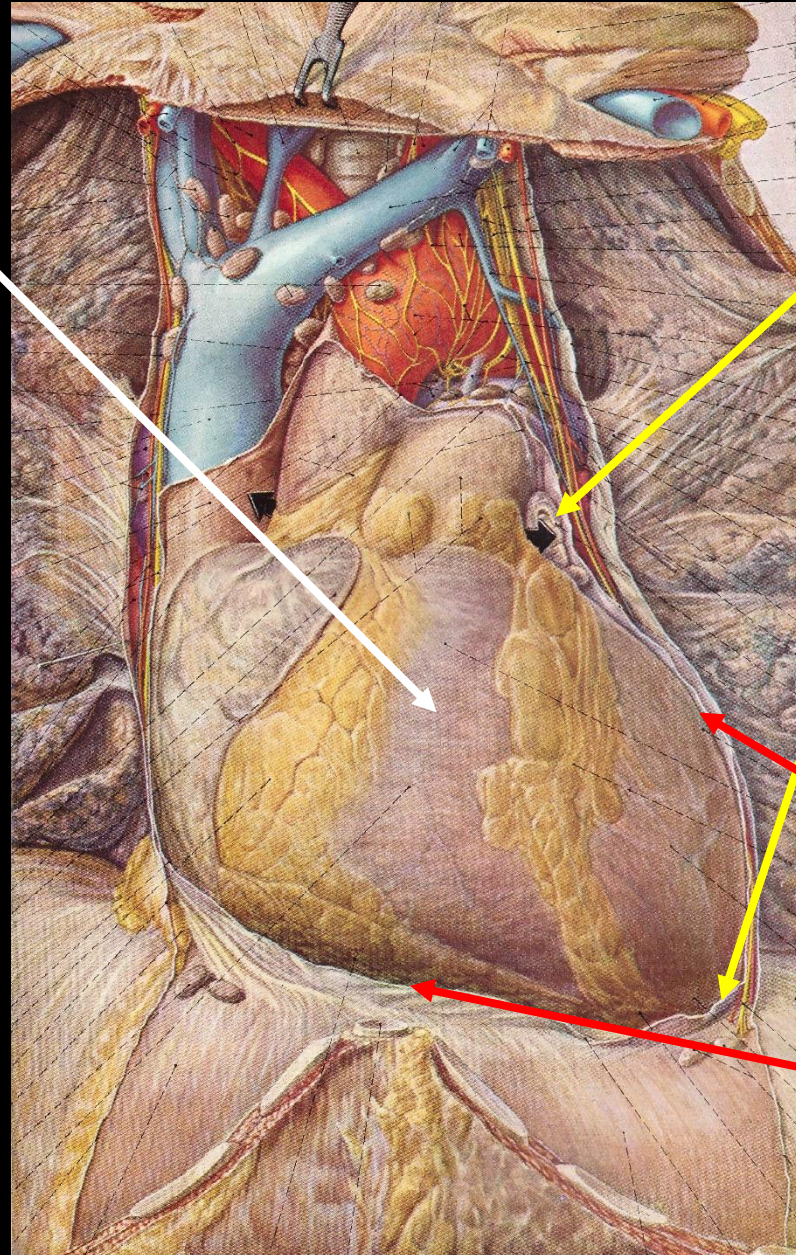

Basis cordis

Apex cordis

Margo obtusus / sinister:
→ bal kamrai „tompa”
szél

Margo acutus / dexter:
→ jobb kamrai „hegyes”
szél

Facies sternocostalis





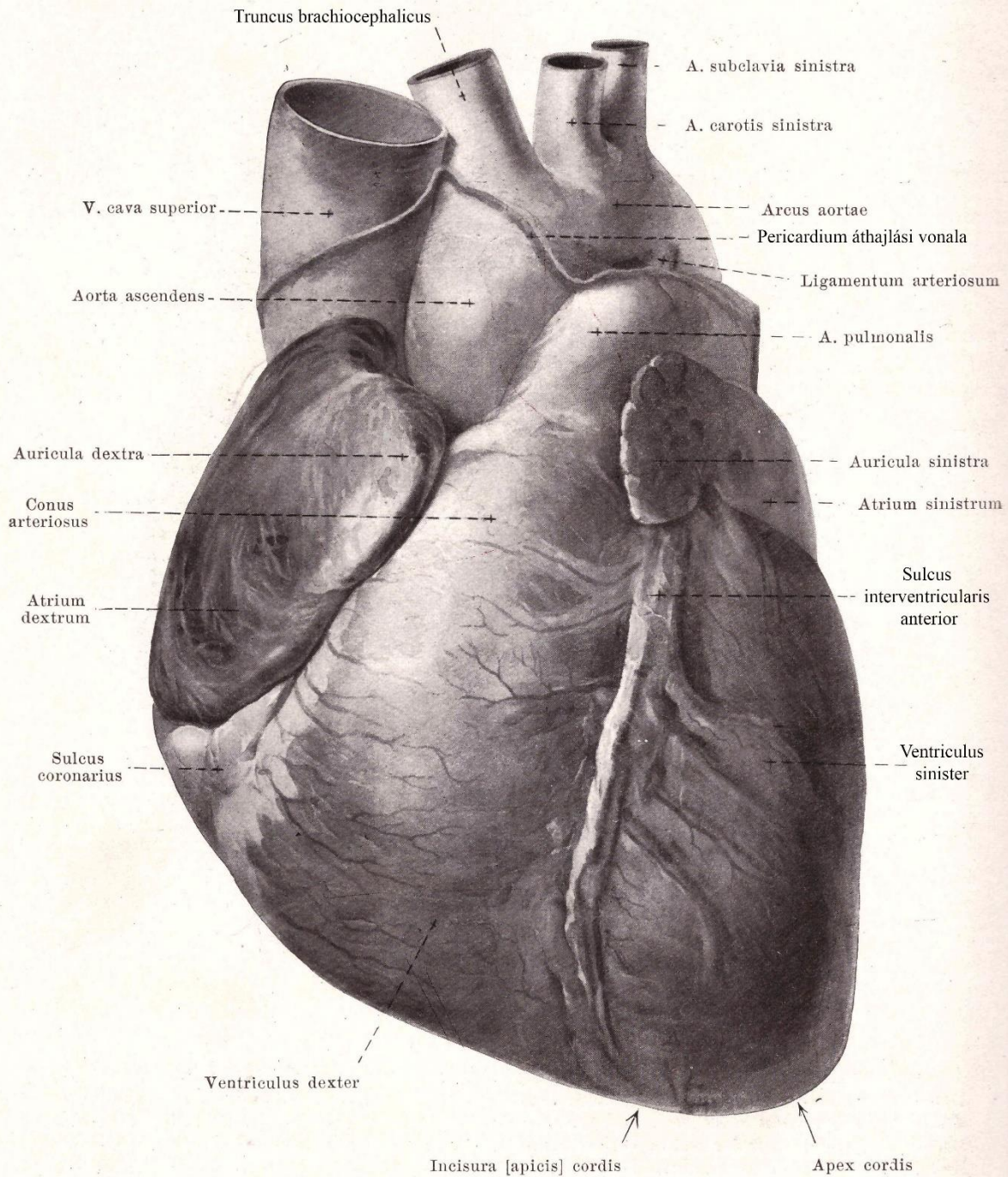

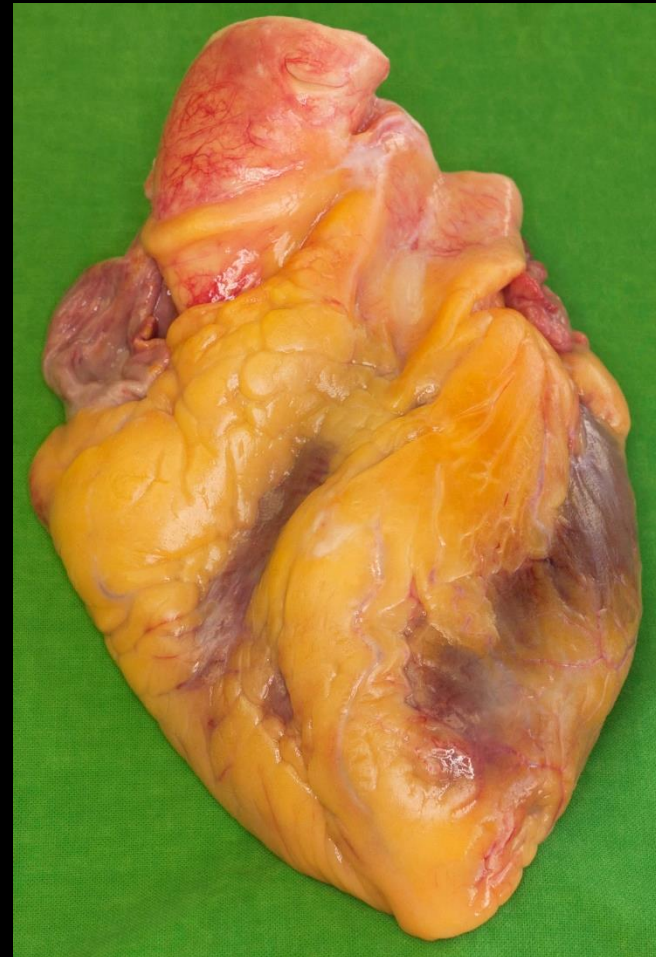

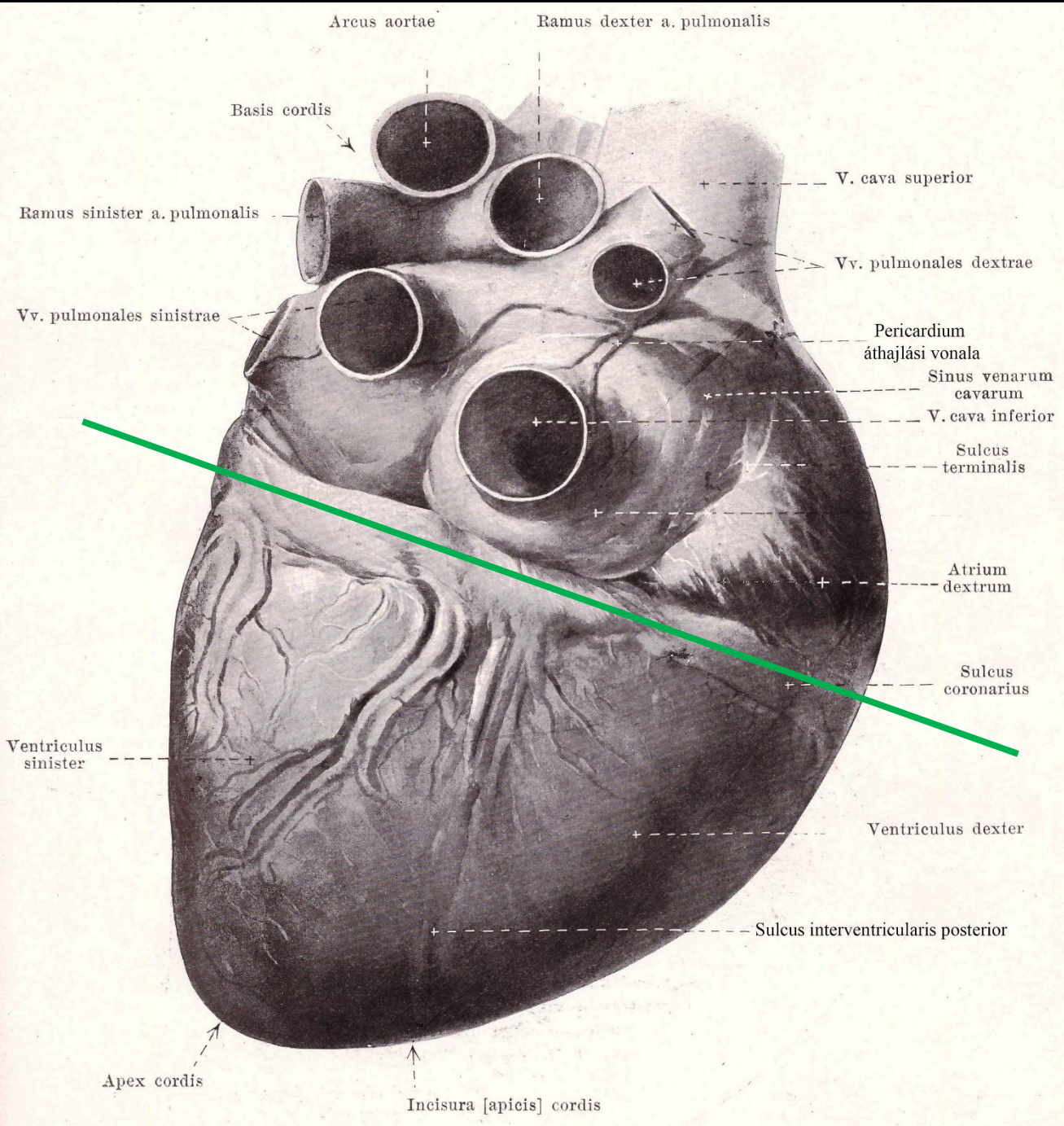

Facies
mediastinalis
 +
diaphragmatica

A szív üregei

Test (oxigénszegény vér)



Vena cava sup. + inf.



Atrium dextrum

- Sinus venarum cavarum
- Auricula dextra
(tulajdonképpen pitvar)



Ventriculus dexter



Truncus pulmonalis



Tüdő



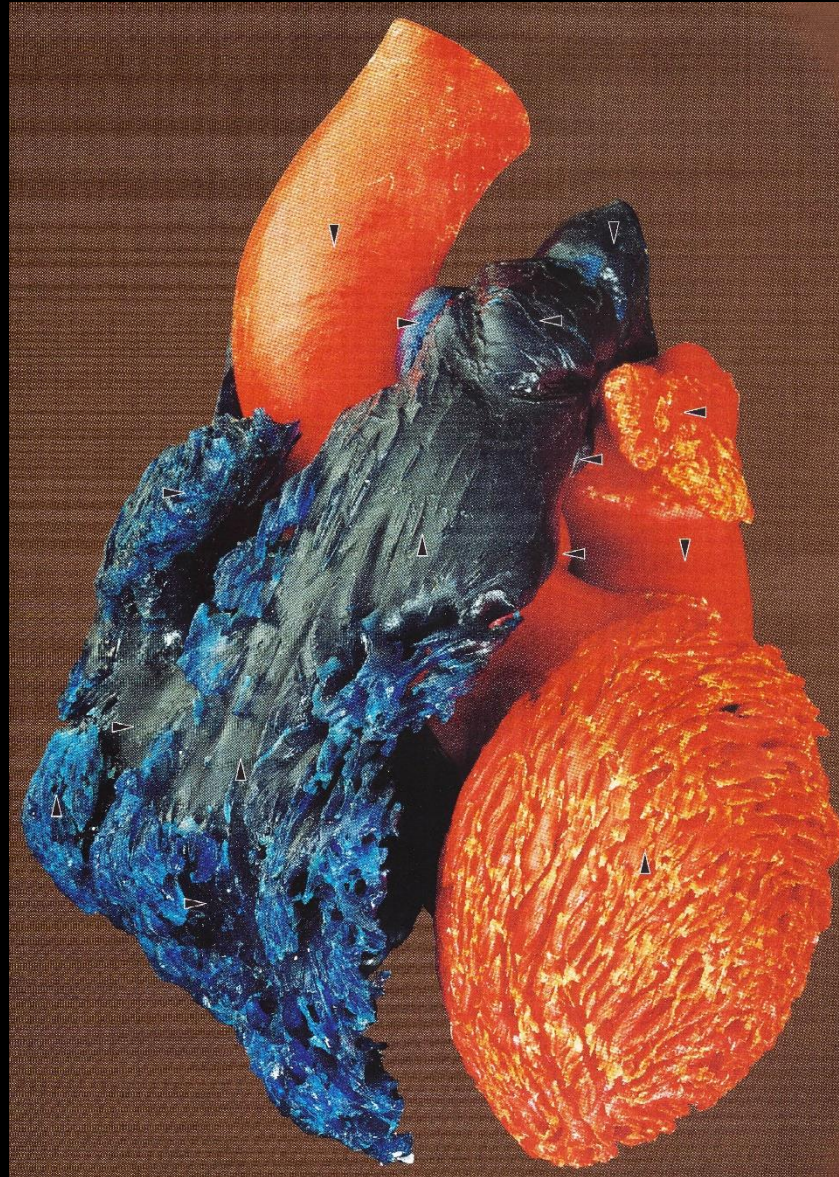

Anderson-Becker

Tüdő (oxigéngazdag vér)



Venae pulmonales



Atrium sinistrum



Ventriculus sinister



Aorta



Test

A szív falának szerkezete

Epicardium
(*pericardium*
viscerale)

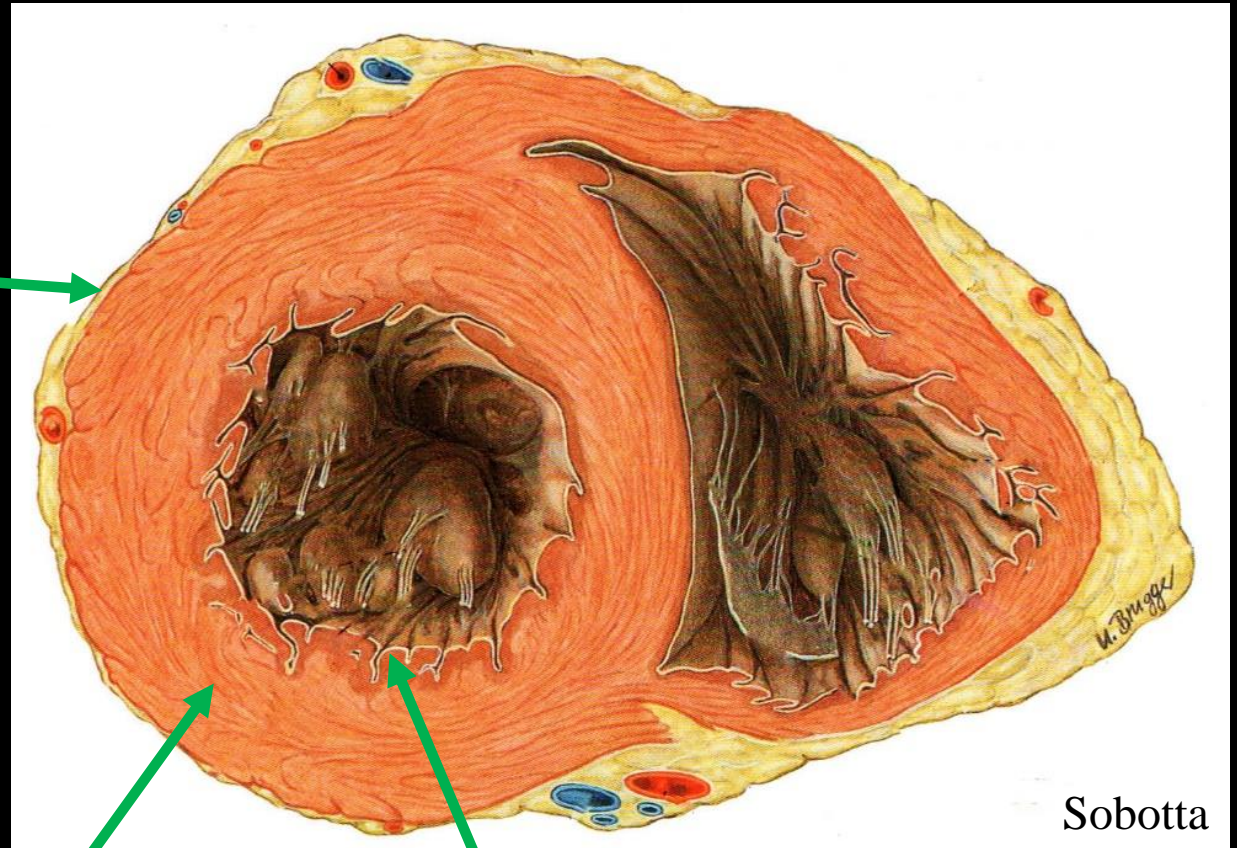

Sobotta

Myocardium

Endocardium

Myocardium

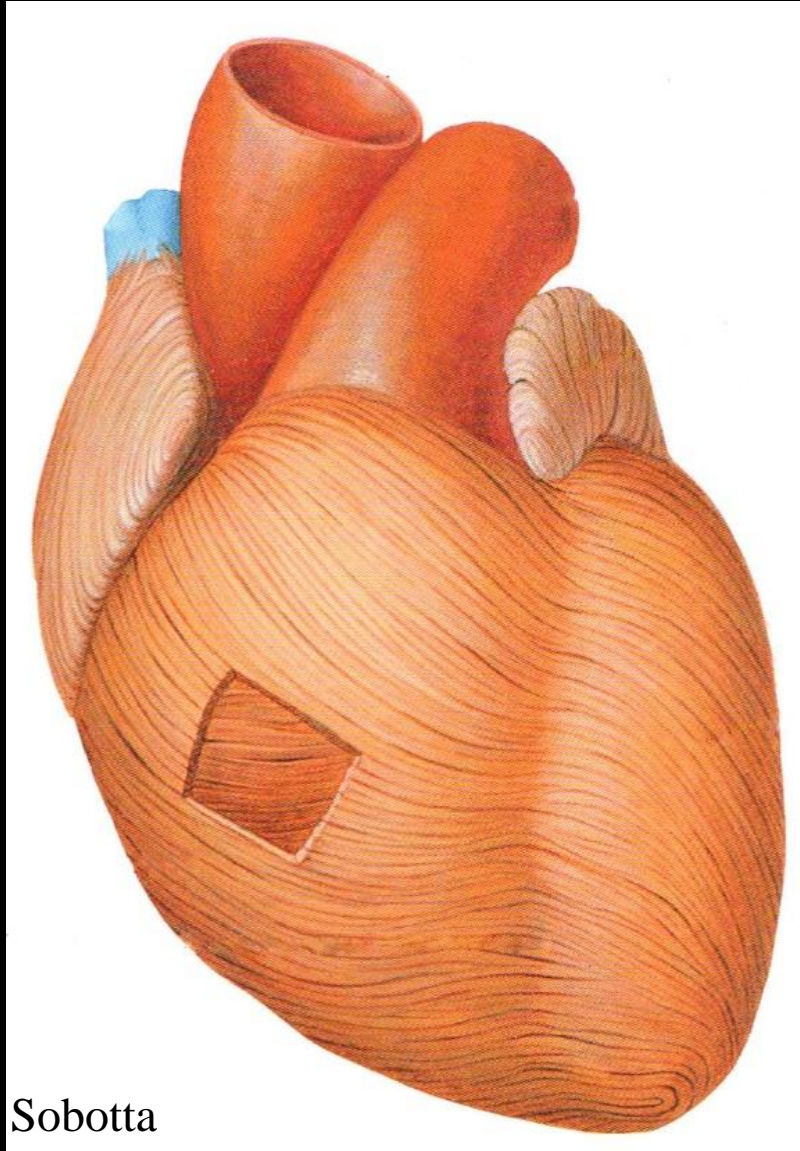

Sobotta

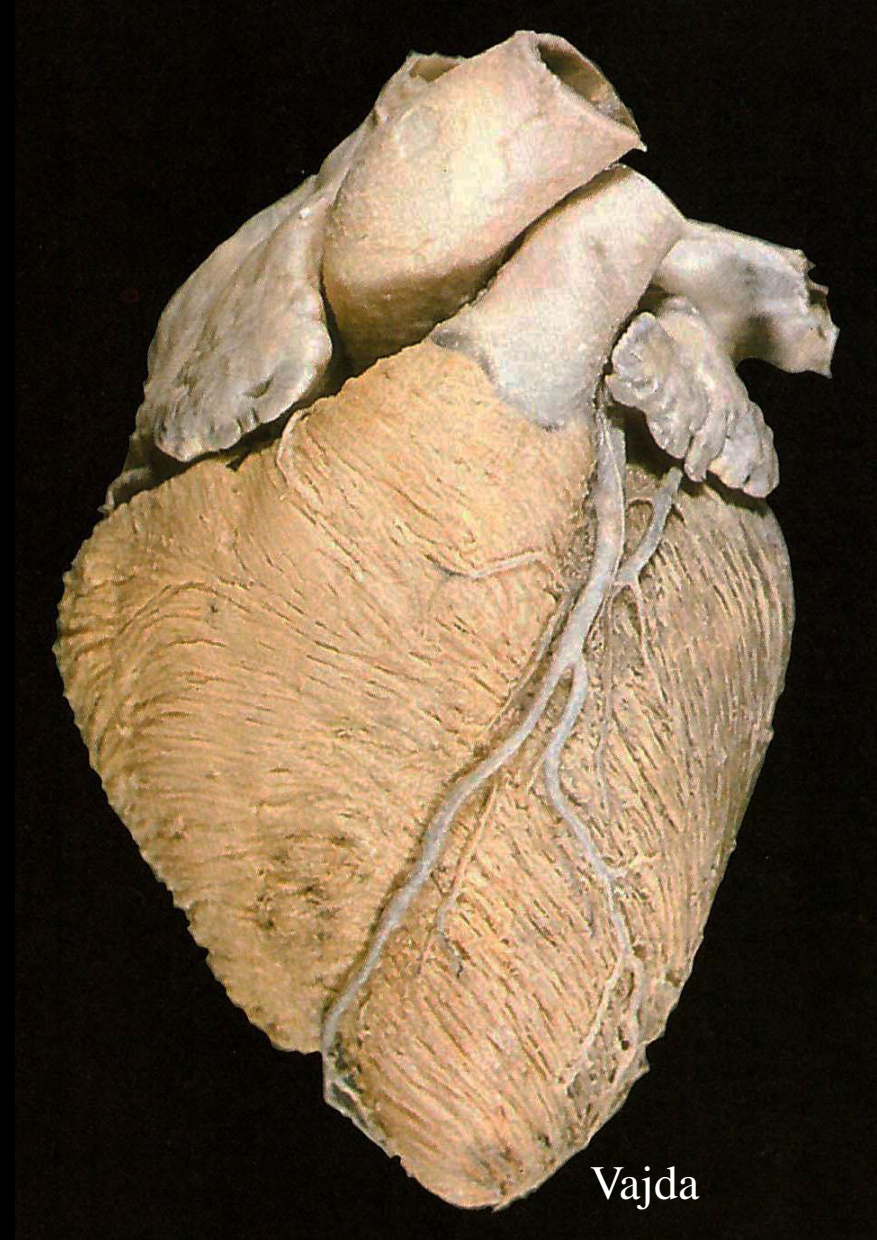

Vajda

Myocardium



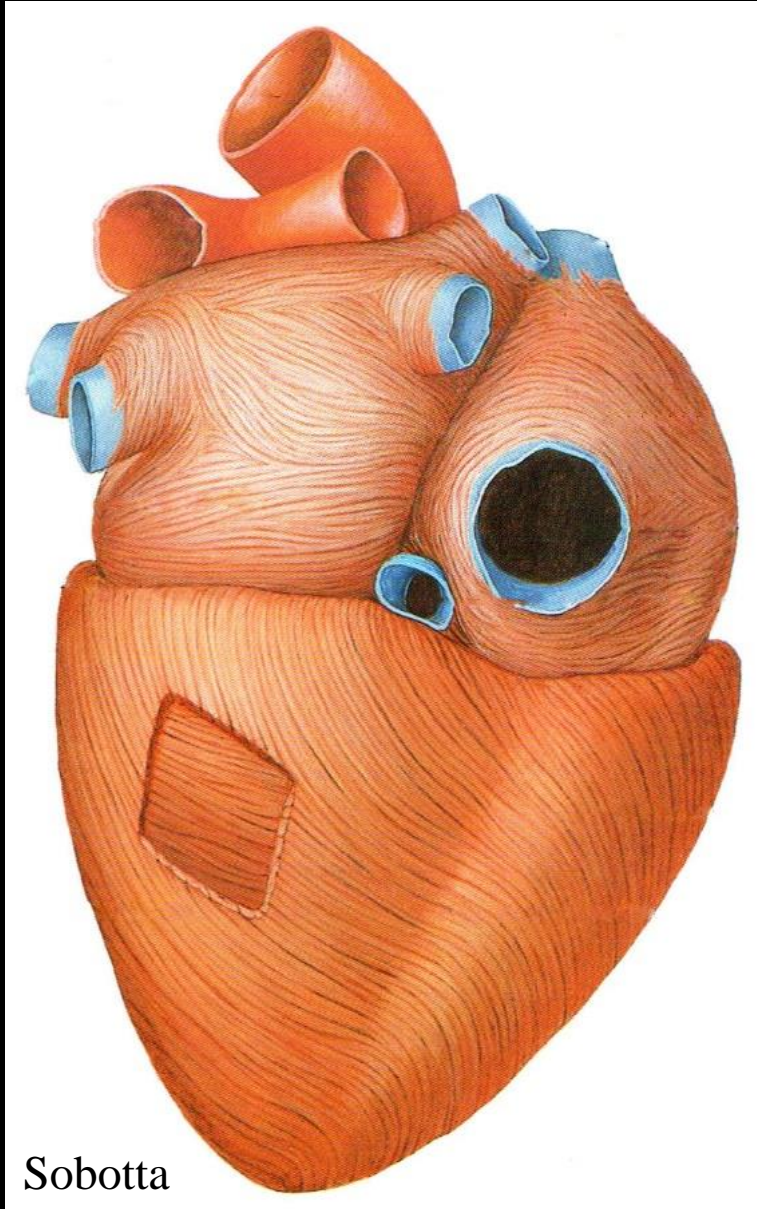

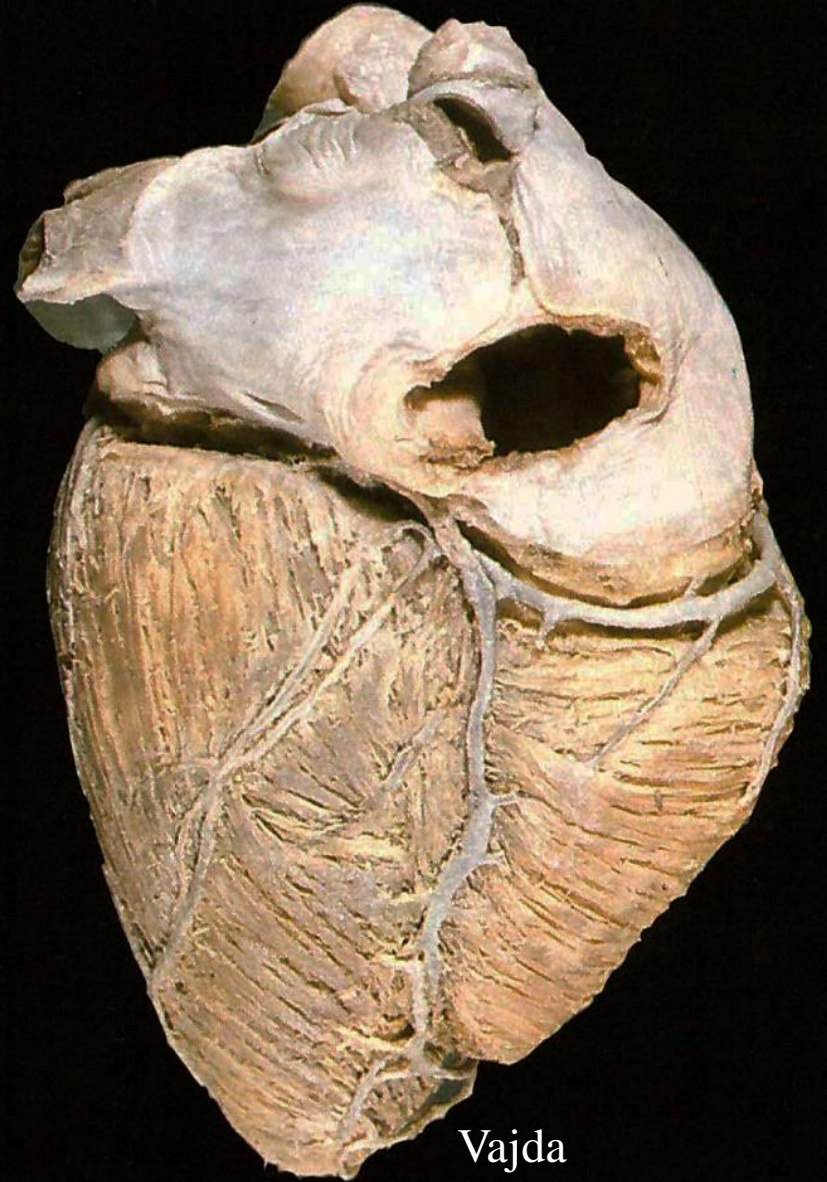

A kamrai myocardium



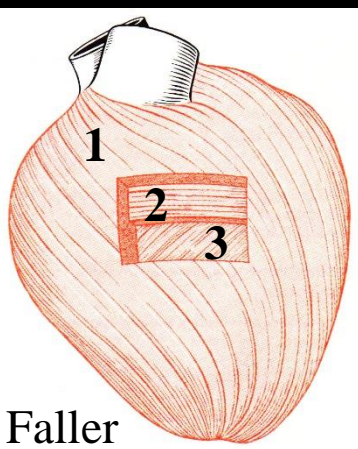

Faller



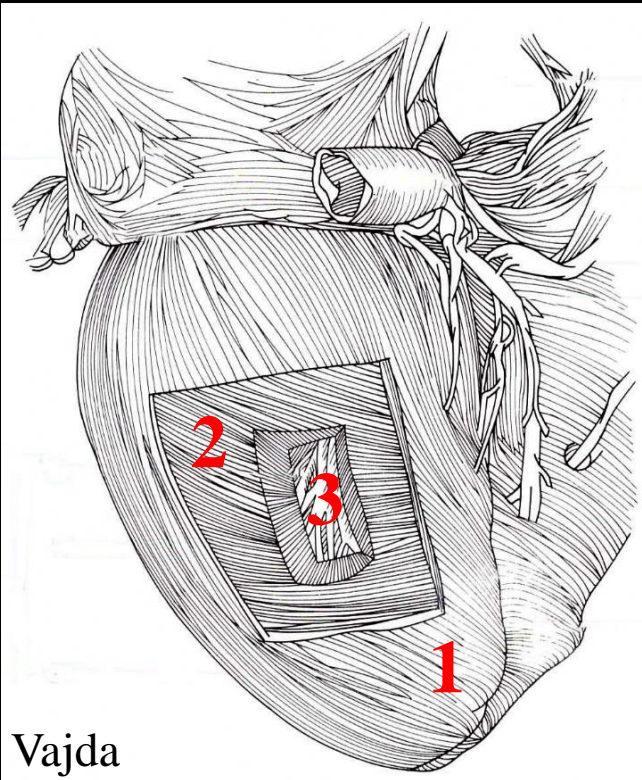

Vajda



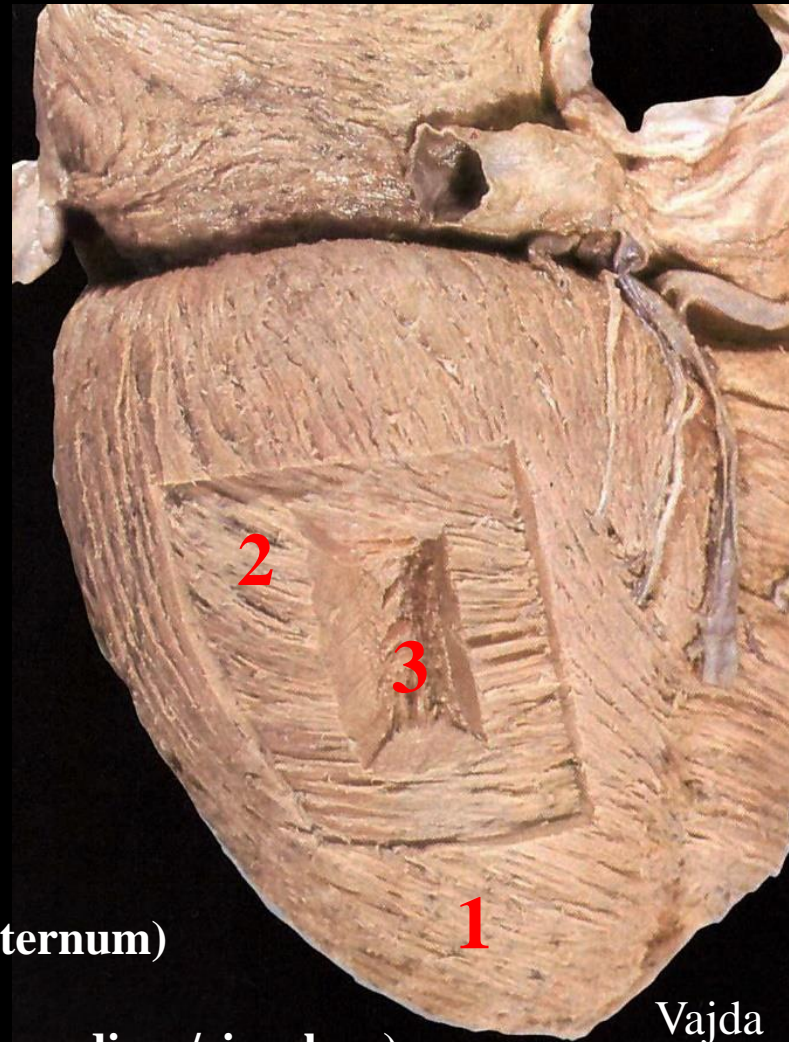

Vajda



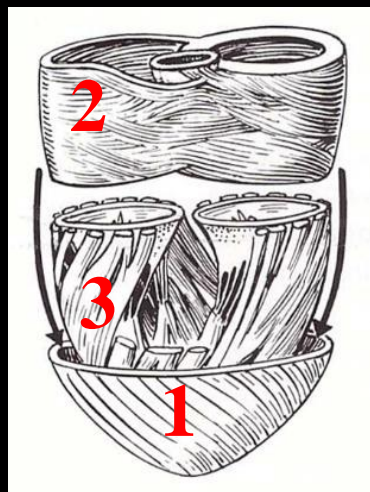

Szentágothai

1. Külső ferde/meredeken spirális réteg (stratum externum)
2. Középső körkörös/laposan spirális réteg (stratum medium/circulare)
3. Belső hosszanti réteg (stratum internum)

Myocardium



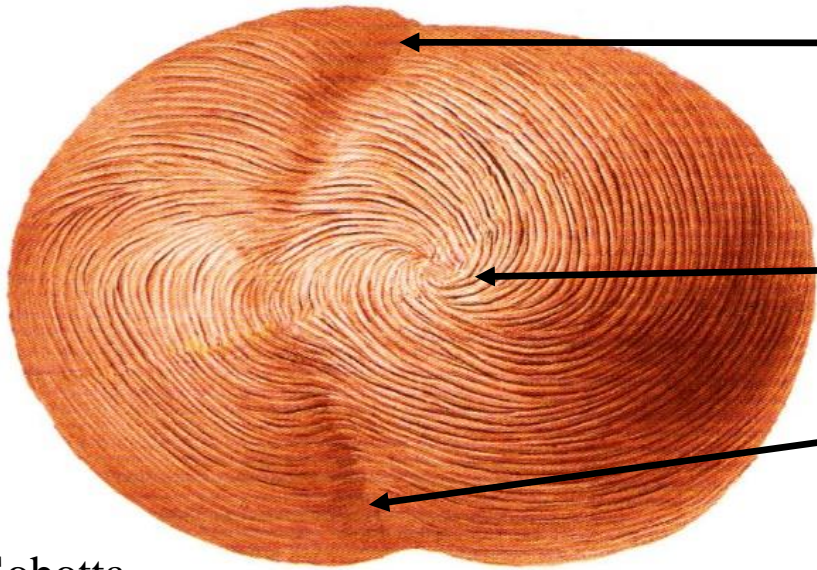

Sulcus interventricularis anterior

Vortex cordis

Sulcus interventricularis posterior

Sobotta

Septum interventriculare

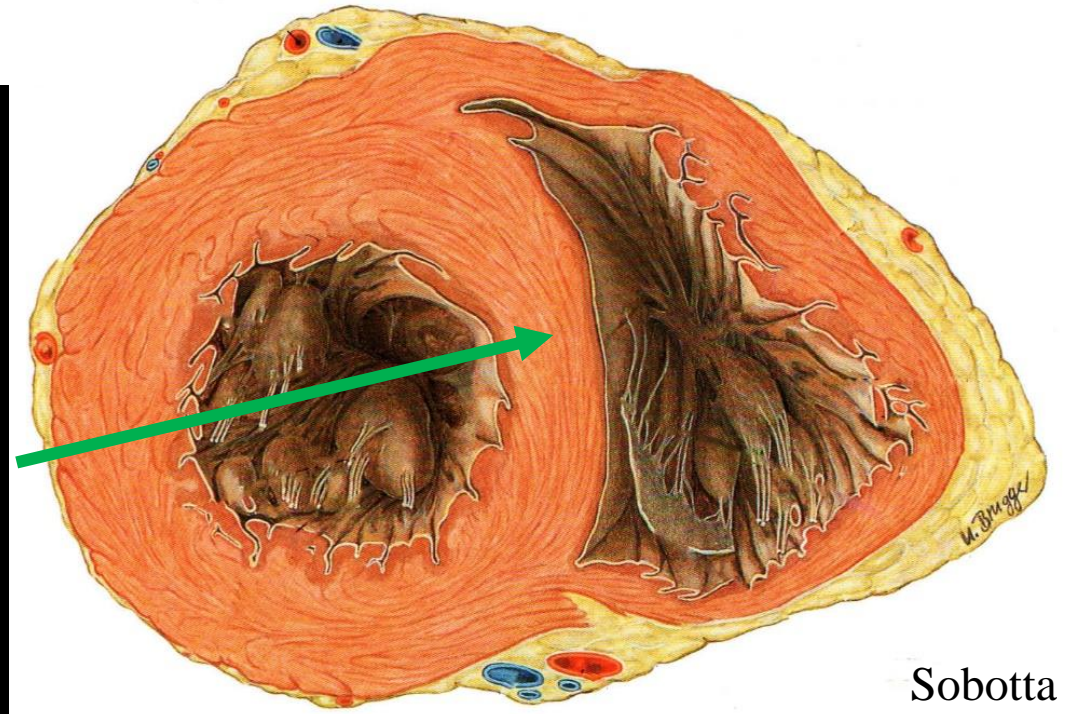

Sobotta



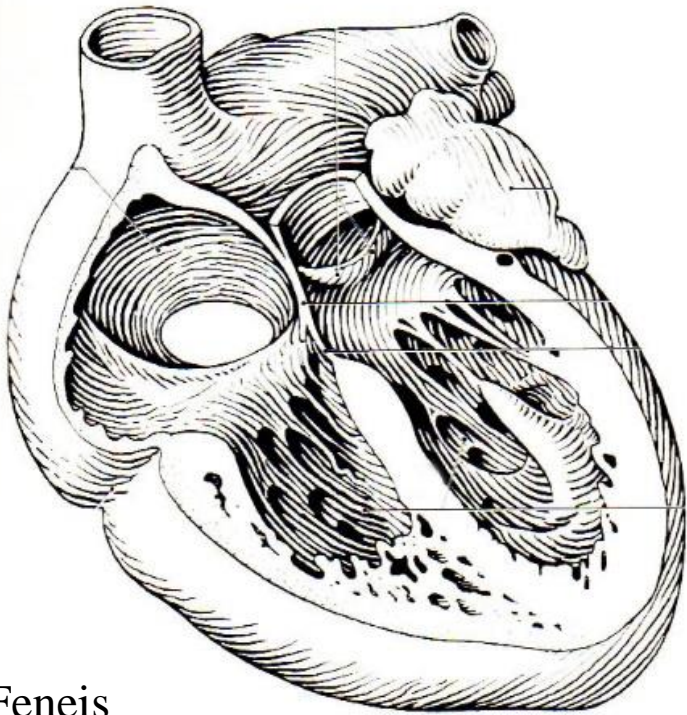

Feneis

Septum interventriculare



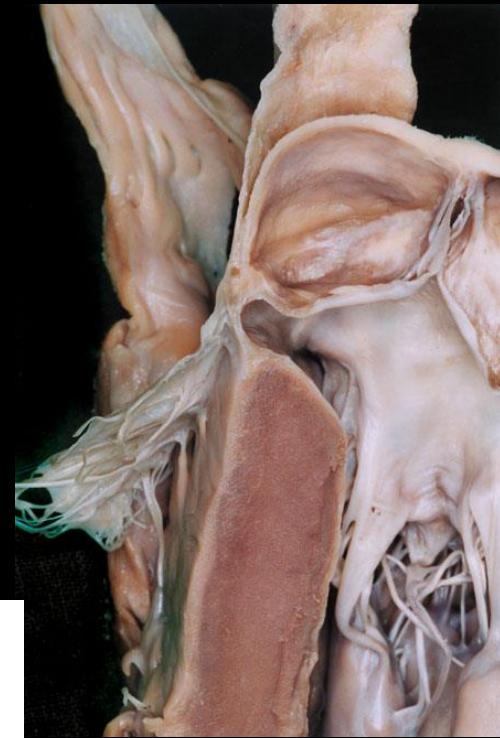

Berdajs

Septum atrioventriculare

Septum interventriculare:

Pars membranacea

Pars muscularis

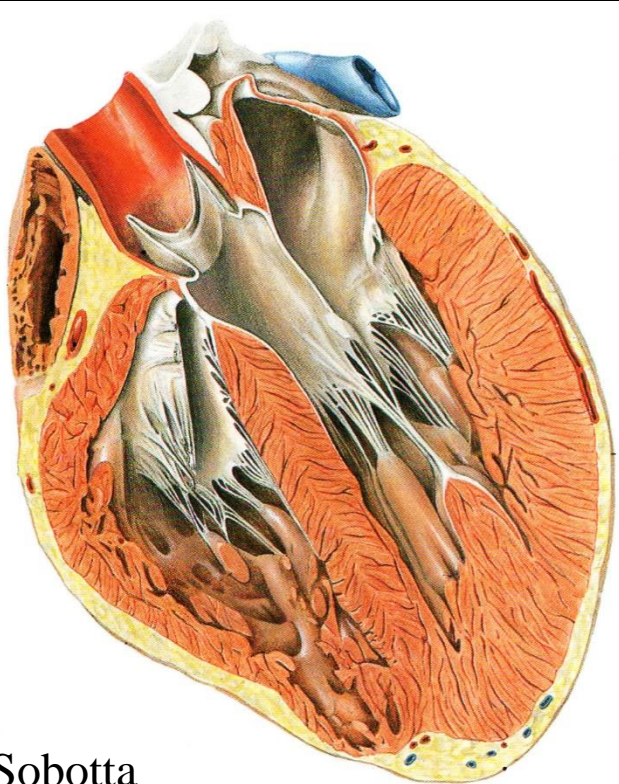

Sobotta

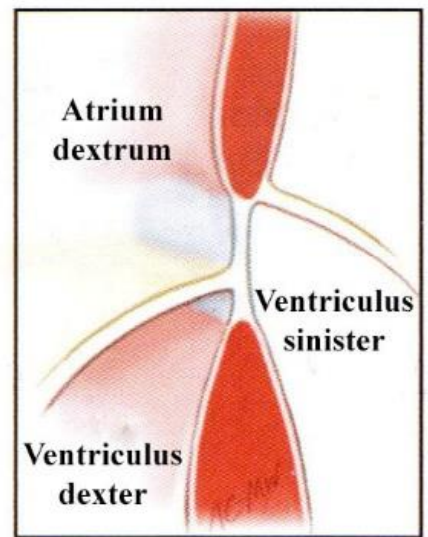

Carpentier

A szív rostos váza (anuli fibrosi)



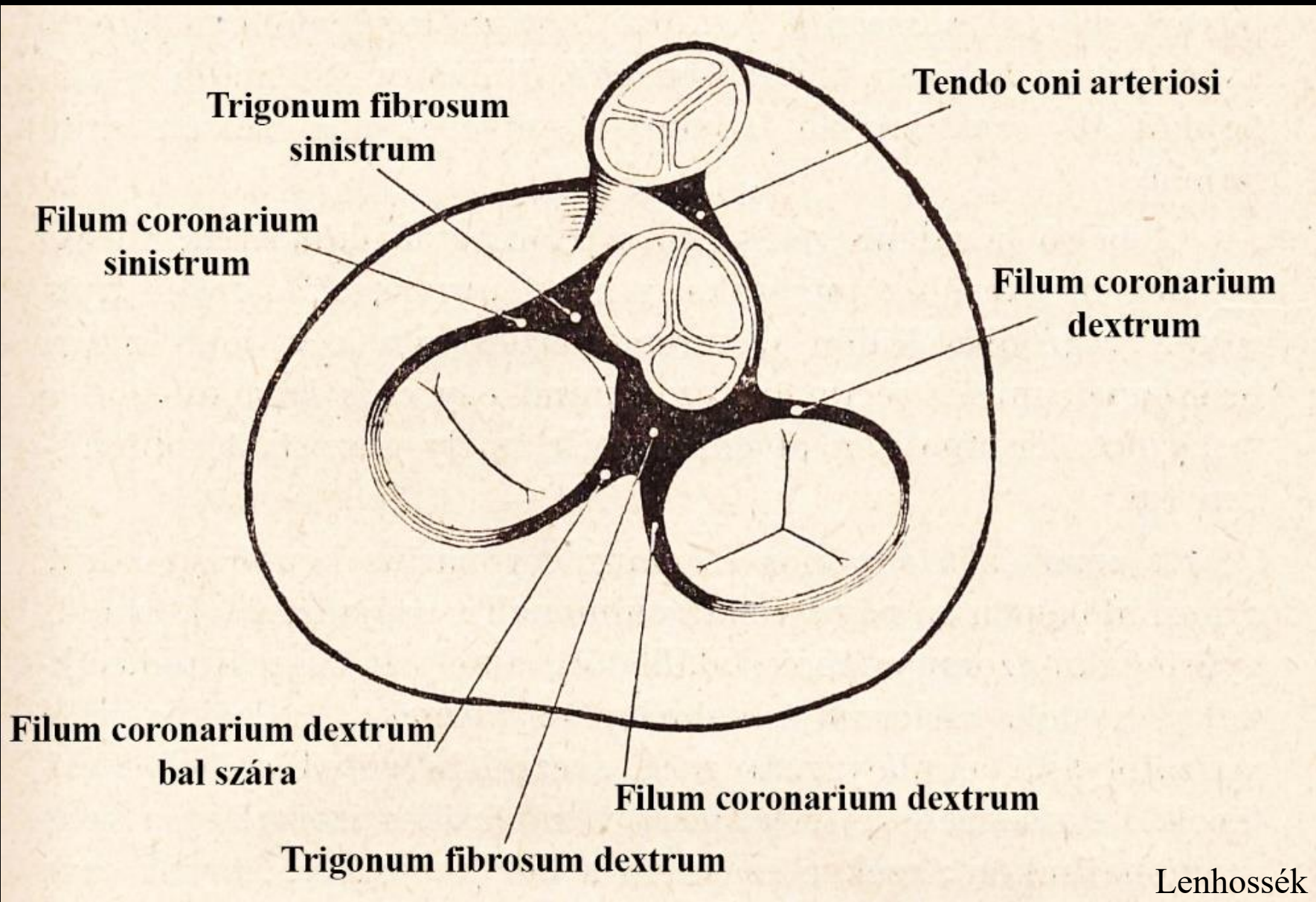

A szív rostos váza (anuli fibrosi)



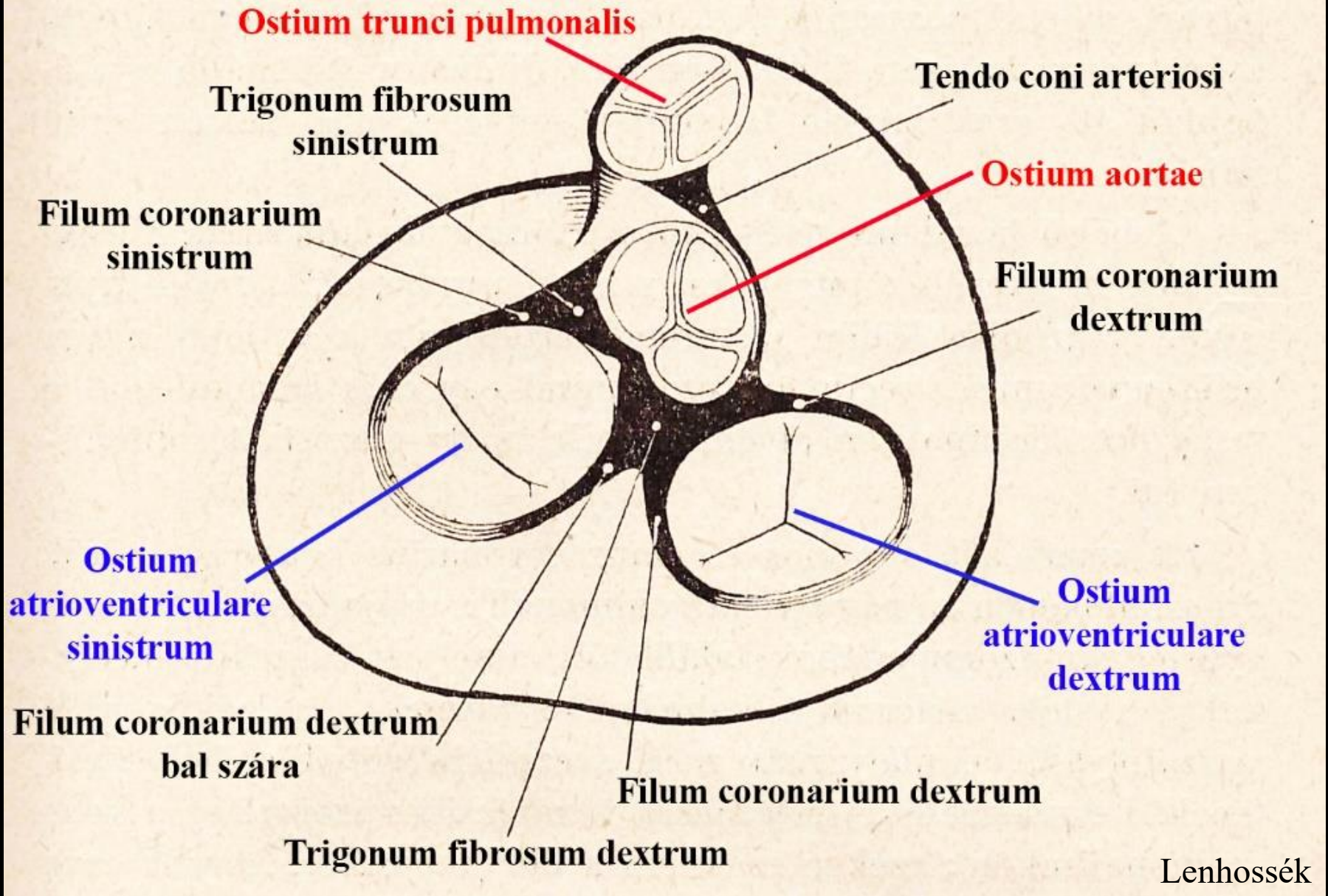

Szívbillentyűk

Vitorlás (cuspidalis) billentyűk:

→vénás szájadékokban

- valva atrioventricularis dextra, valva tricuspidalis
- valva atrioventricularis sinistra, valva bicuspidalis, valva mitralis

Tasakos (semilunaris) billentyűk:

→artériás szájadékokban

- valva trunci pulmonalis
- valva aortae

A vitorlás billentyűk általános felépítése

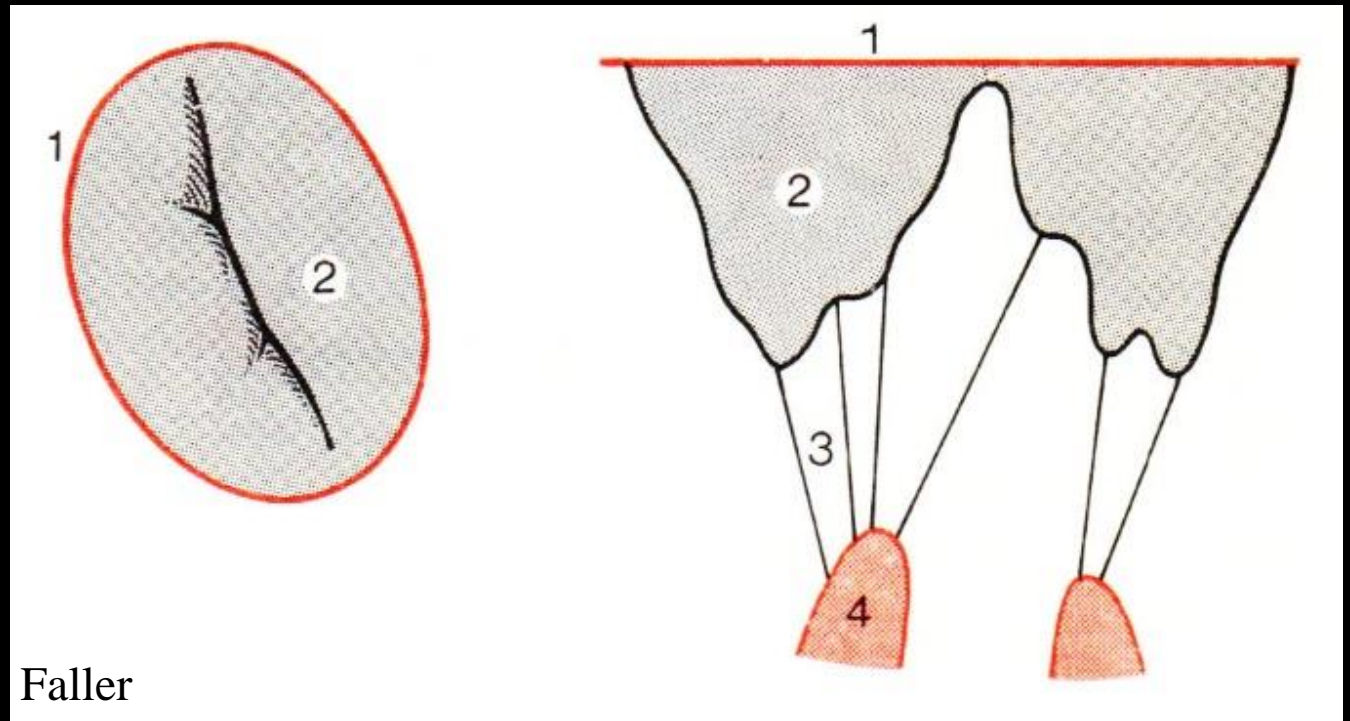

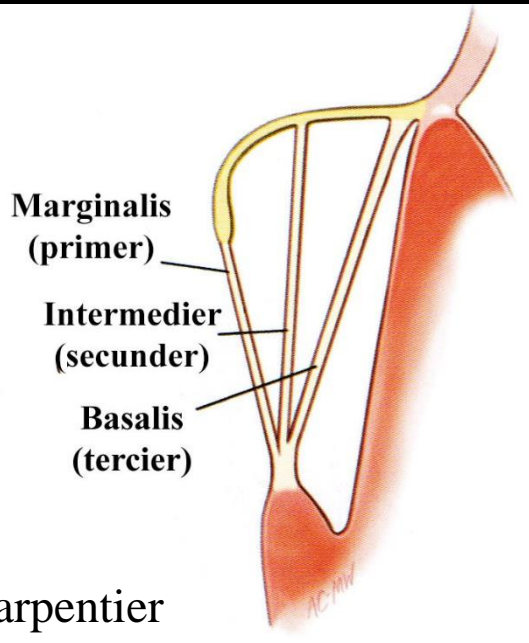

1. Anulus fibrosus (rostos váz/gyűrű)
2. Cuspis (vitorla)
3. Chordae tendineae (ínhúrok)
4. Musculus papillaris (szemölcsizom)

A tasakos billentyűk általános felépítése



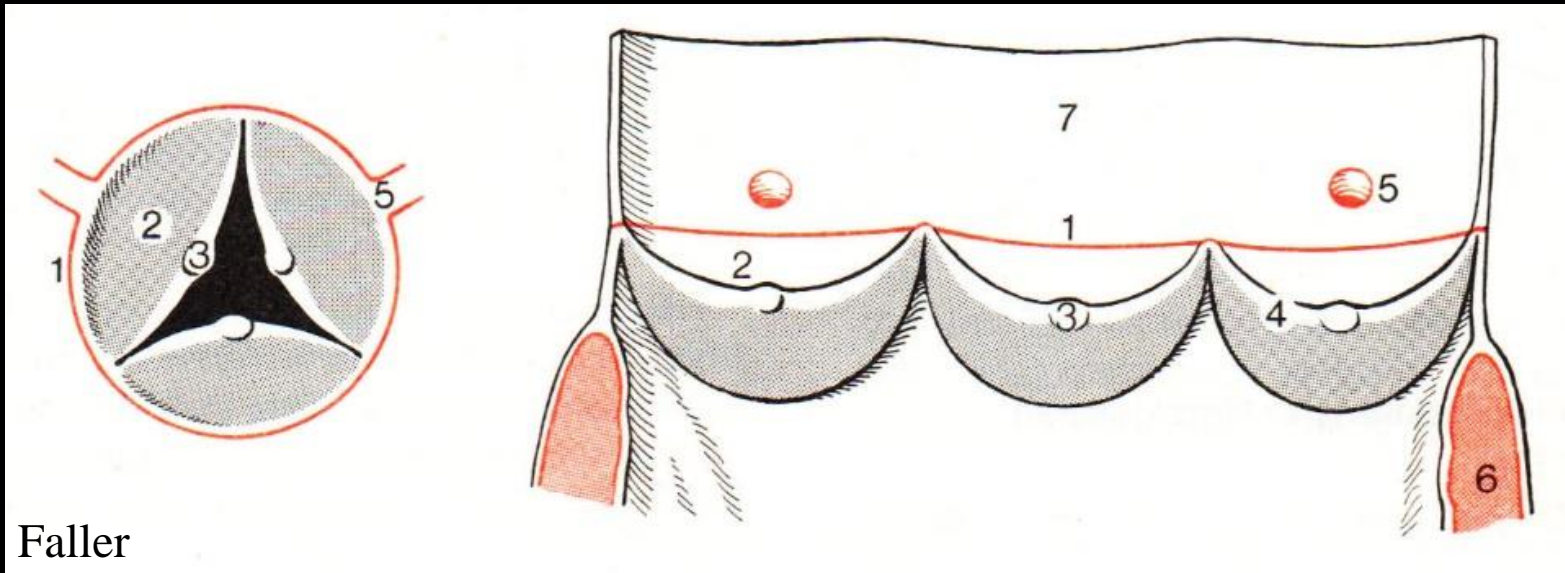

Faller

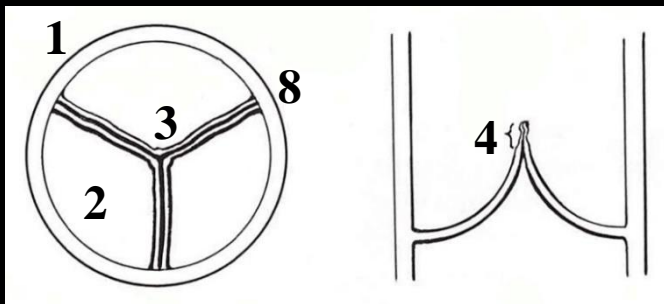

Szentágothai

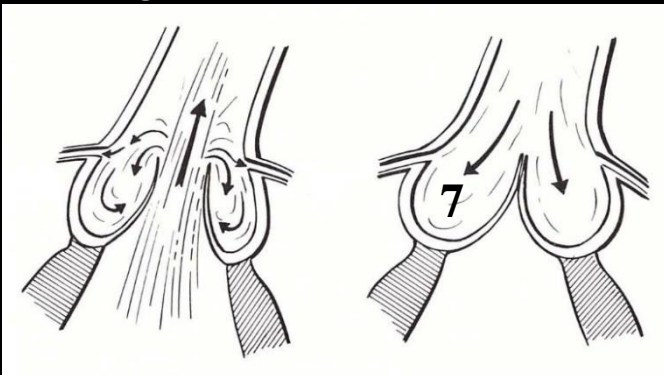

1. Anulus fibrosus
2. Valvula semilunaris: *pars flaccida*
pars tensa
3. Nodulus valvulae semilunaris
4. Lunula valvulae semilunaris
5. Arteria coronaria
6. Kamrafal
7. Sinus aortae
8. Commissura valvulae semilunaris

Szívbillentyűk



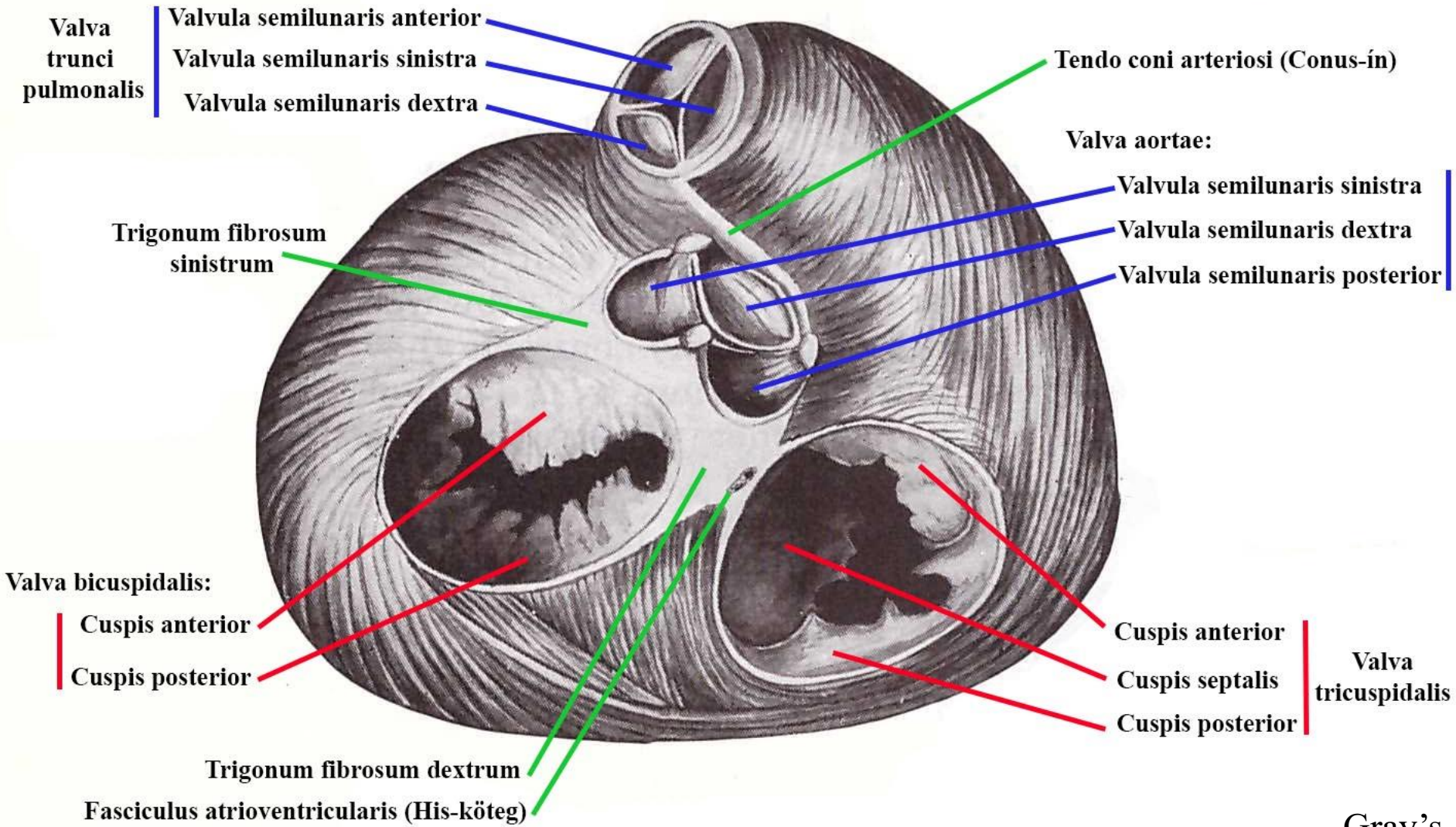

Szívbillentyűk



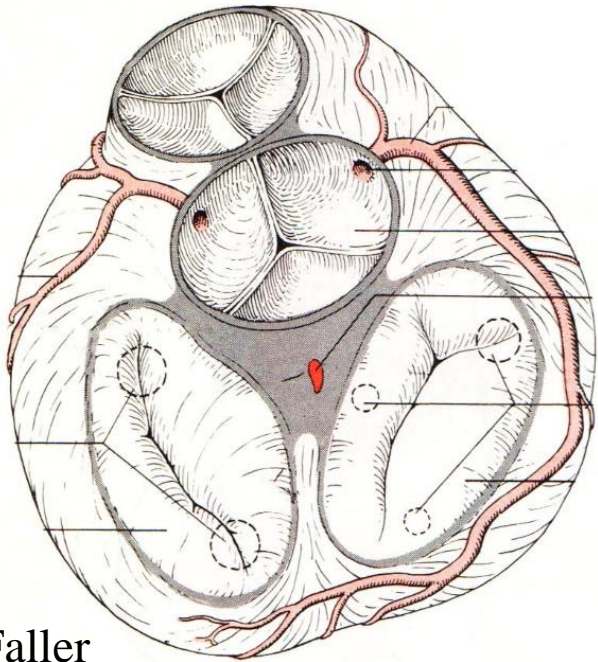

Faller



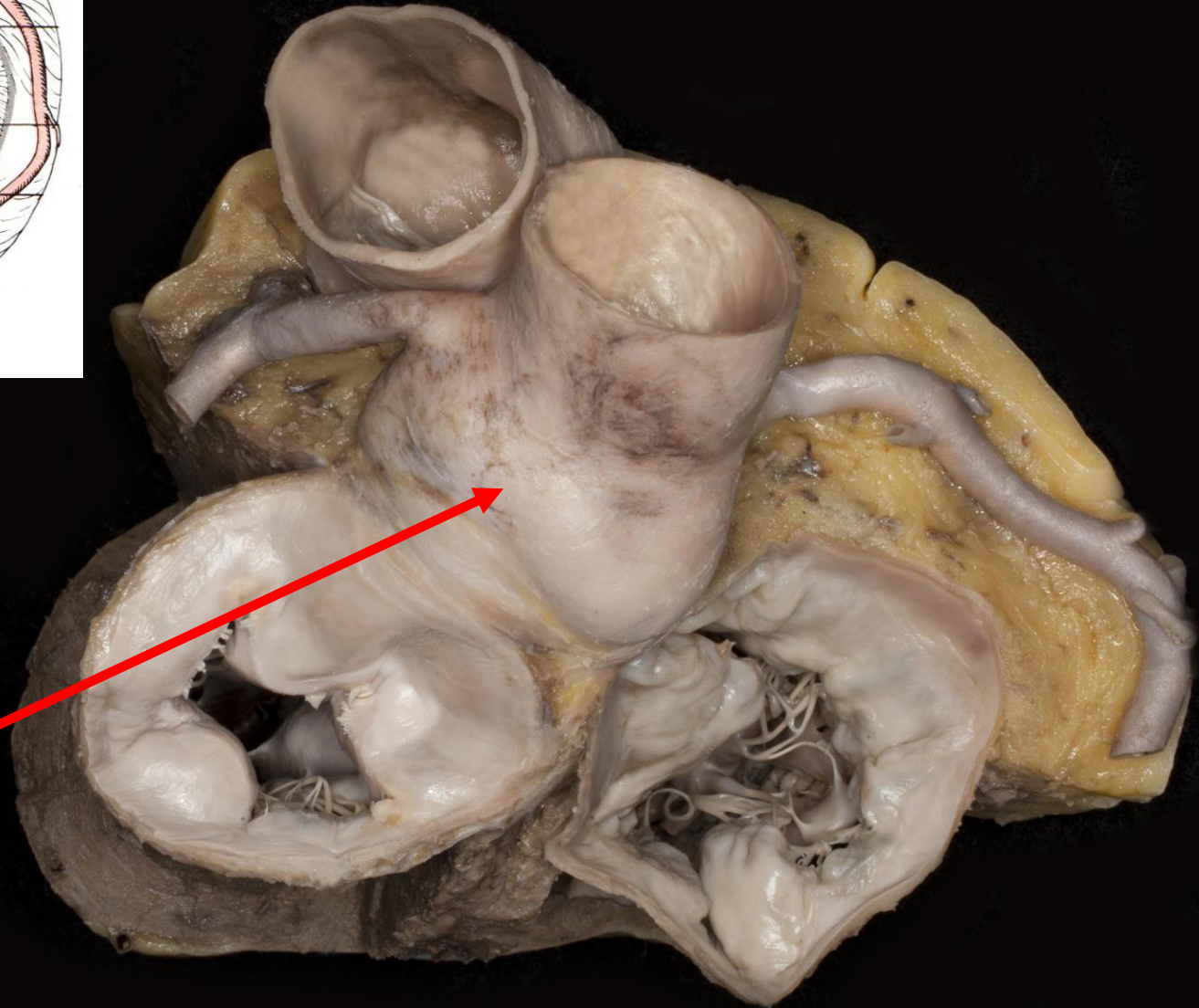

Bulbus aortae

Valva aortae

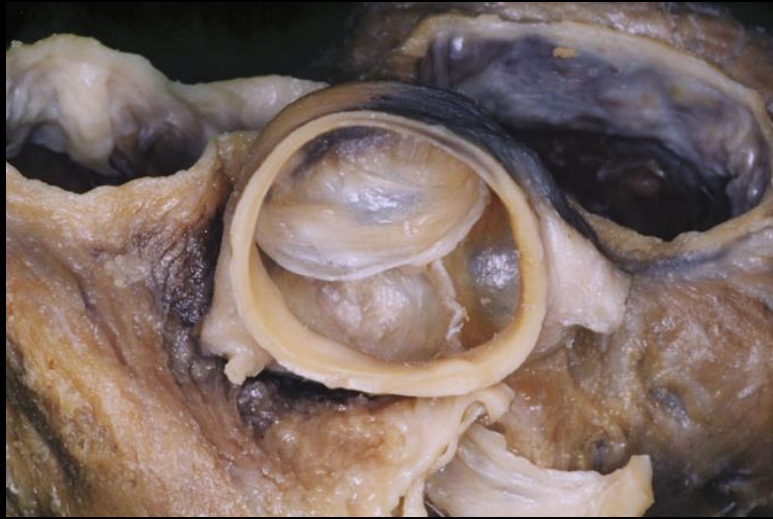

Valvula semilunaris dextra
(*Valvula coronaria dextra*)

Valvula semilunaris sinistra
(*Valvula coronaria sinistra*)

Valvula semilunaris posterior
(*Valvula non coronaria*)

Berdajs

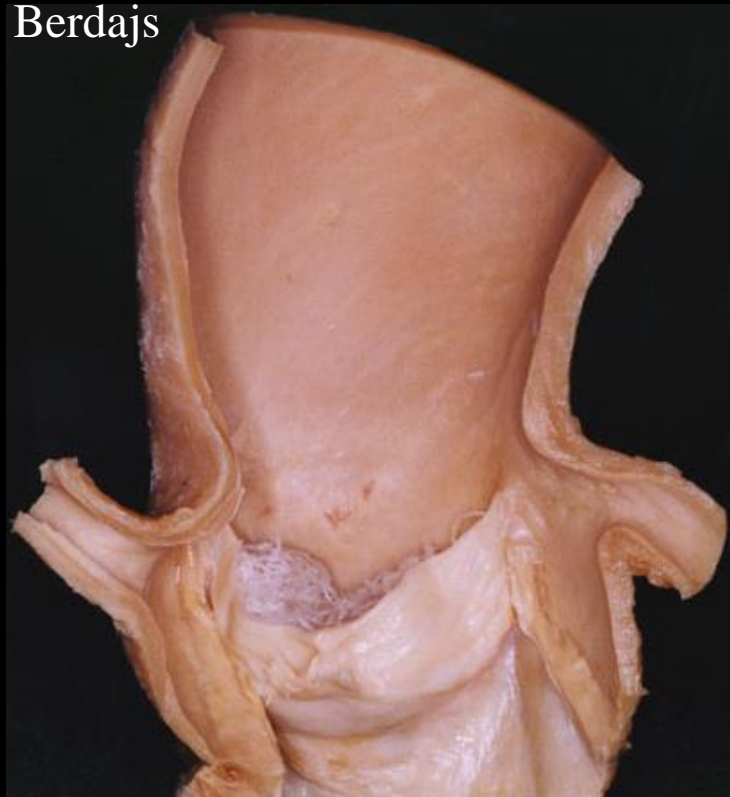

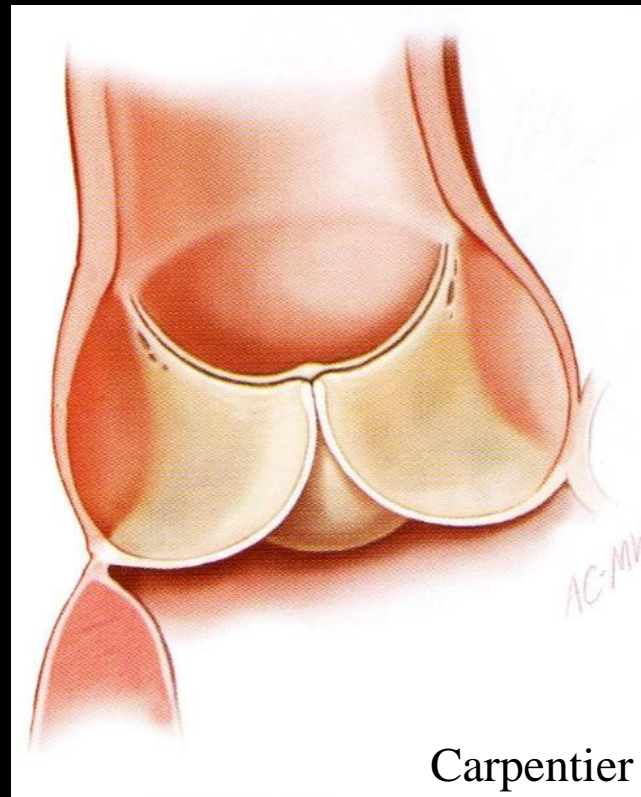

Sinus aortae
(**Valsalva**)

Bulbus
aortae

Carpentier

Valva trunci pulmonalis



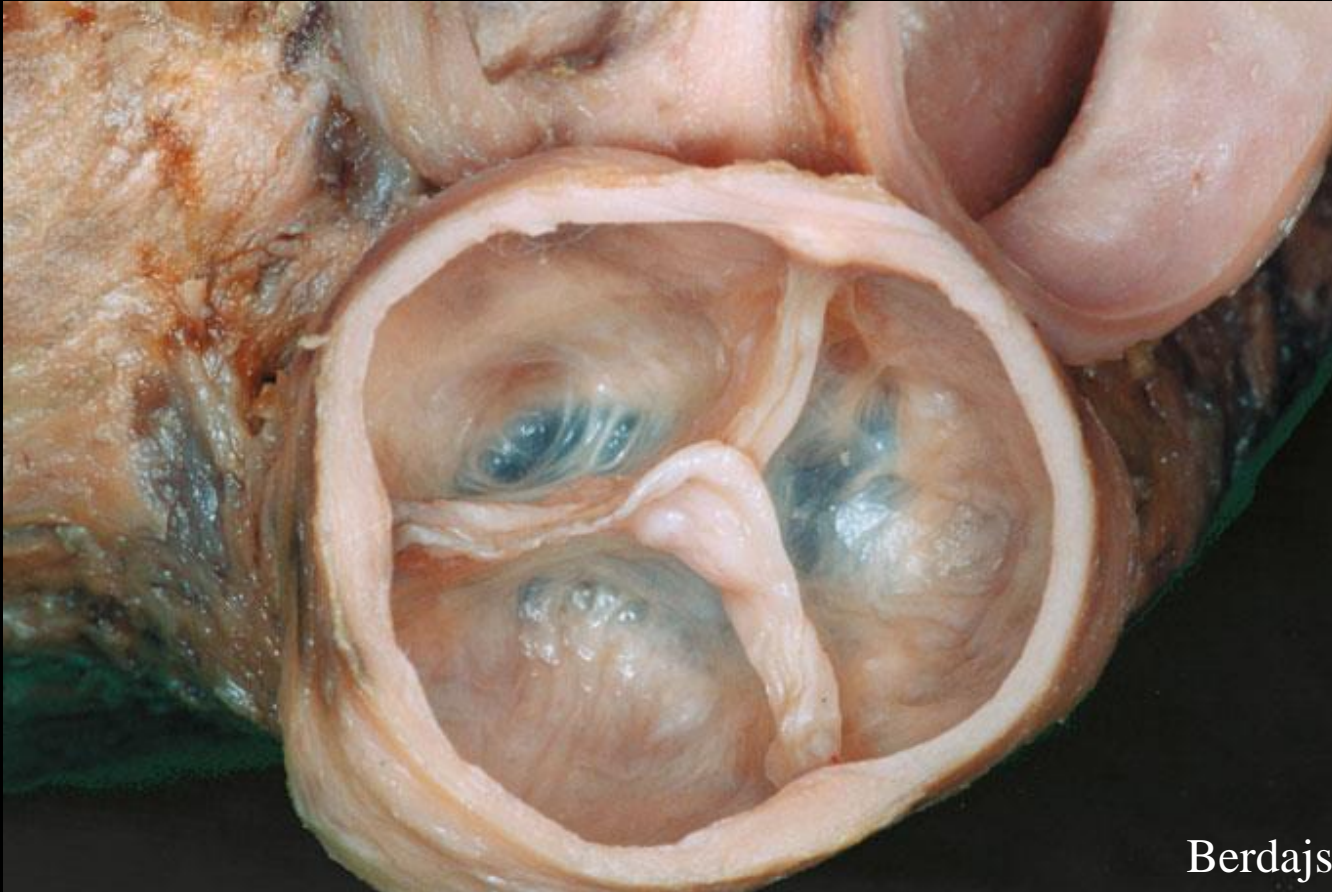

Berdajs

Valvula semilunaris dextra

Valvula semilunaris sinistra

Valvula semilunaris anterior

Valva mitralis

3. Cuspis anterior

4. Cuspis posterior

Chordae tendineae

5. M. papillaris anterior

6. M. papillaris posterior



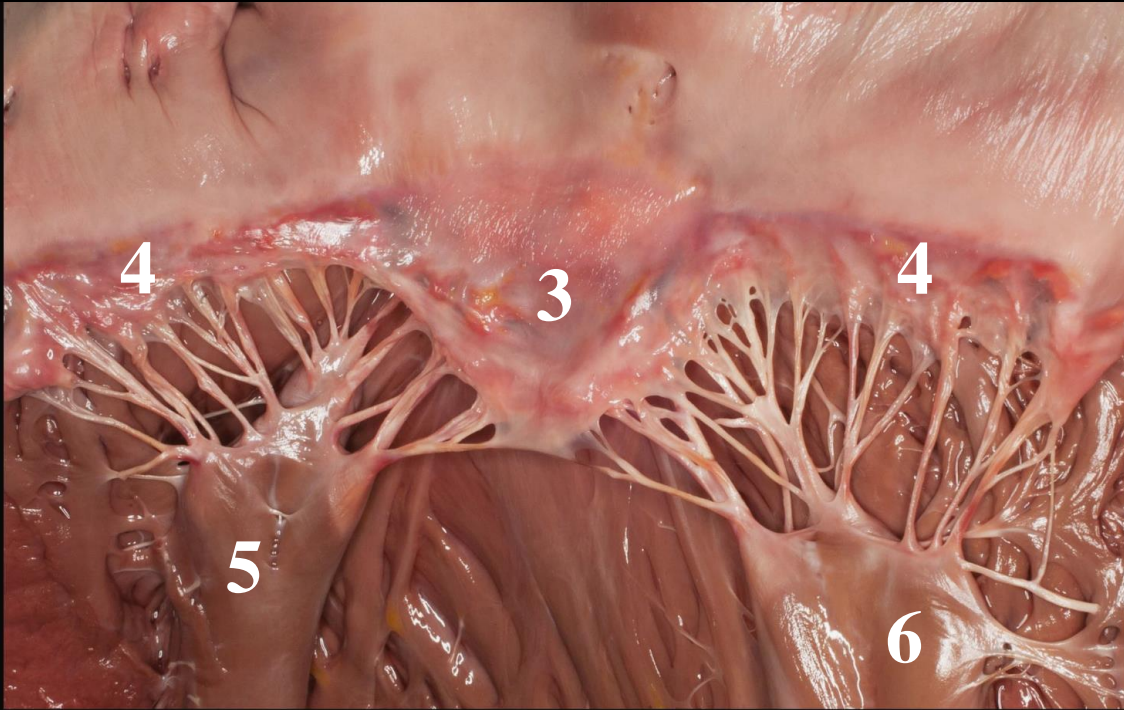

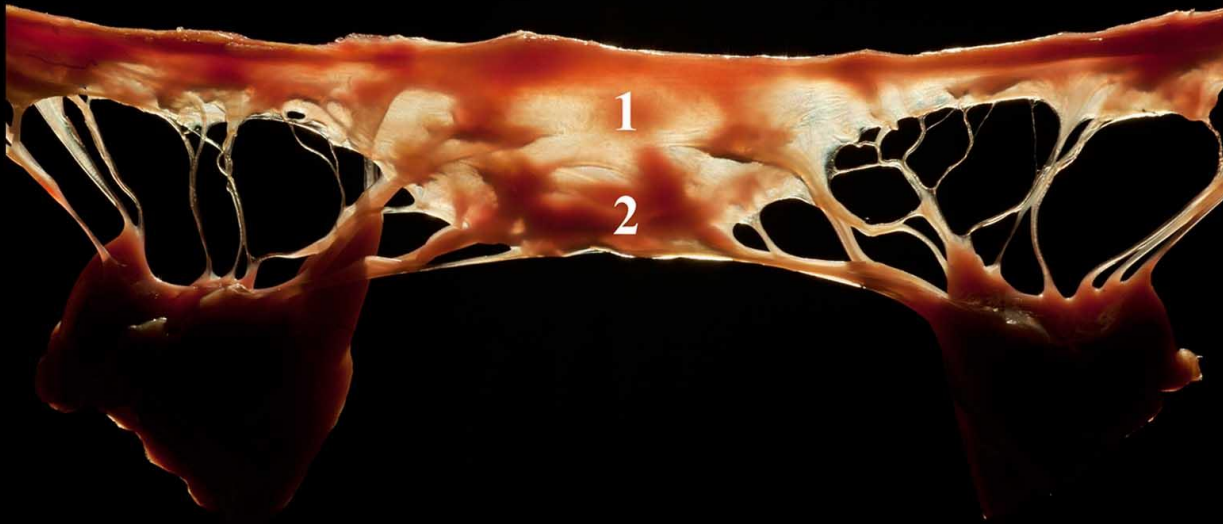

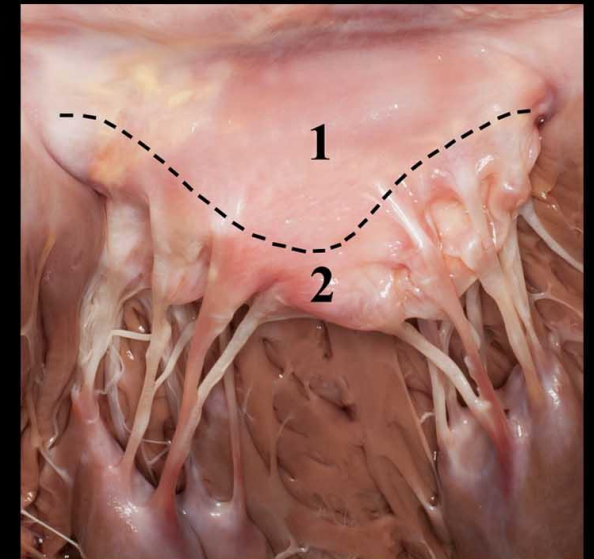

A szemölcssizmok variabilitása



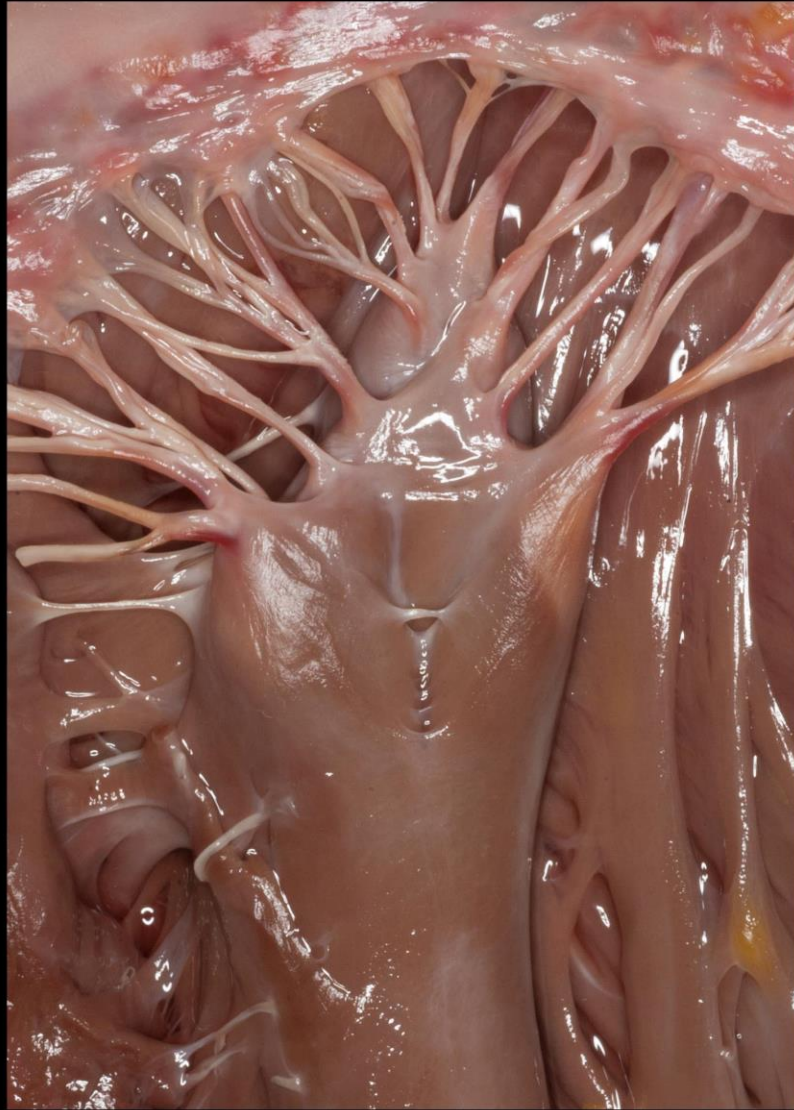

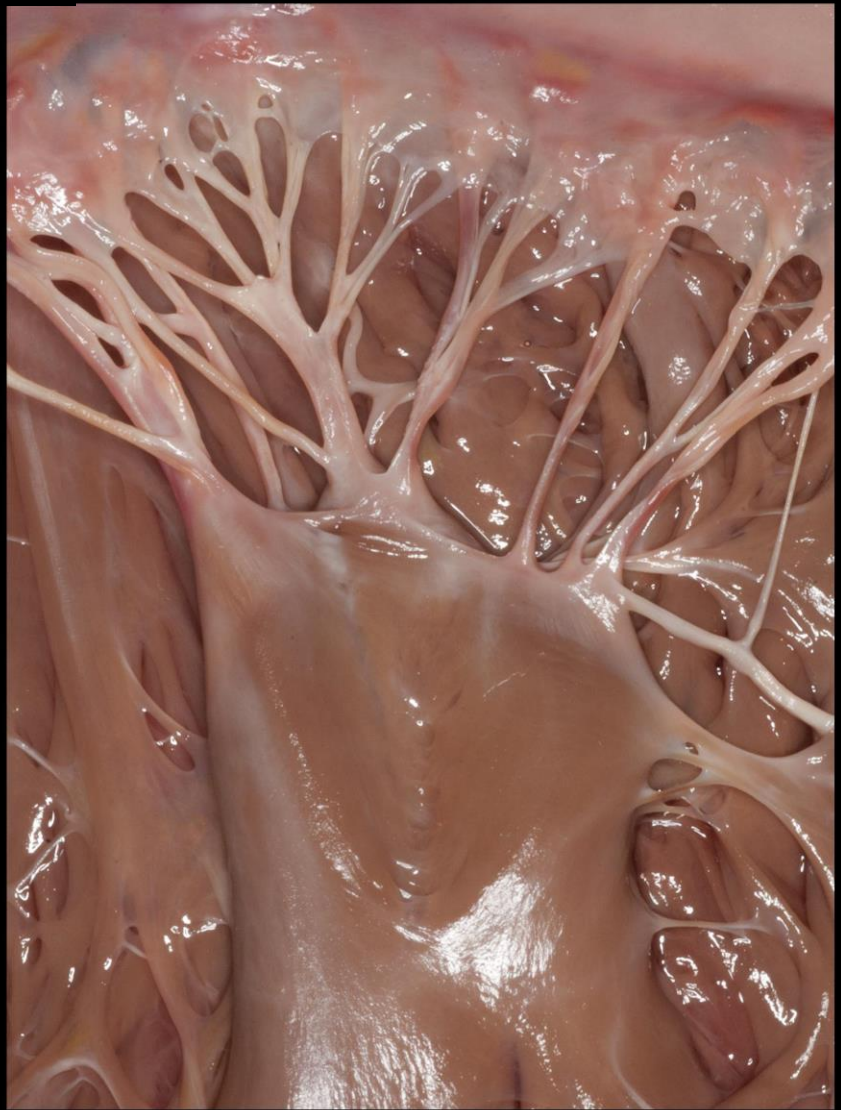

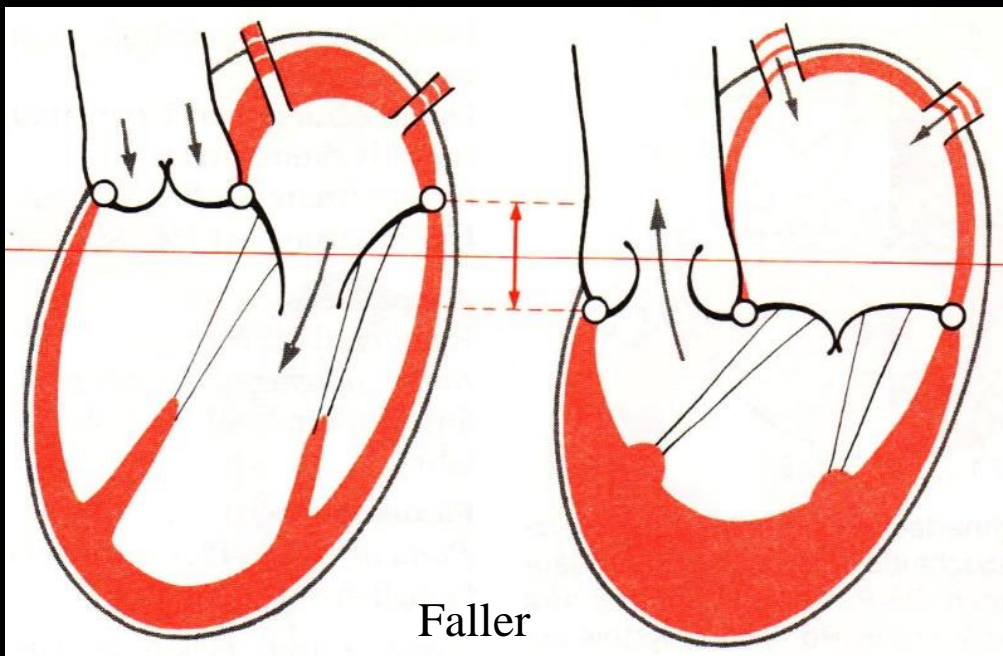

A szemölcsizmok kontrakciója

A szemölcsizmok vérellátása



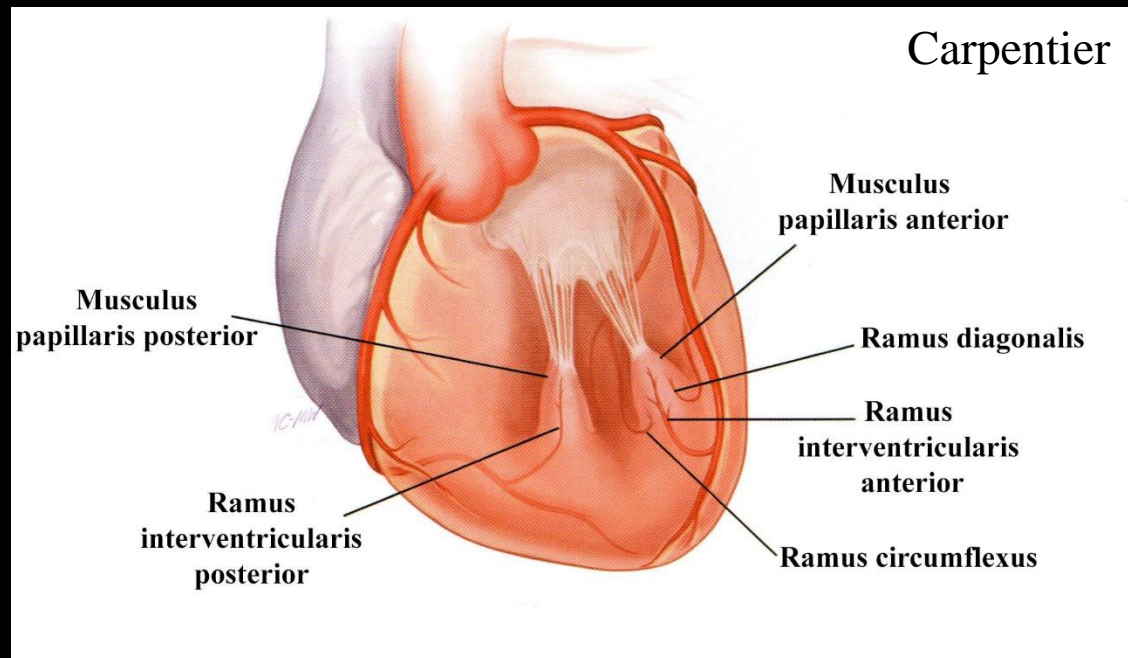

A mitralis billentyű commissuralis régiója



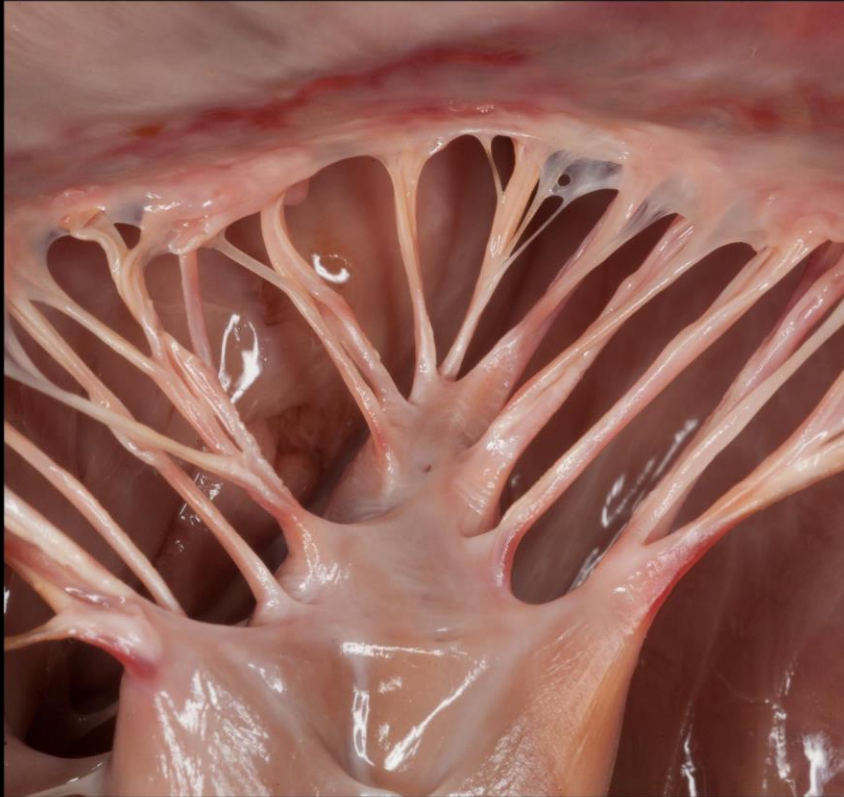

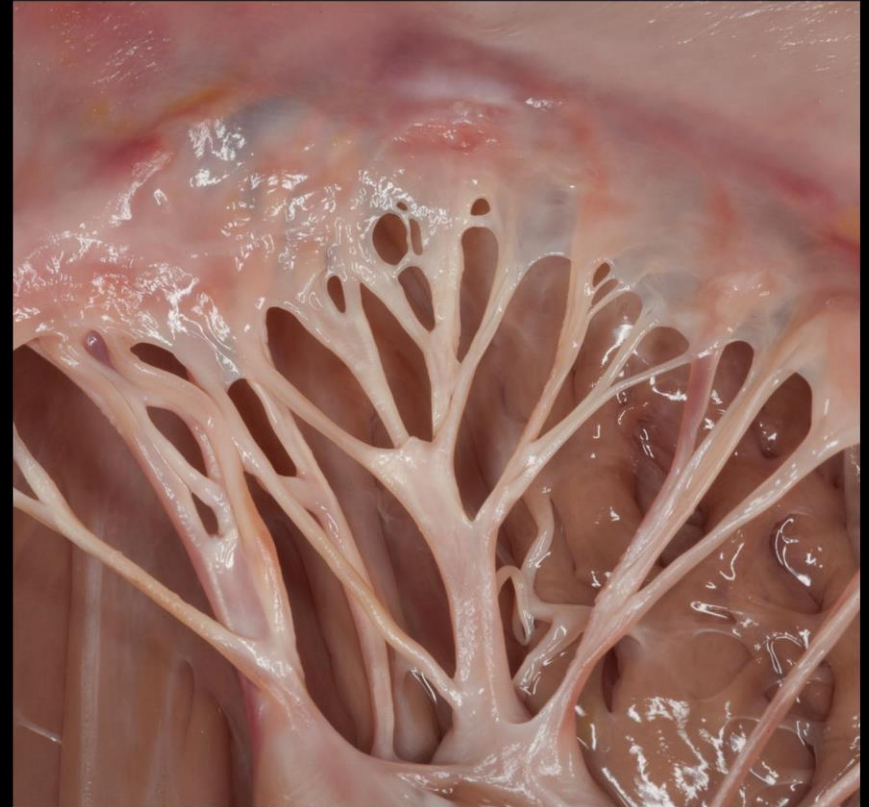

Cuspid commissuralis

- anterolateralis
- posteromedialis

Az aortabillentyű és a mitralis billentyű térbeli viszonya



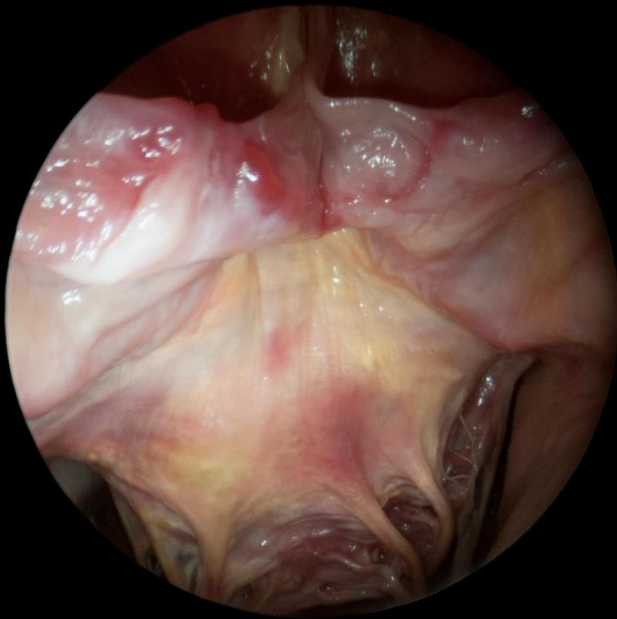

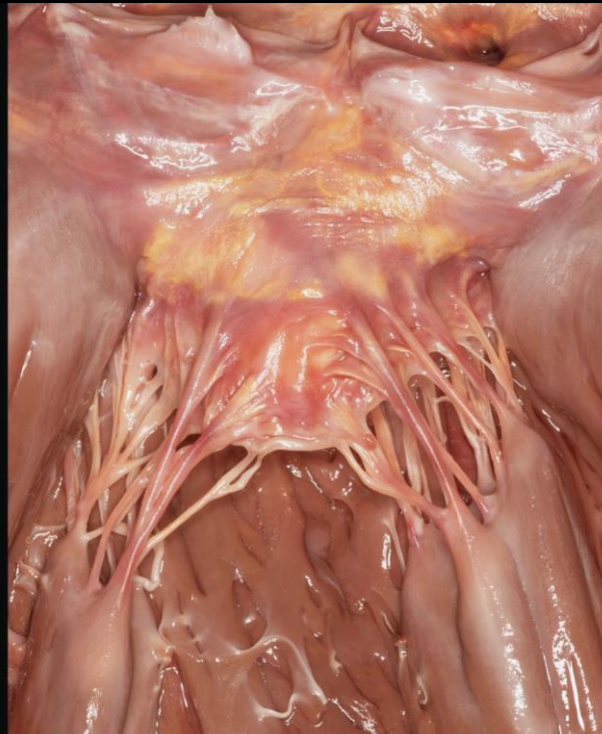

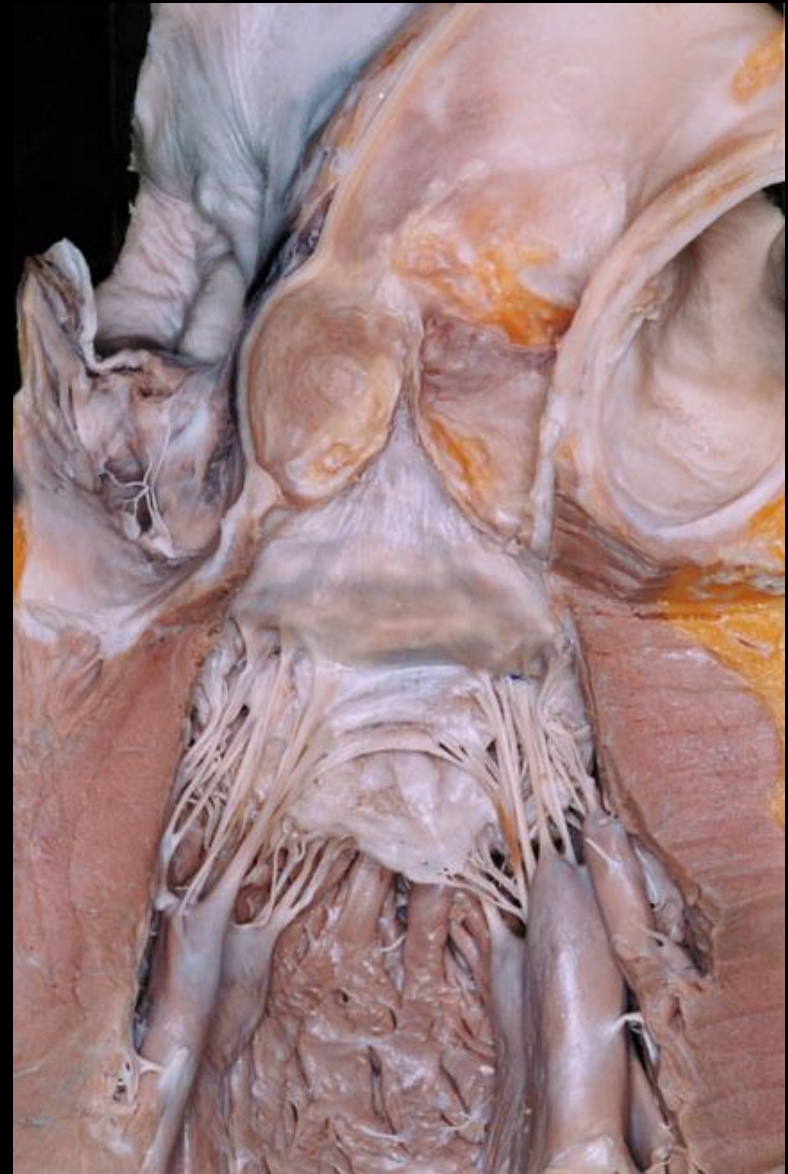

A mitralis billentyű és koszorúerek térbeli viszonya



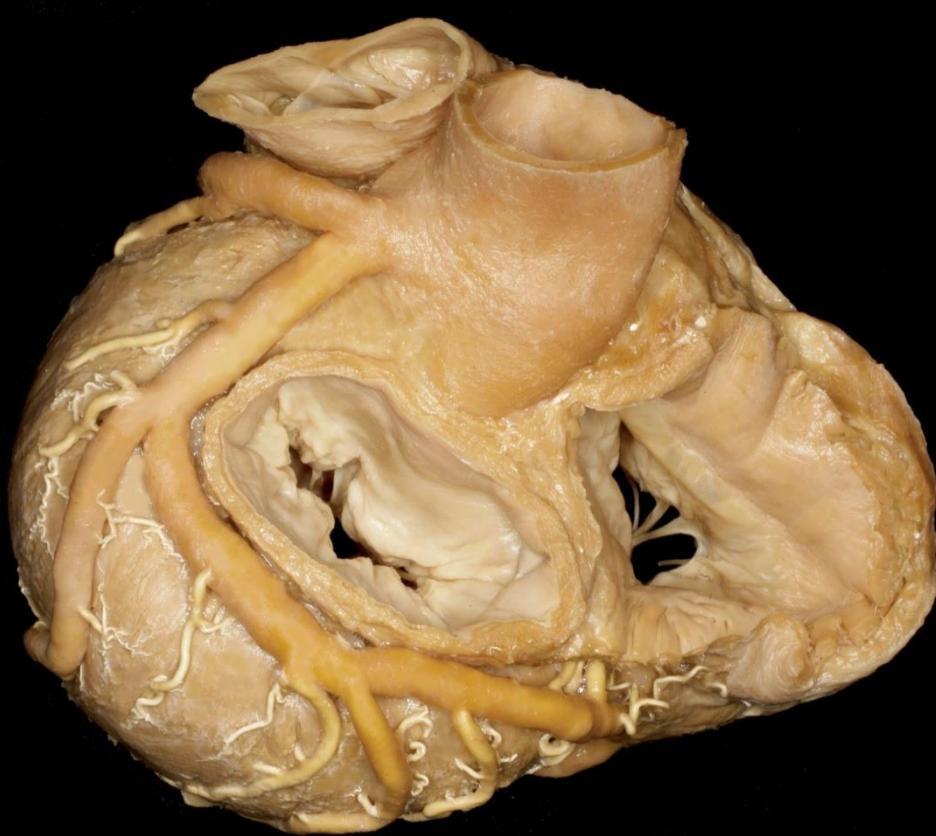

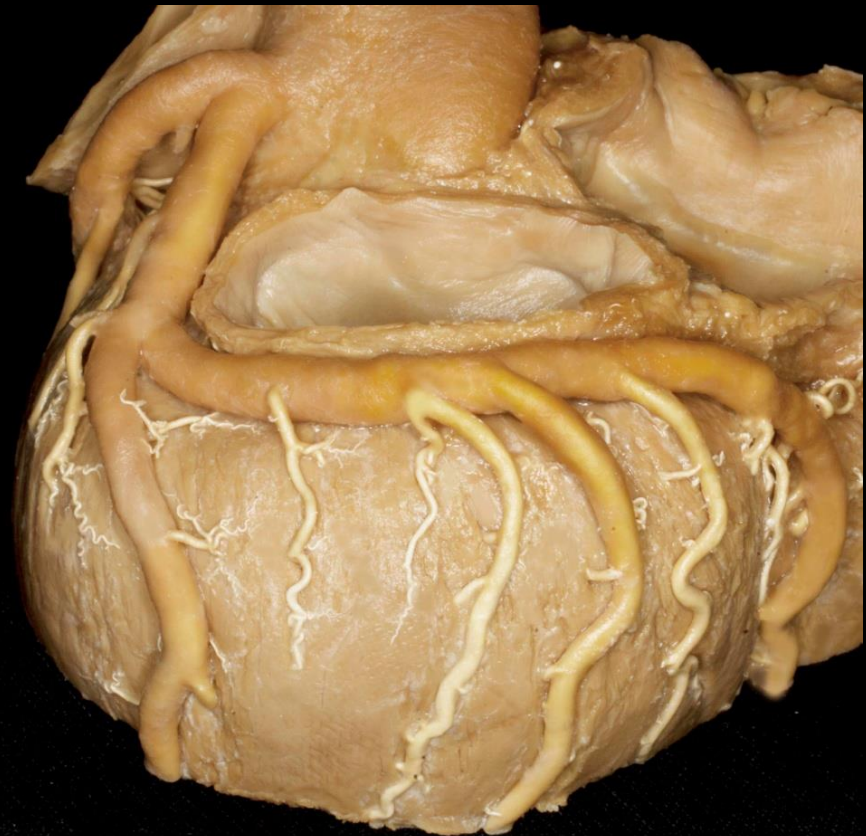

A mitralis billentyű anulus fibrosusának környezete



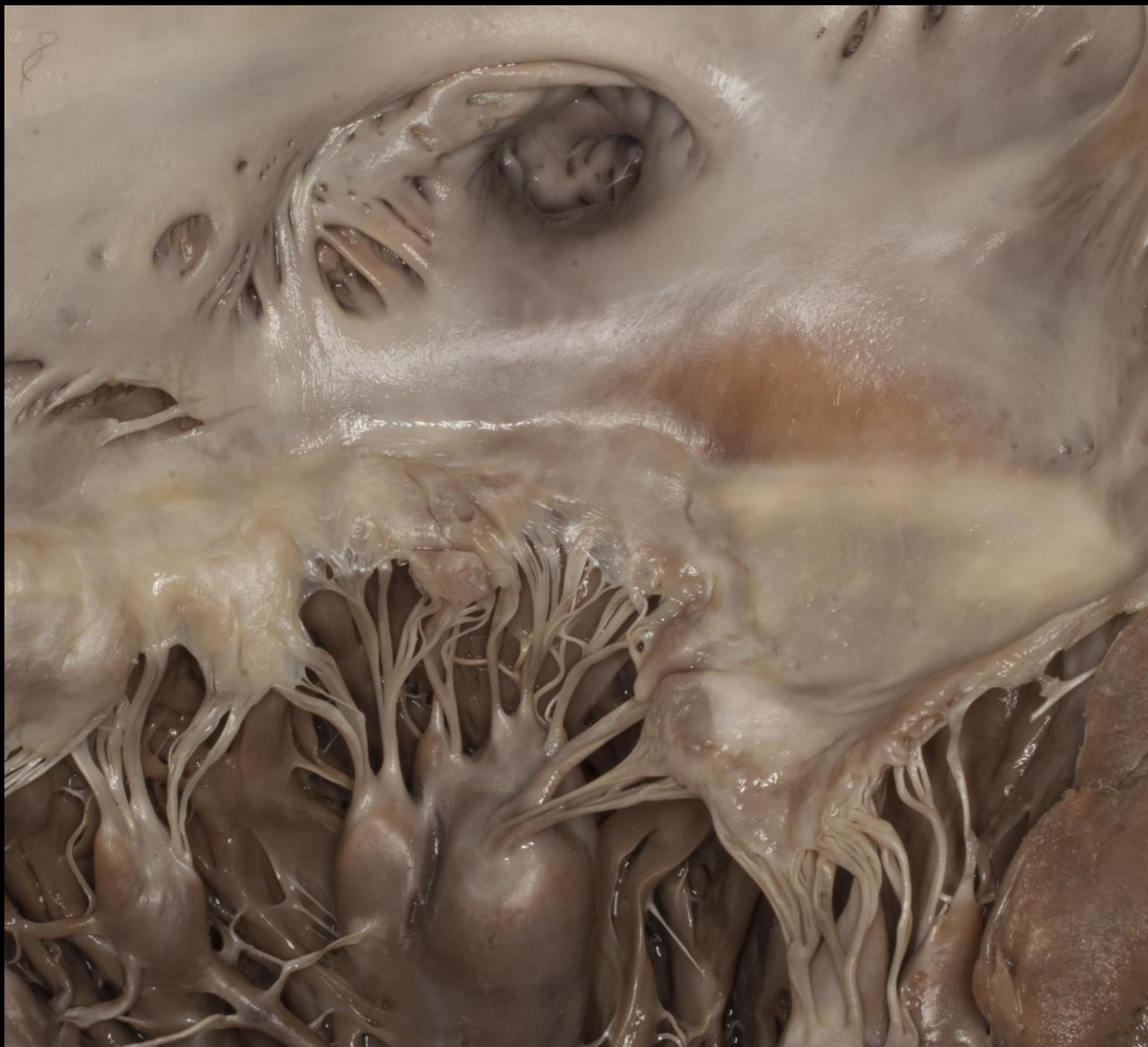

A mitralis billentyű és a ramus circumflexus térbeli viszonya



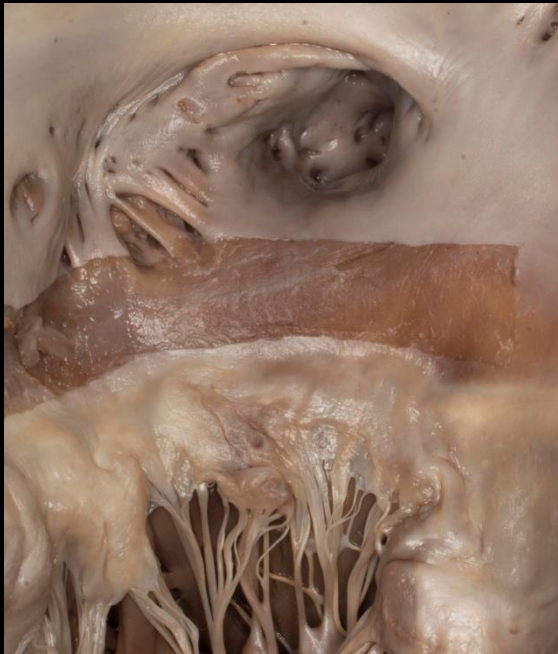

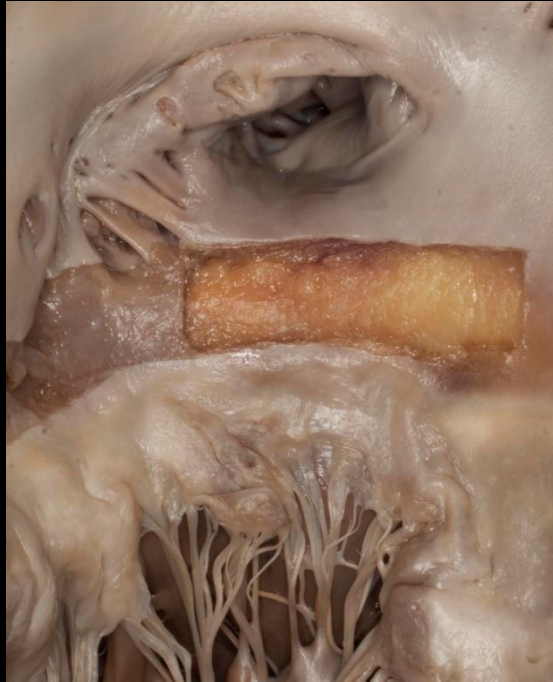

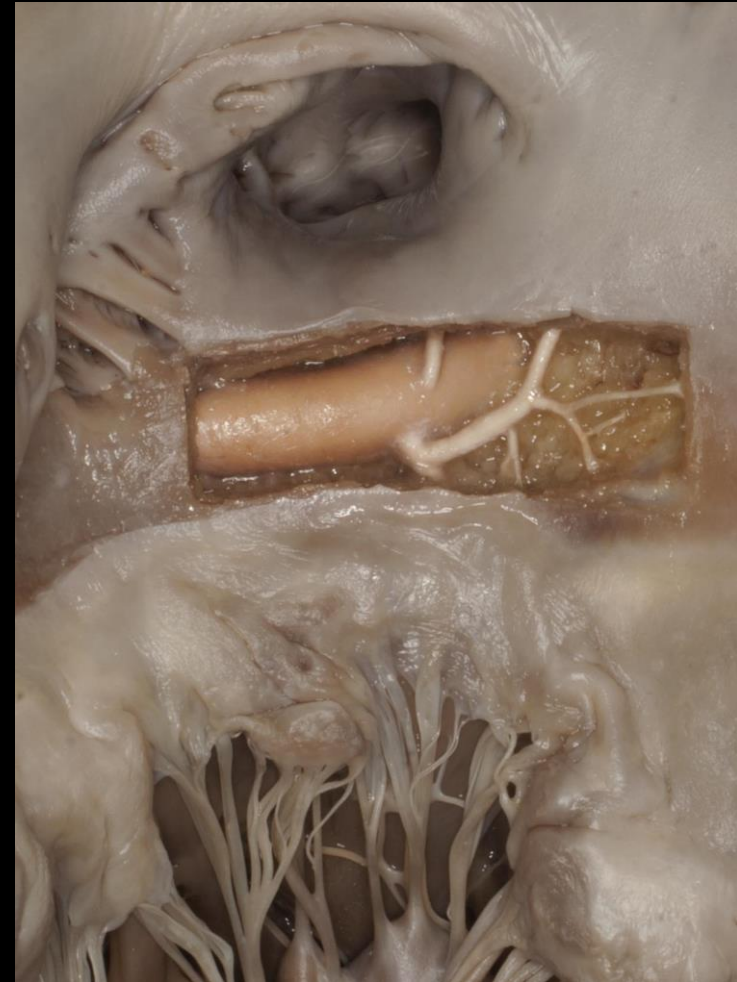

Valva tricuspidalis

1. Cuspis anterior
2. Cuspis posterior
3. Cuspis septalis

Chordae tendineae

4. M. papillaris anterior
5. M. papillaris posterior
6. M. Papillaris septalis



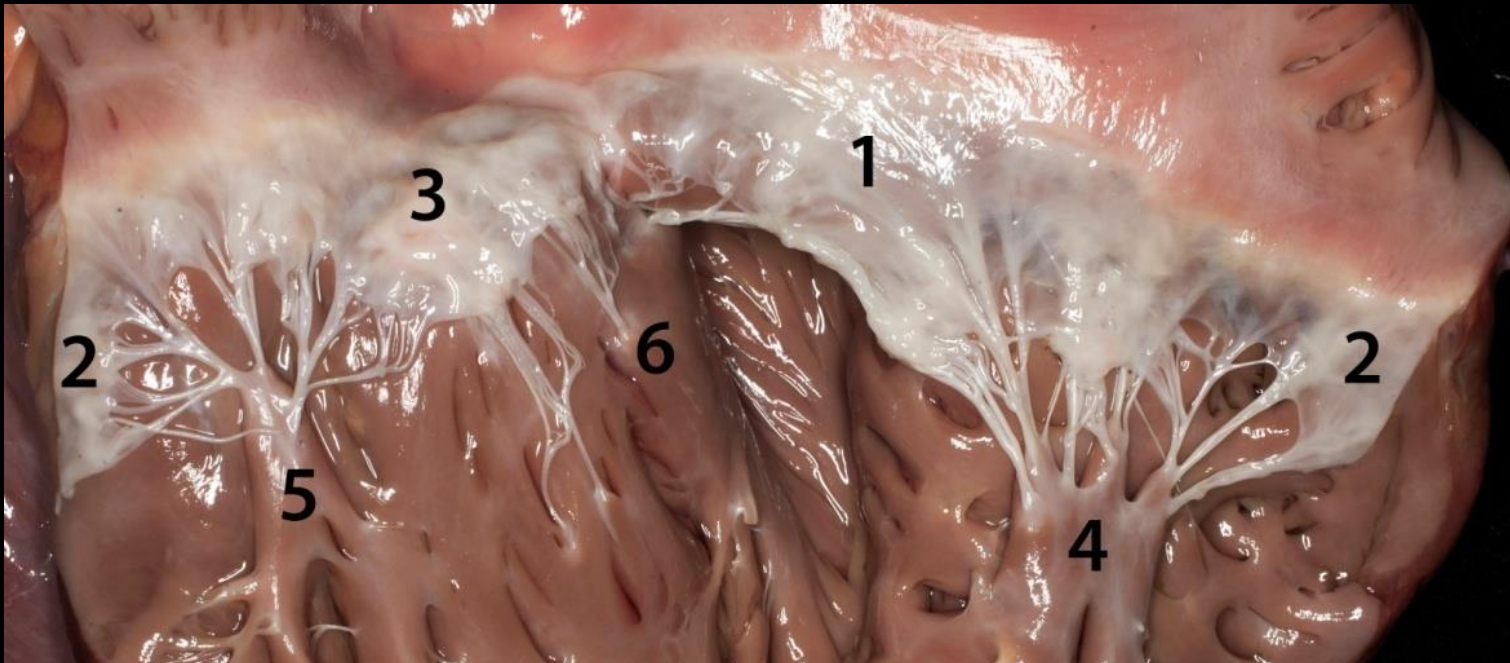

Valva tricuspidalis



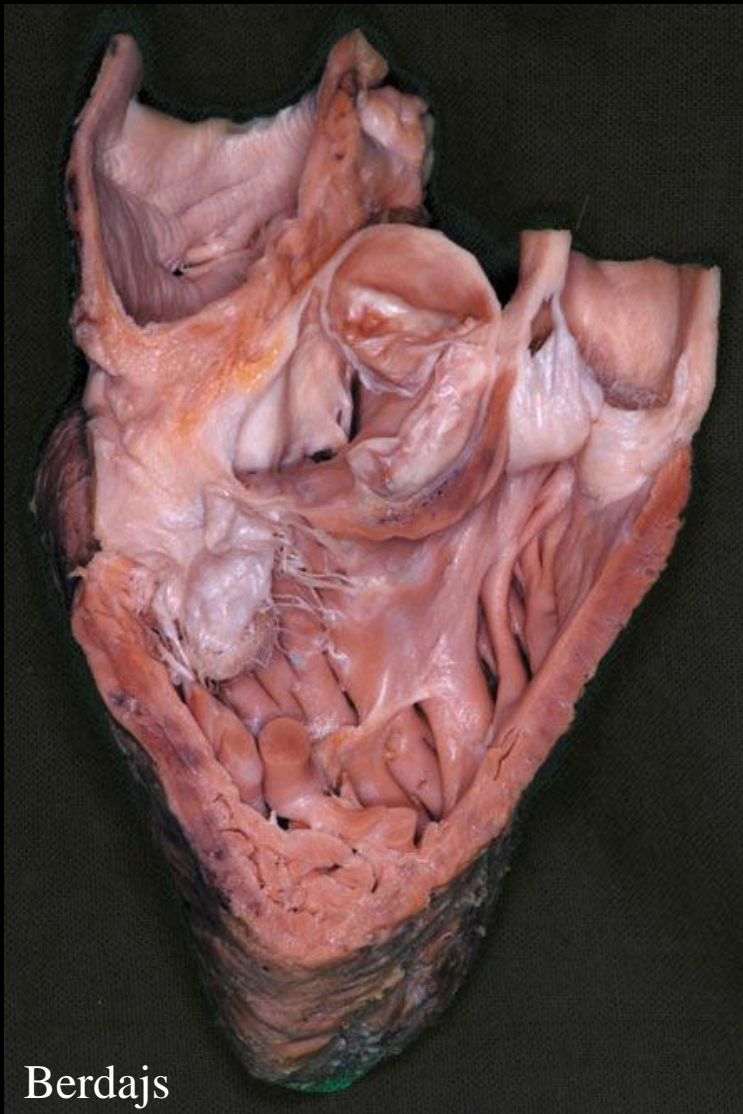

Berdajs



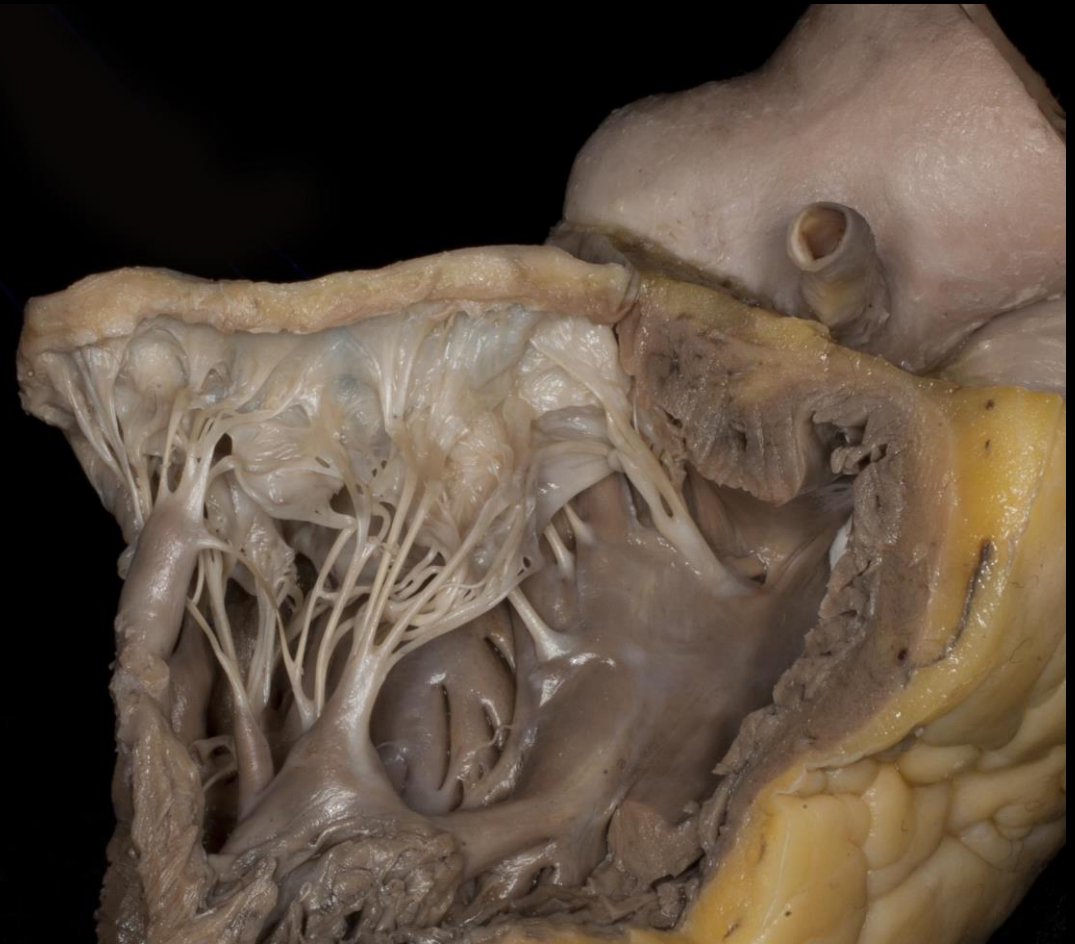

Trabecula septomarginalis

A Koch-háromszög és a nodus atrioventricularis

Todaro-féle ín



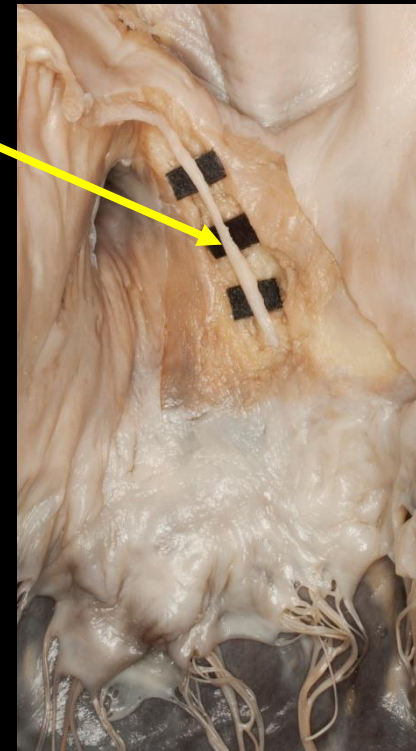

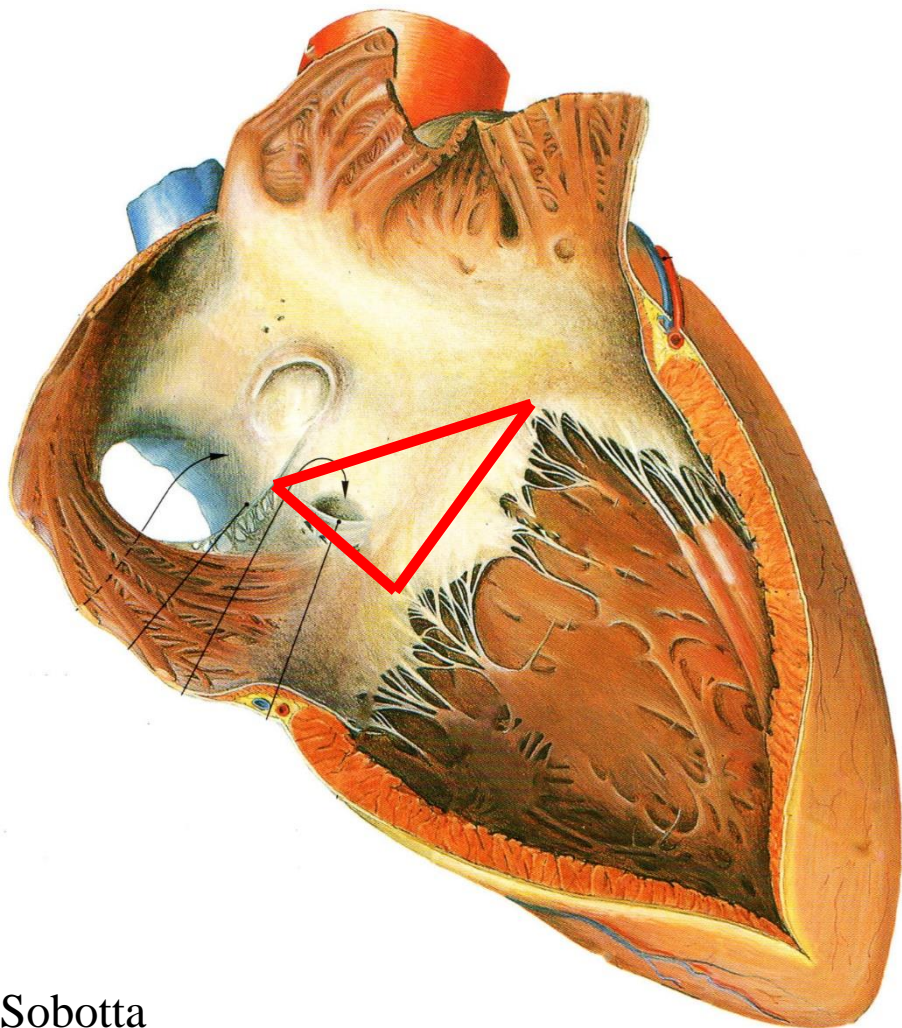

Sobotta

Carpentier



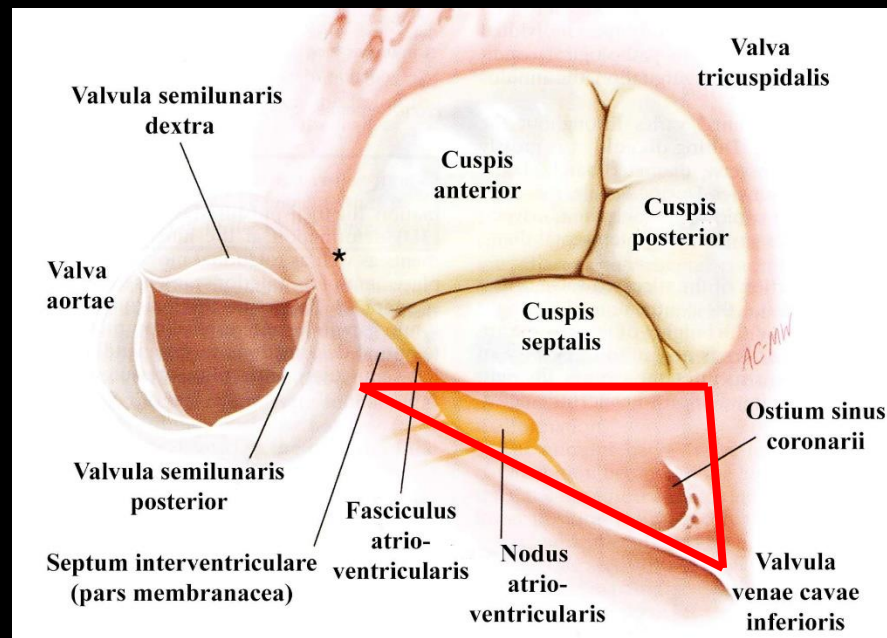

**A mitralis billentyű
klinikai anatómiája,
patológiája
és sebészete**

Mitralis billentyűbetegségek

Endocarditis

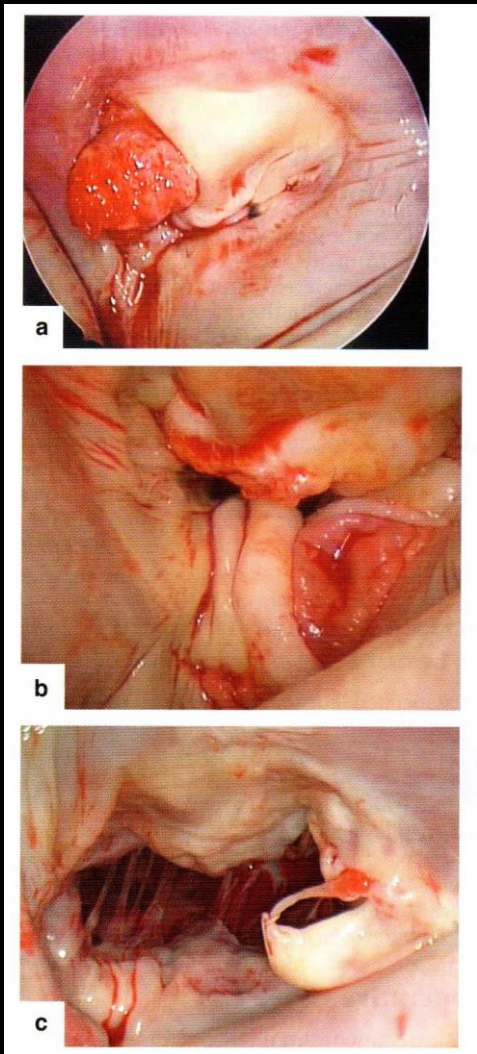

Barlow-billentyű



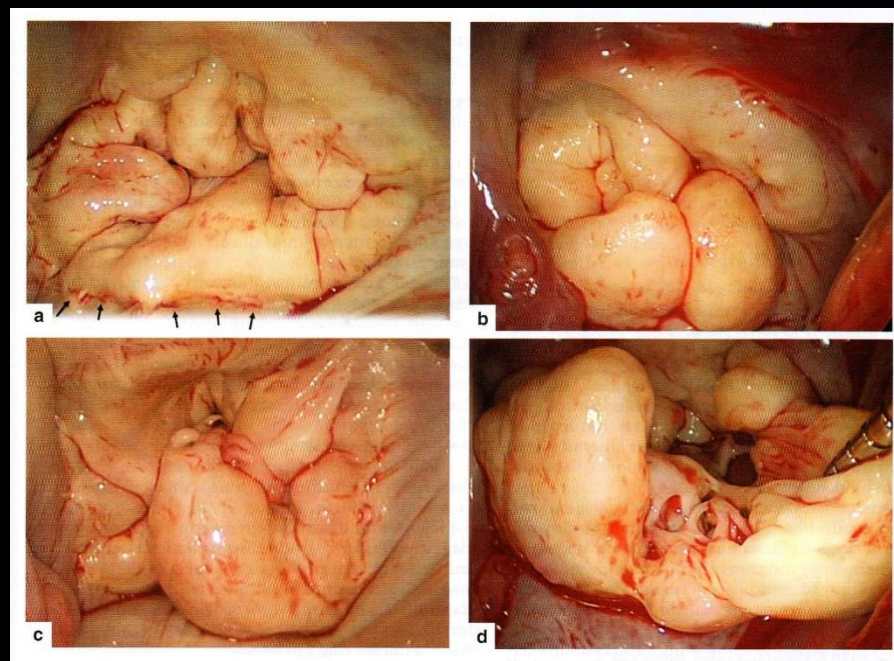

Carpentier

Ischaemiás cardiomyopathia





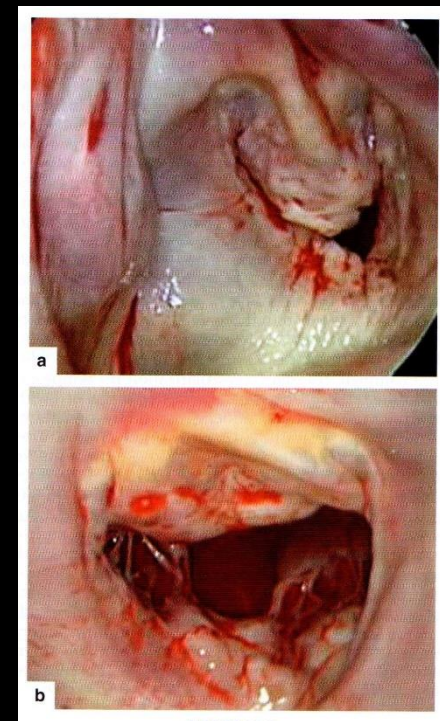

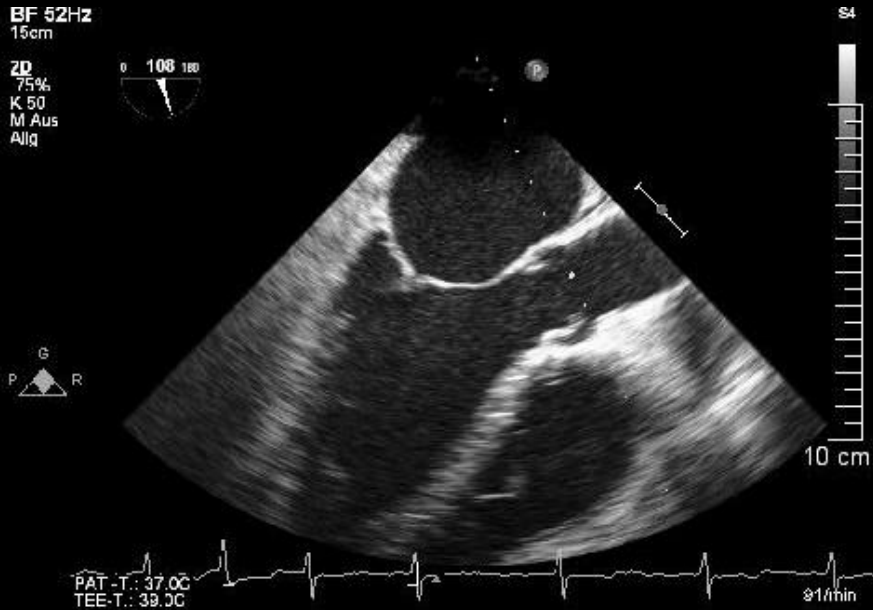

A mitralis elégtelenség echocardiographiás képe

